

CLASSIFICATION OF THE CUTANEOUS MANIFESTATIONS OF COVID-19: A RAPID PROSPECTIVE NATIONWIDE CONSENSUS STUDY IN SPAIN WITH 375 CASES.

Supplementary material: Photographic atlas

C. Galván Casas*, A. Català*, G. Carretero Hernández, P. Rodríguez-Jiménez, D. Fernández Nieto, A. Rodríguez-Villa Lario, I. Navarro Fernández, R. Ruiz-Villaverde, D. Falkenhain, M. Llamas Velasco, J. García-Gavín, O. Baniandrés, C. González-Cruz, V. Morillas-Lahuerta, X. Cubiró, I. Figueras Nart, G. Selda-Enriquez, J. Romaní, X. Fustà-Novell, A. Melian-Olivera, M. Roncero Riesco, P. Burgos-Blasco, J. Sola Ortigosa, M. Feito Rodriguez, I. García-Doval

British Journal of Dermatology 2020

©This material is subject to copyright (19th April 2020). Patients
have authorized the reproduction for research and teaching.
Any other use is forbidden.

Index

Pseudo-chilblain – Confirmed cases.....	2
Pseudo-chilblain – Suspected cases	7
Vesicular Eruption – Confirmed cases.....	17
Vesicular Eruption – Suspected cases	26
Urticarial Eruption – Confirmed cases	39
Urticarial Eruption – Suspected cases.....	48
Maculopapular eruption – Confirmed cases.....	52
Pityriasis rosea-like	52
Perifollicular eruption	55
Erythema multiforme-like	57
Pseudovesicular or resembling erythema elevatum diutinum	59
Purpuric eruptions.....	60
Bilateral axillary purpuric eruption	62
Morbilliform eruptions.....	64
Palmar erythema.....	66
Erythema	67
Maculopapular eruption – Suspected cases	68
Pityriasis rosea-like.....	68
Perifollicular eruption	72
Erythema multiforme-like	74
Pseudovesicular or resembling erythema elevatum diutinum	77
Purpuric eruption	82
Bilateral axillary purpuric eruption	83
Morbilliform eruptions.....	84
Palmar erythema.....	86
Erythema	87
Livedoid or necrotic lesions - Confirmed cases.....	88
Livedoid or necrotic lesions - Suspected cases	94

Pseudo-chilblain – Confirmed cases











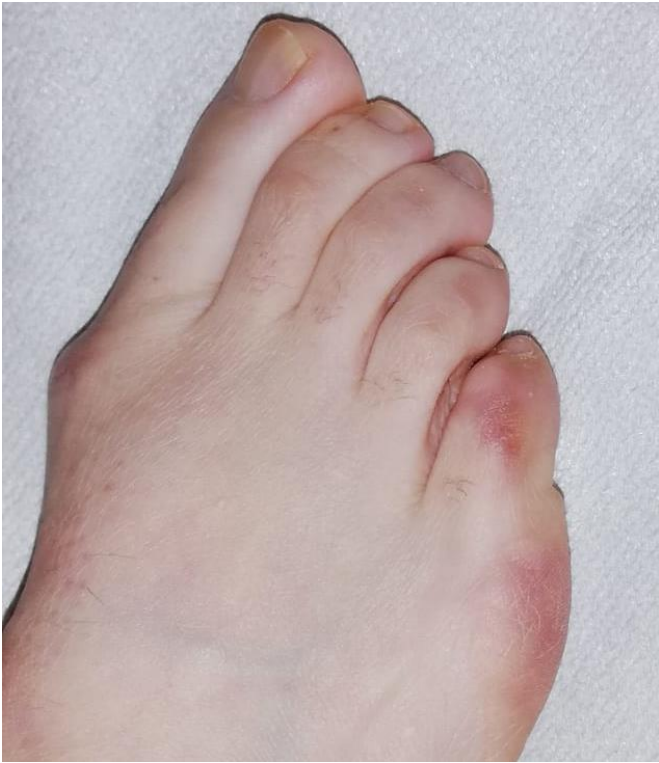

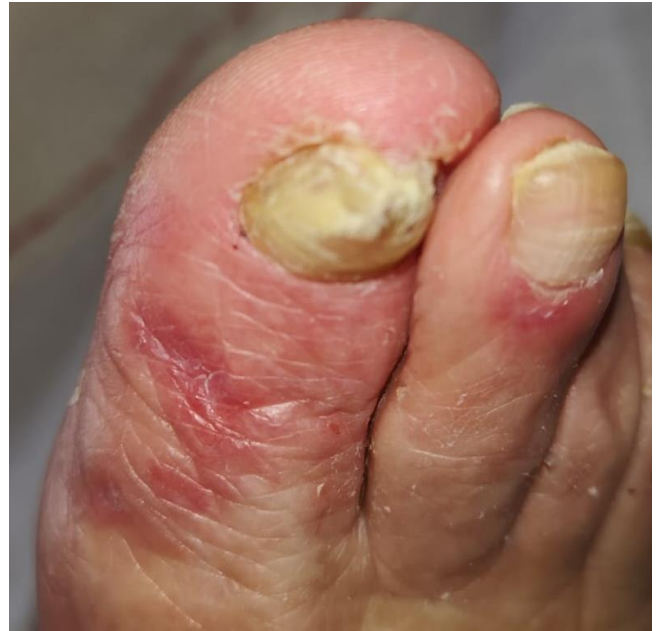

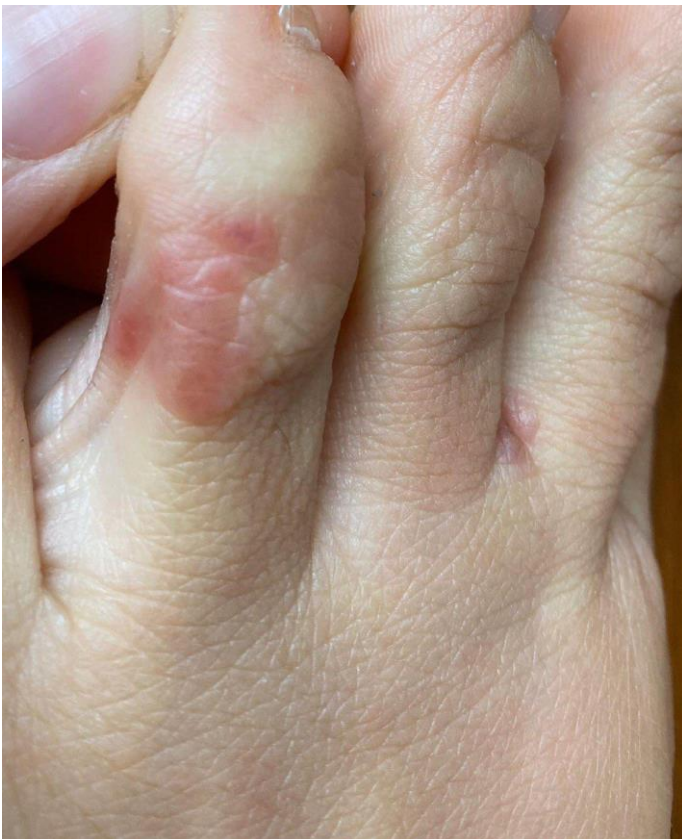

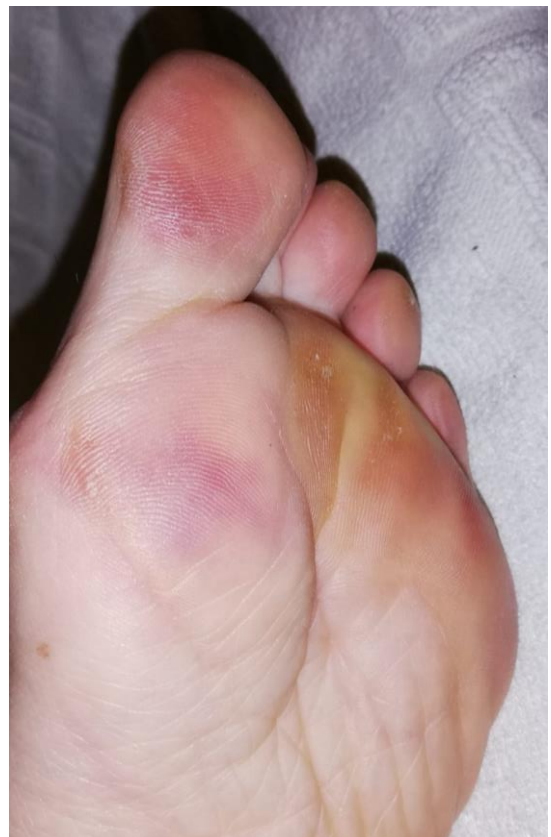

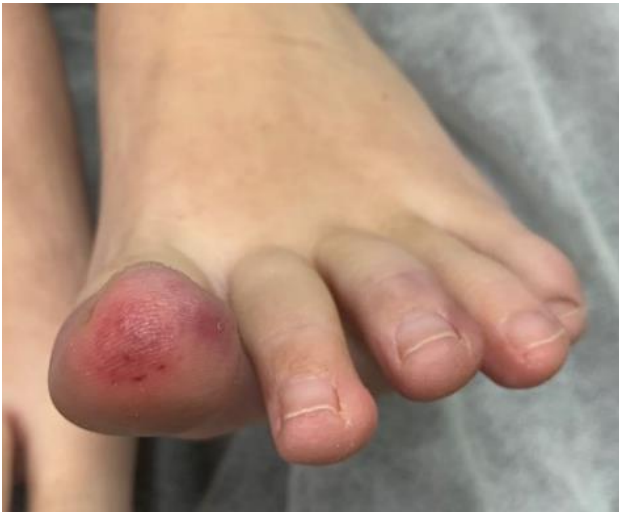

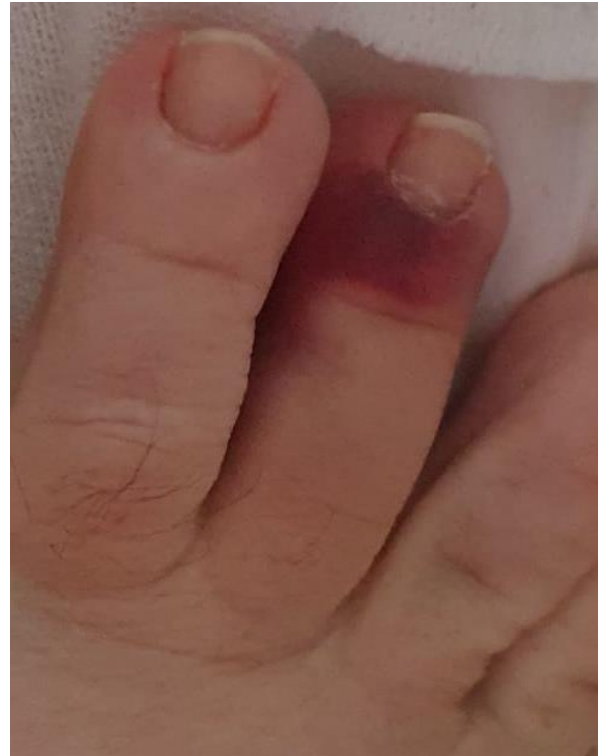

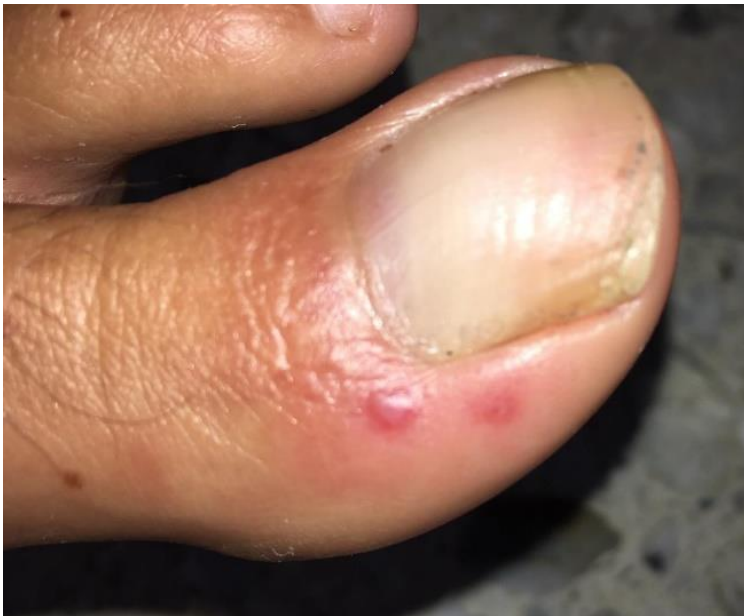

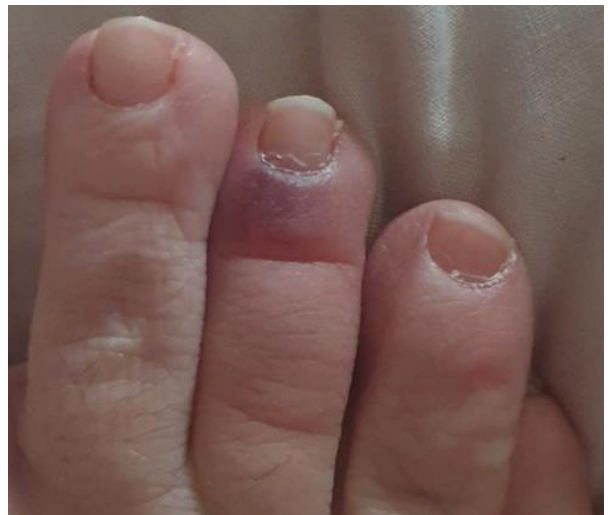

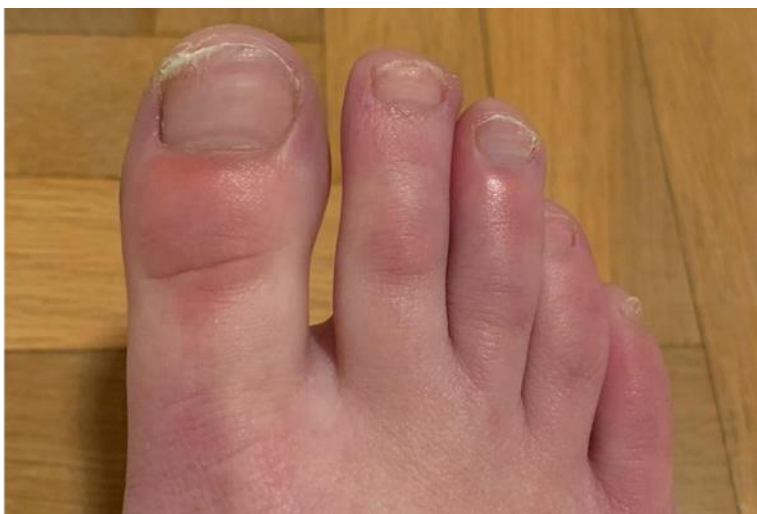

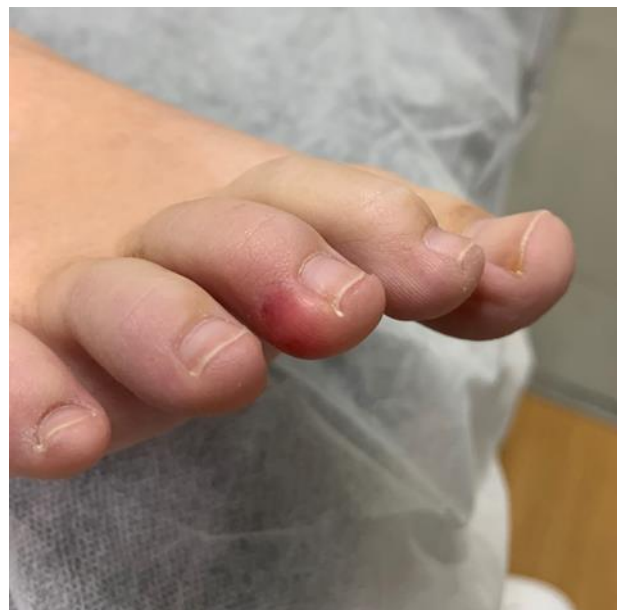

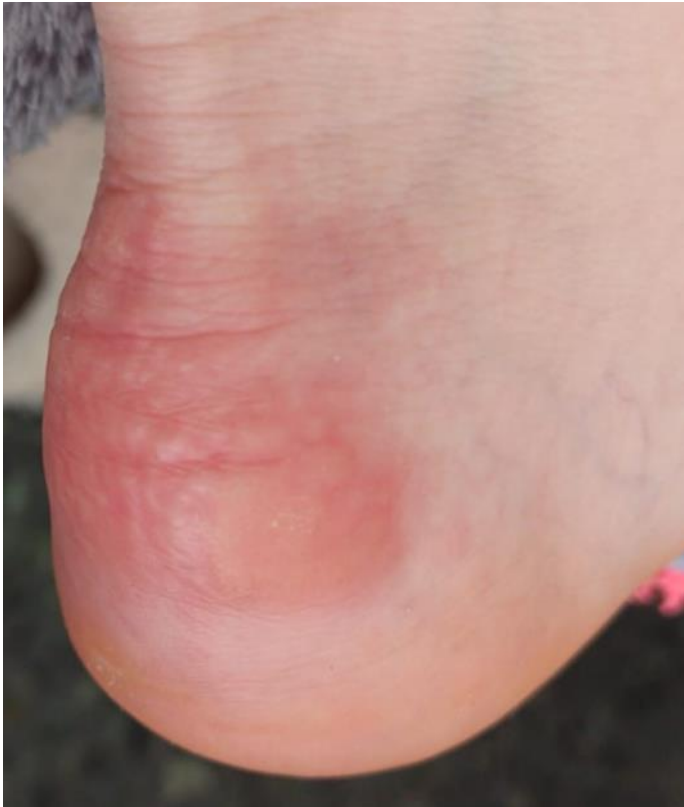

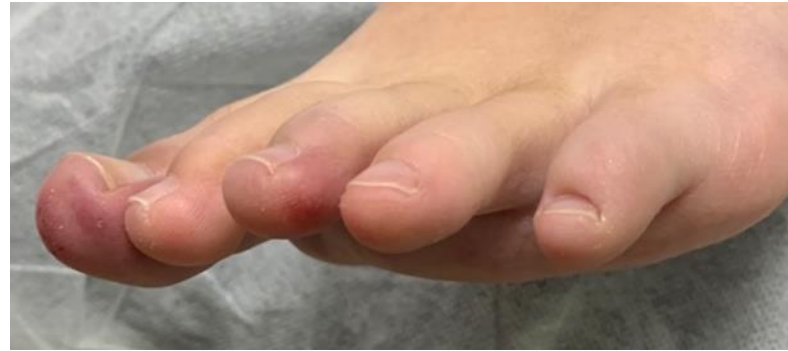

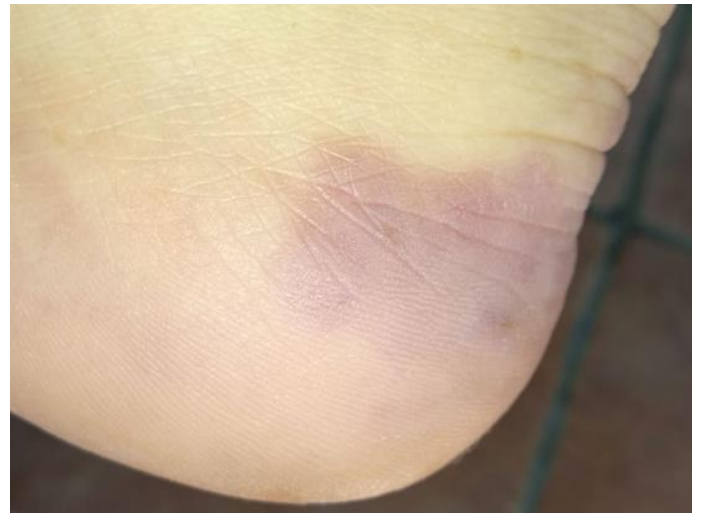

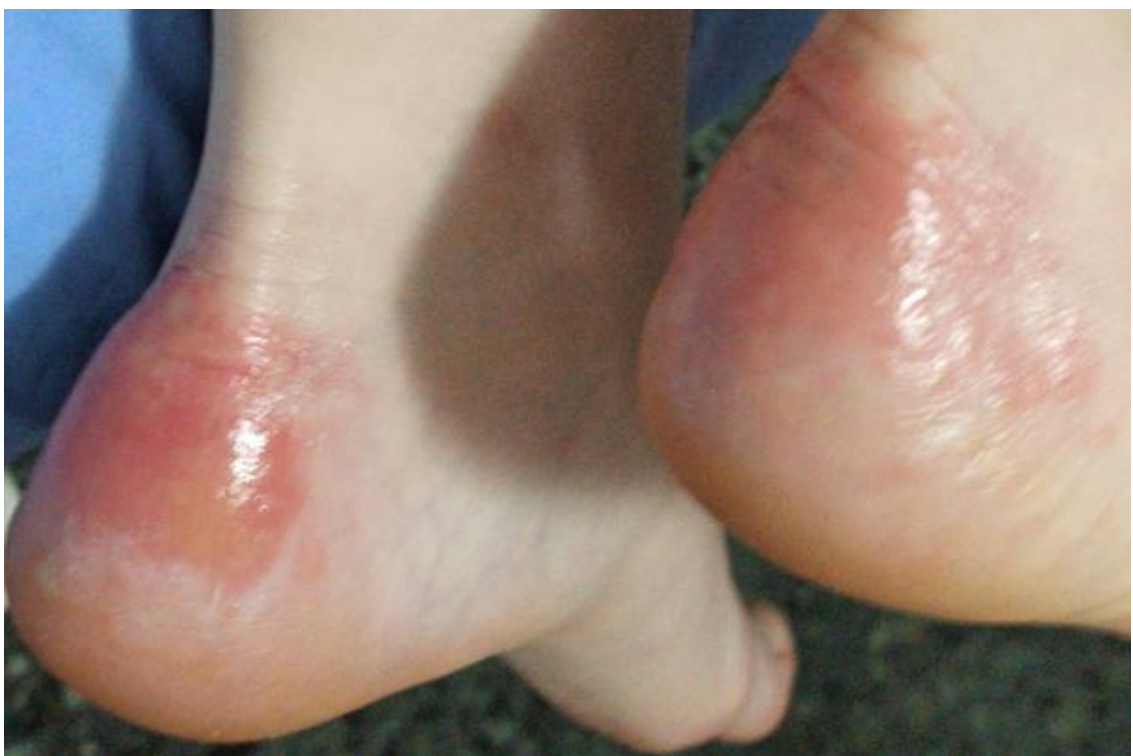

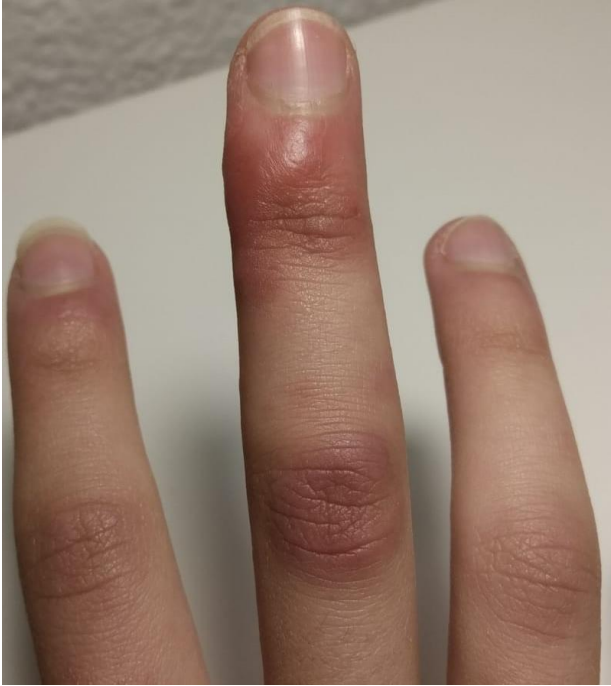

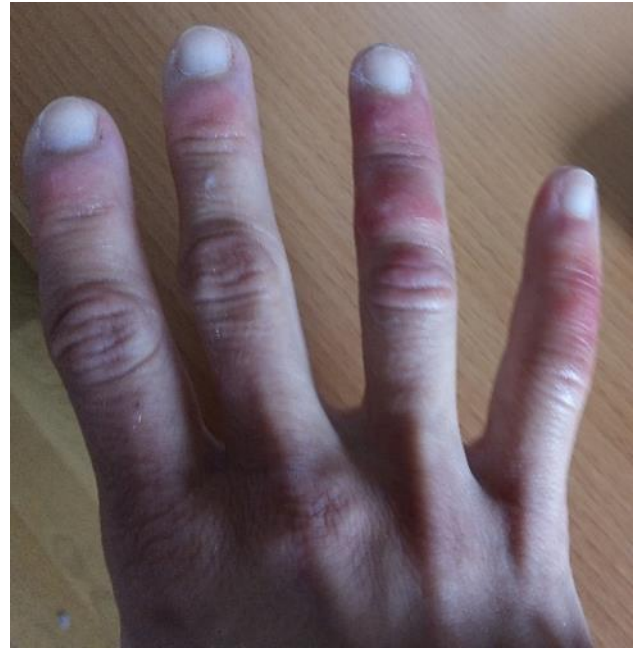

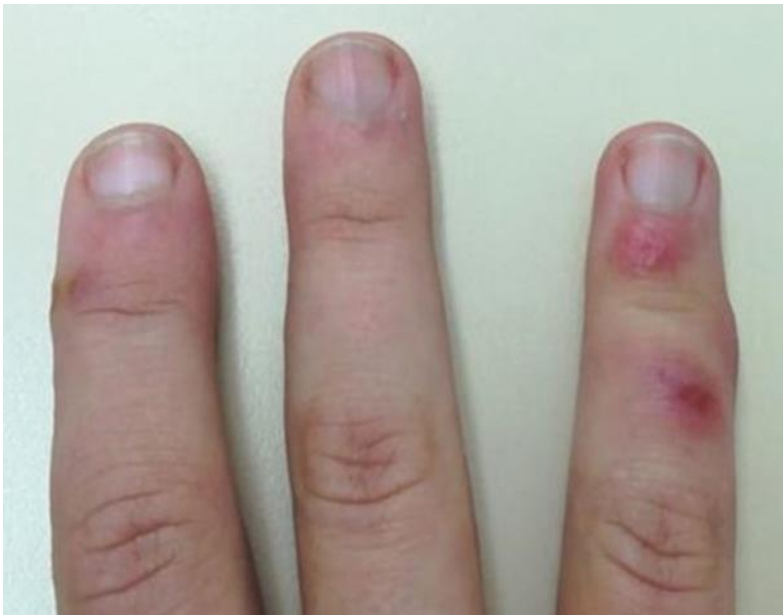

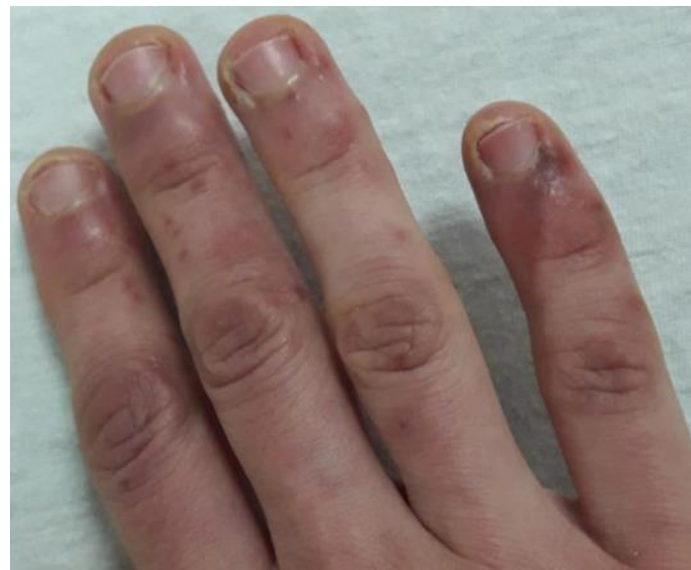

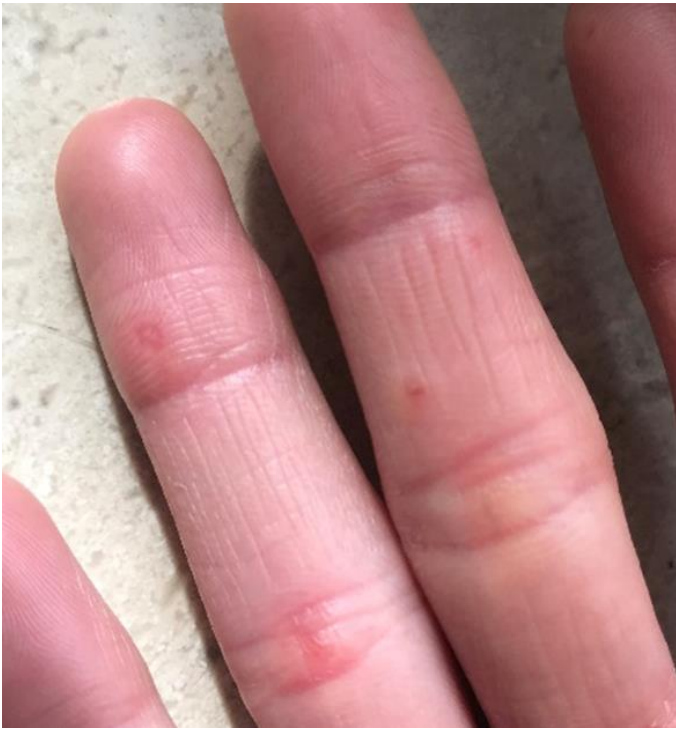

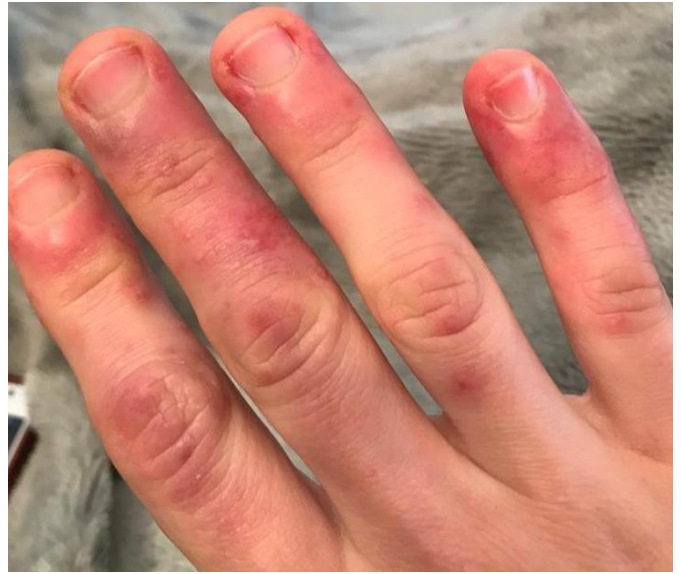

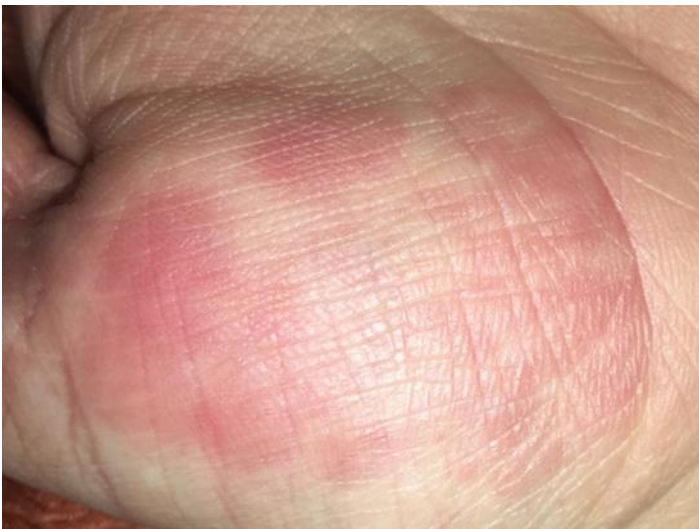

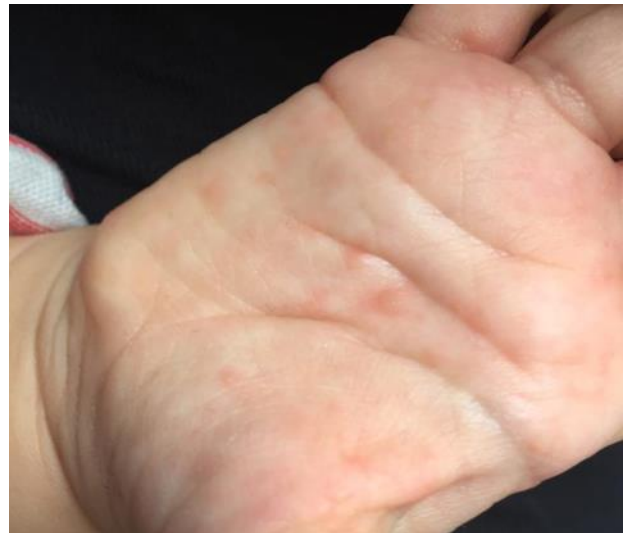

Pseudo-chilblain – Suspected cases





















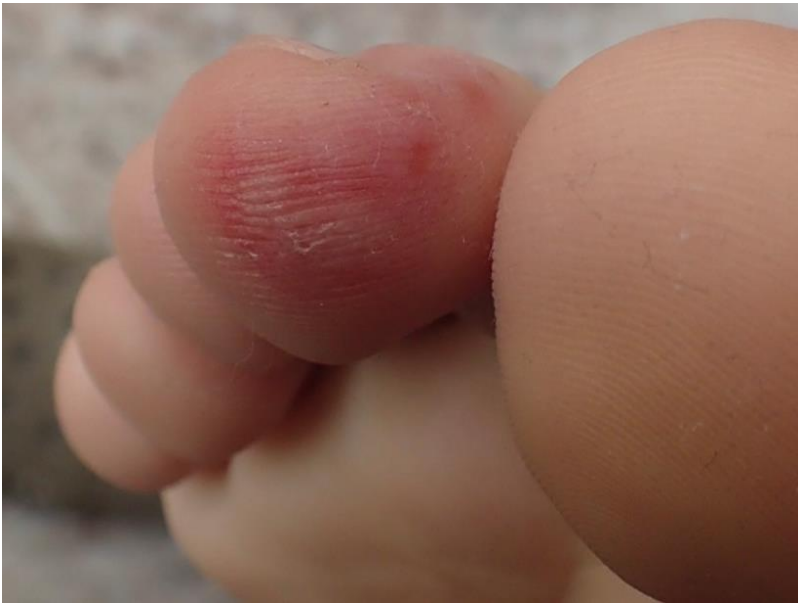

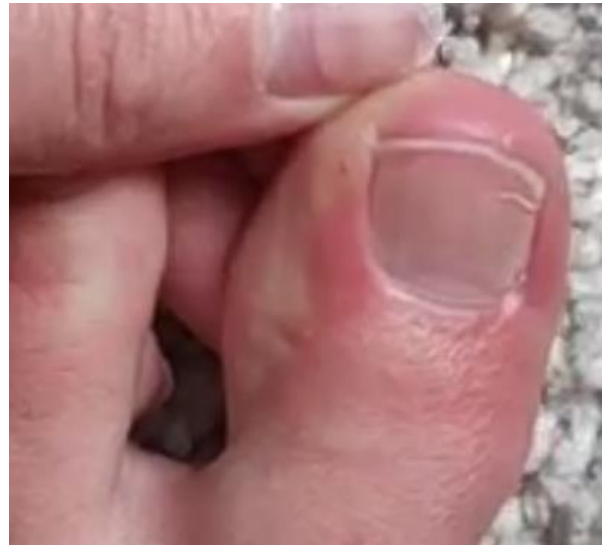

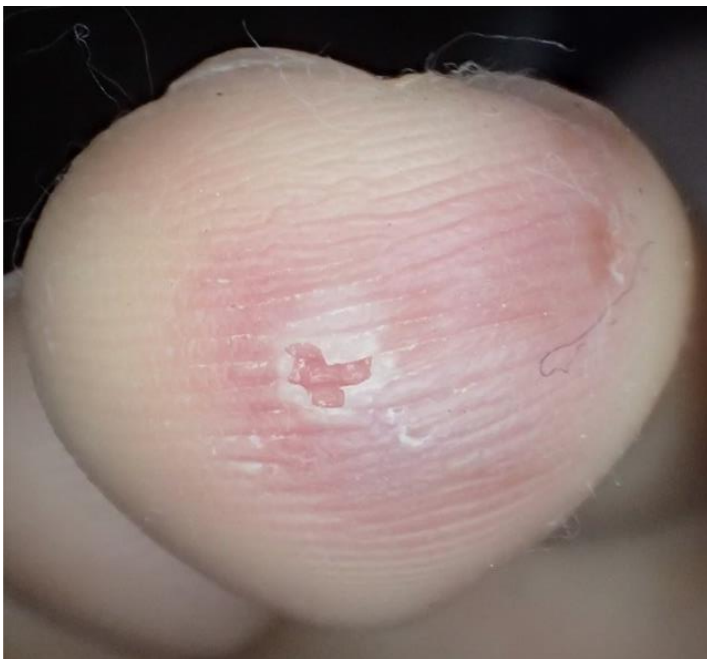

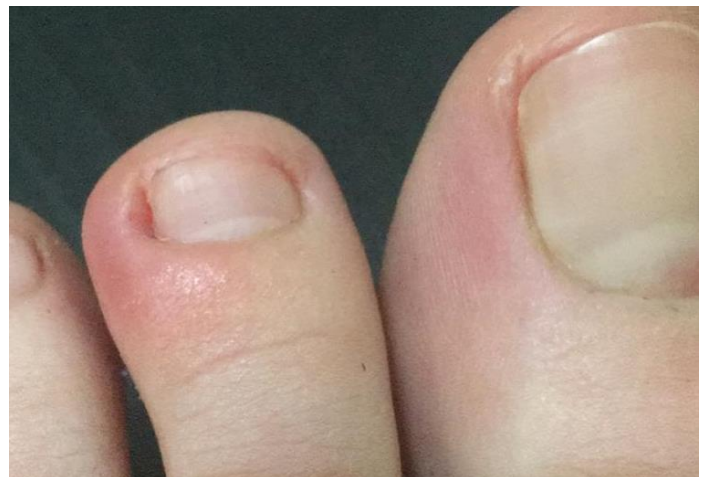

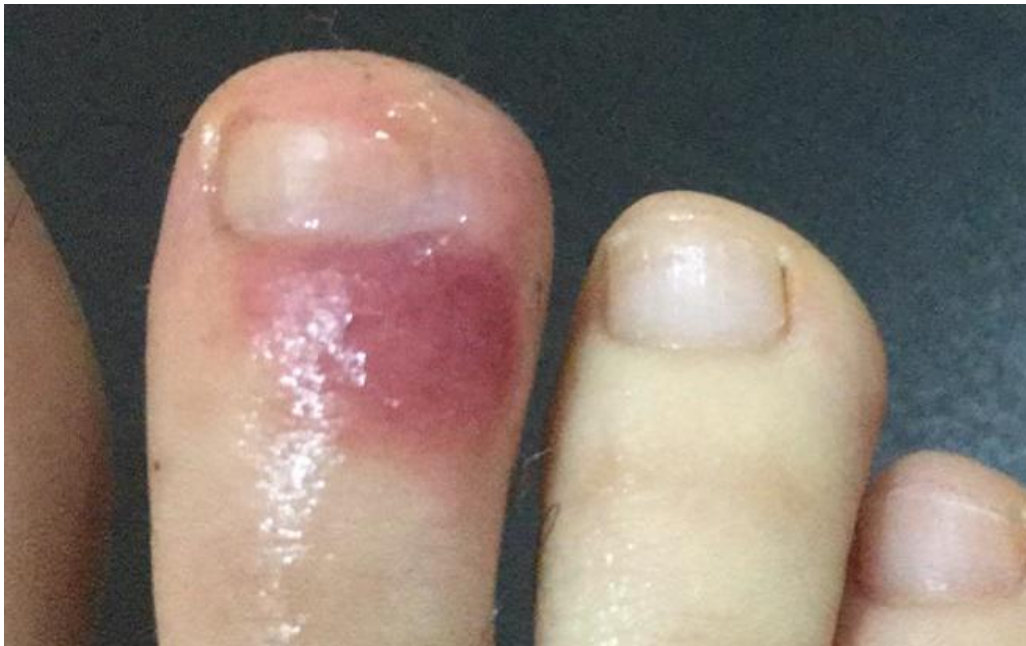

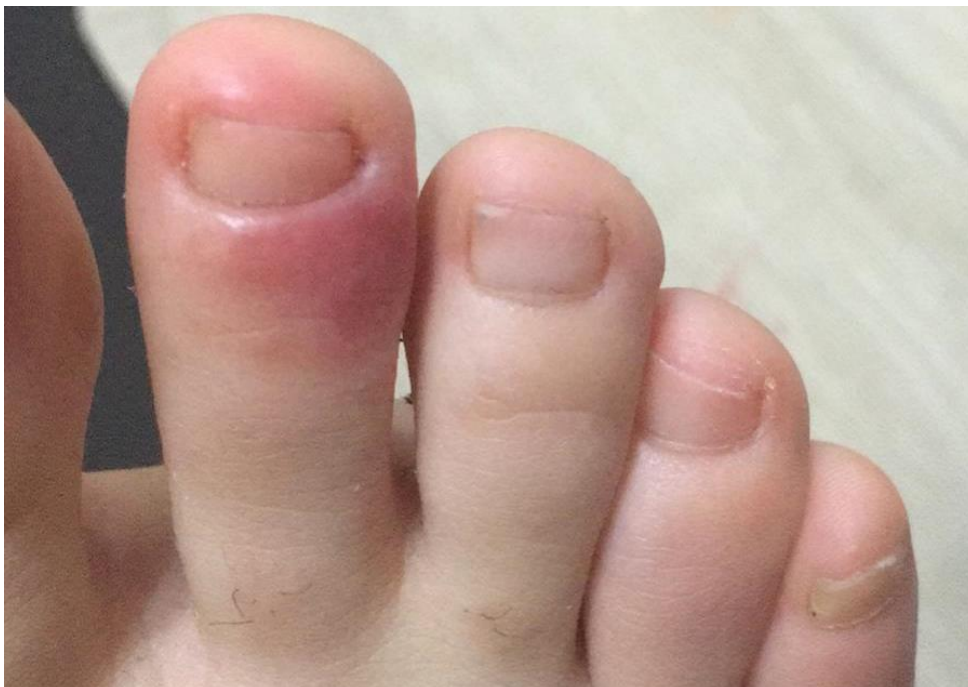

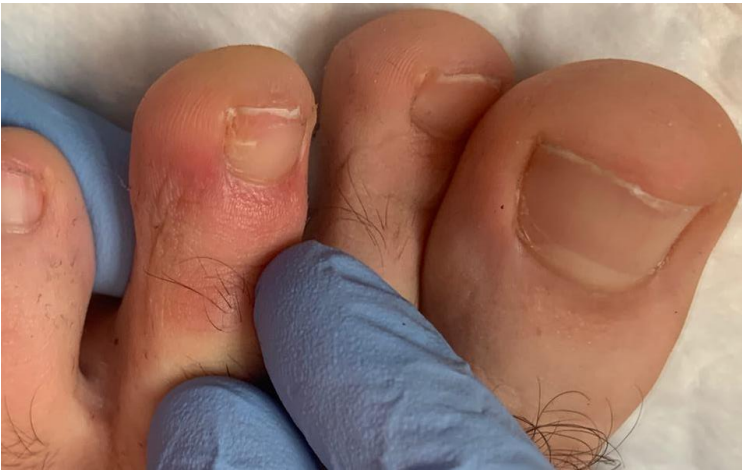

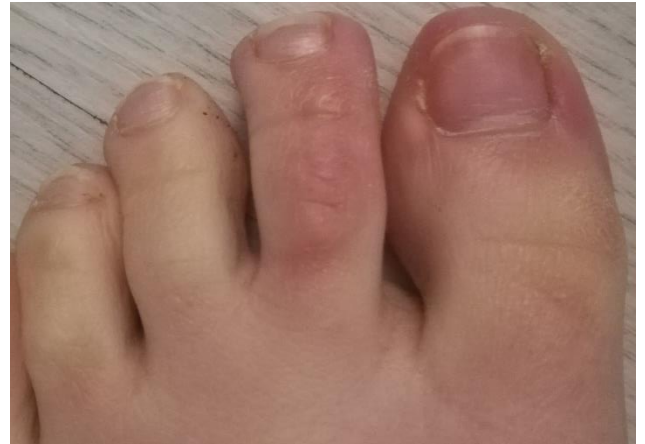

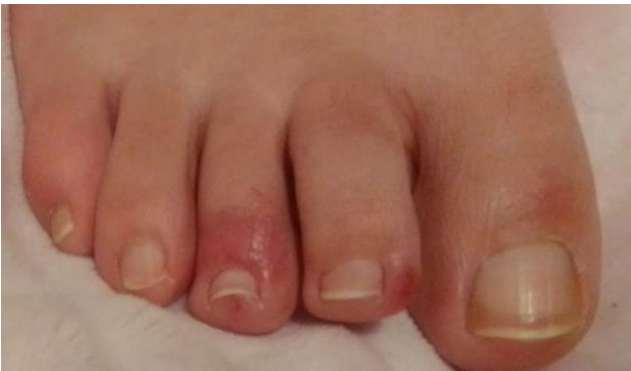

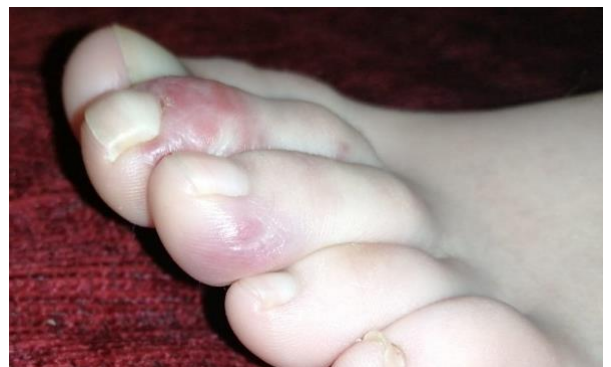

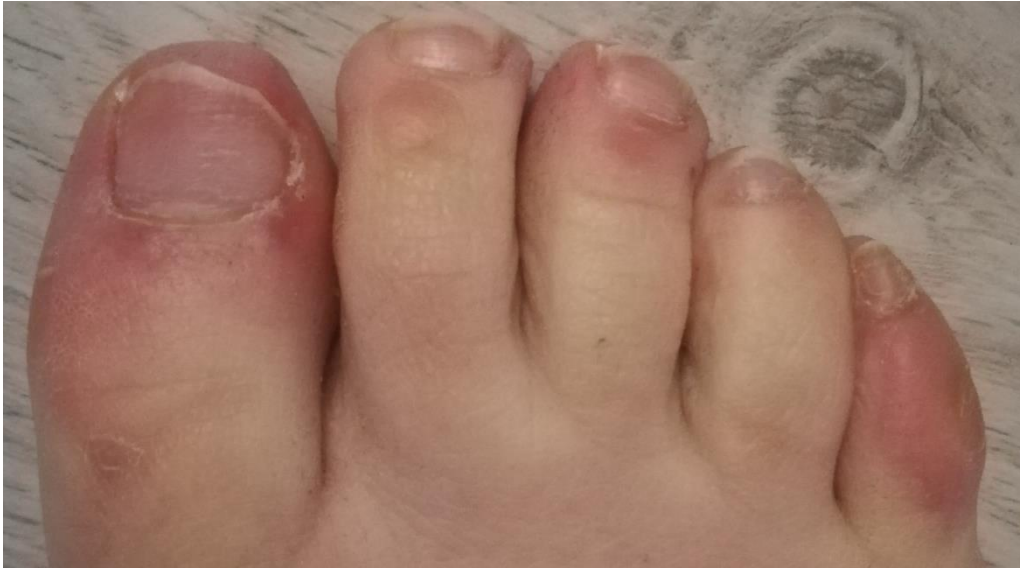

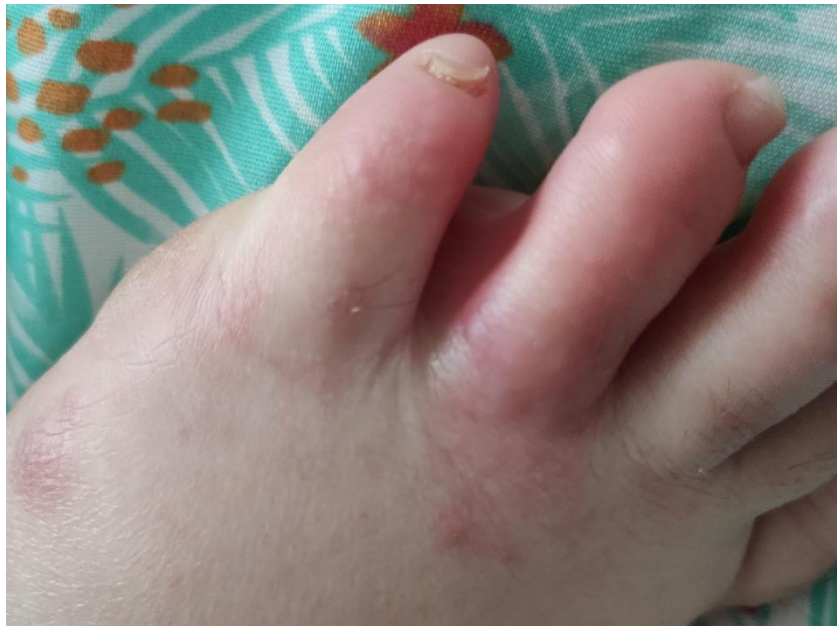

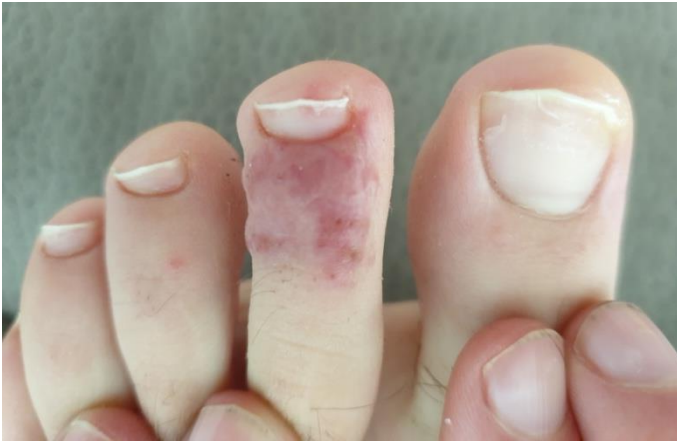

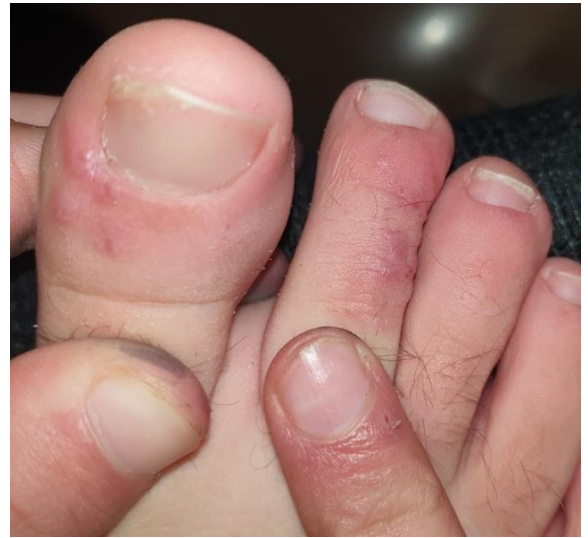

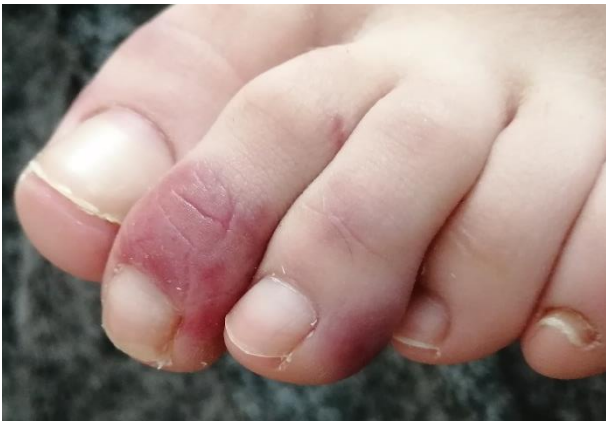

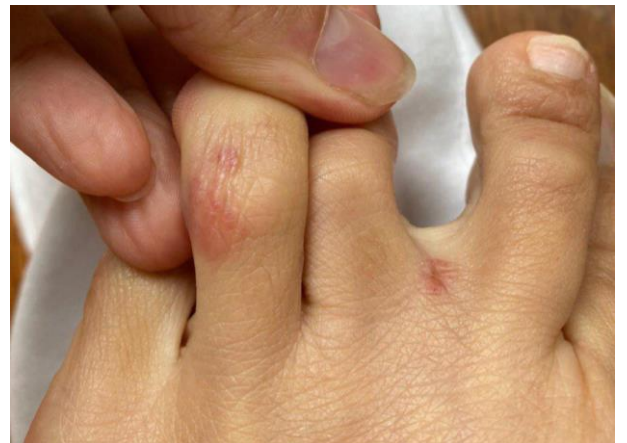

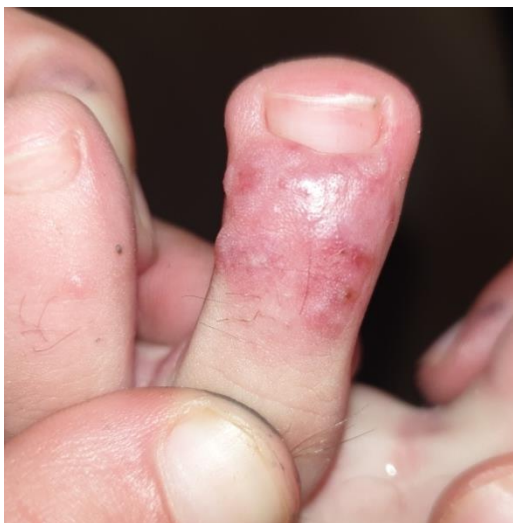

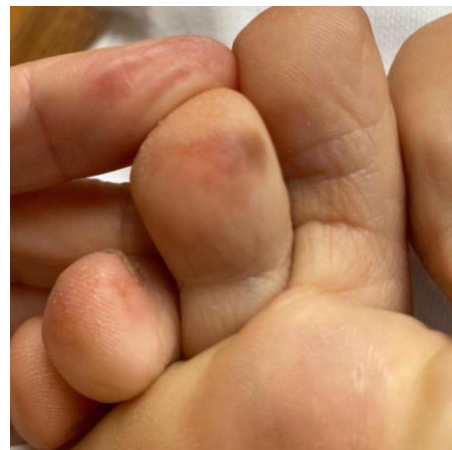

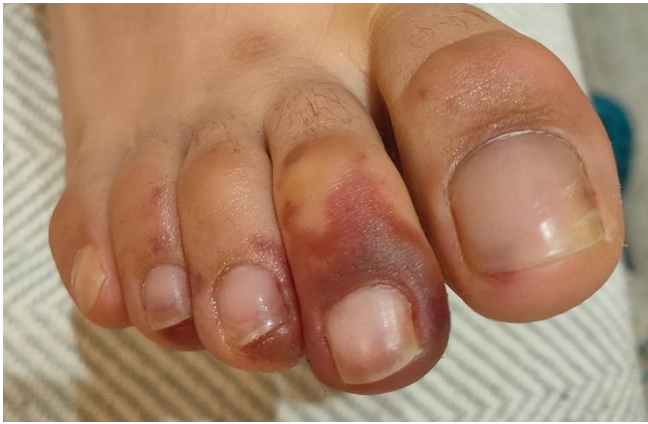

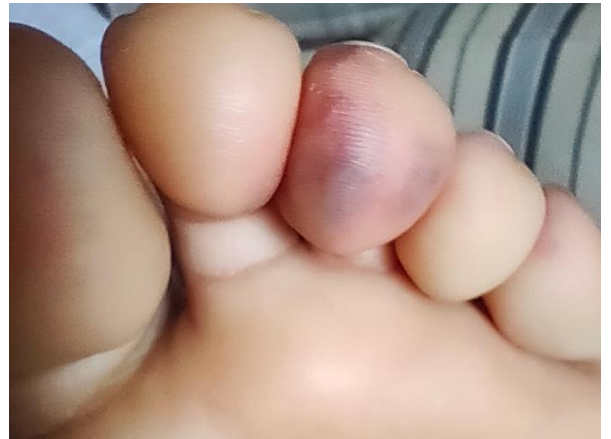

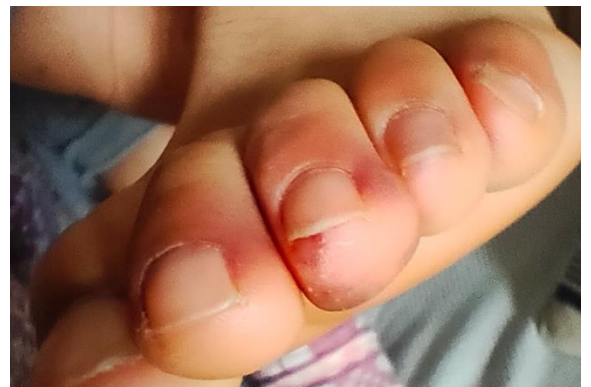

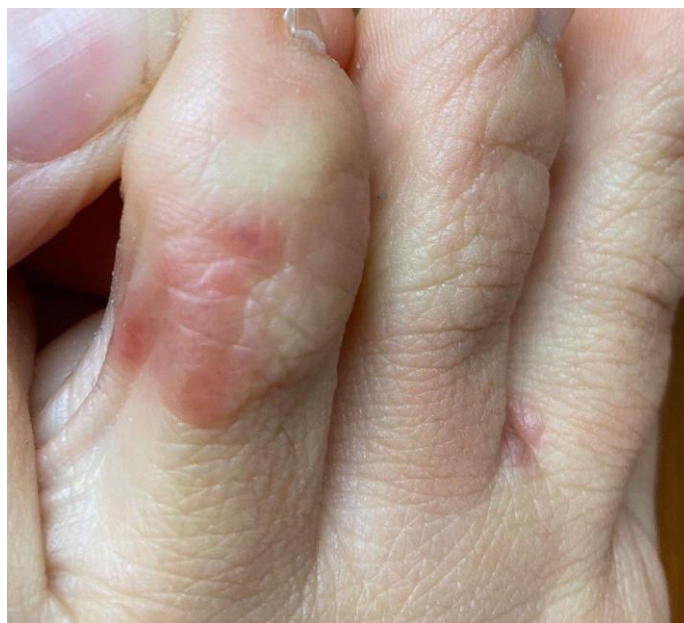

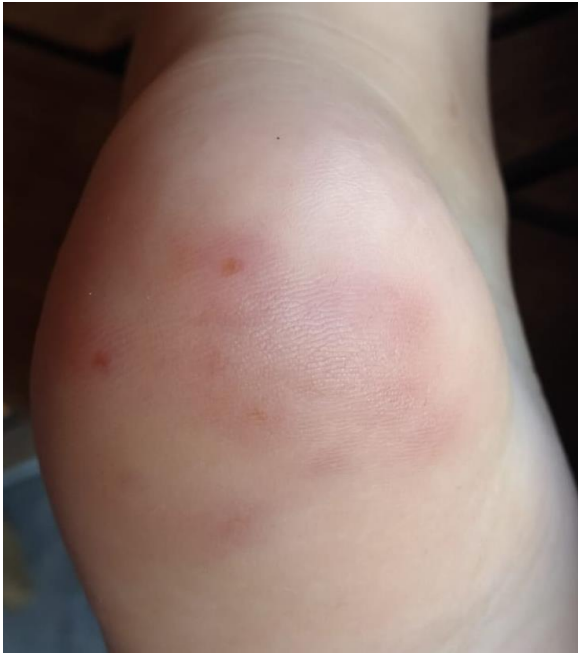

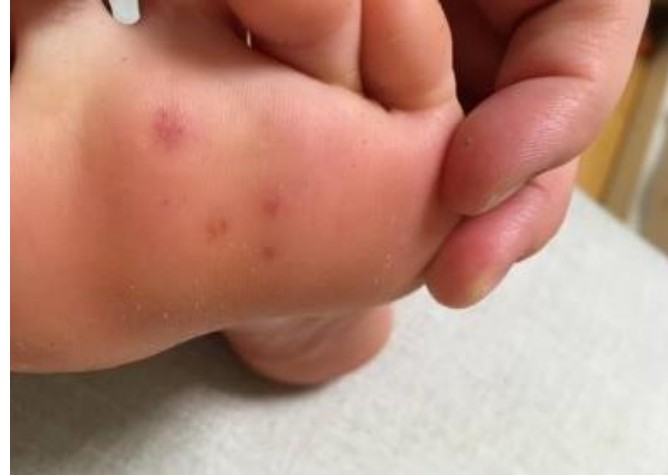

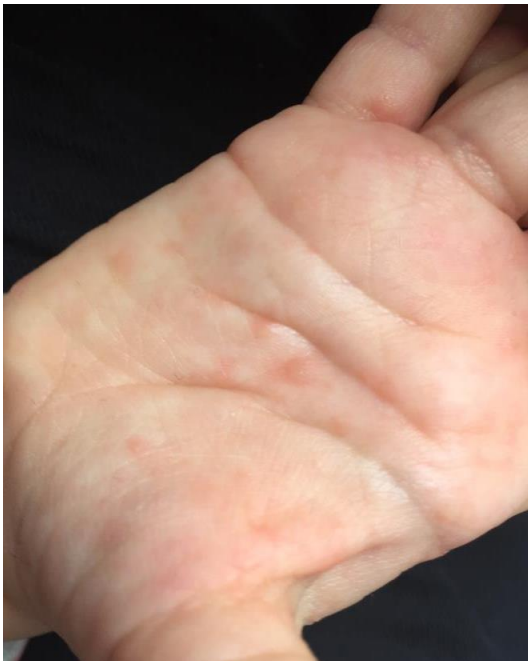

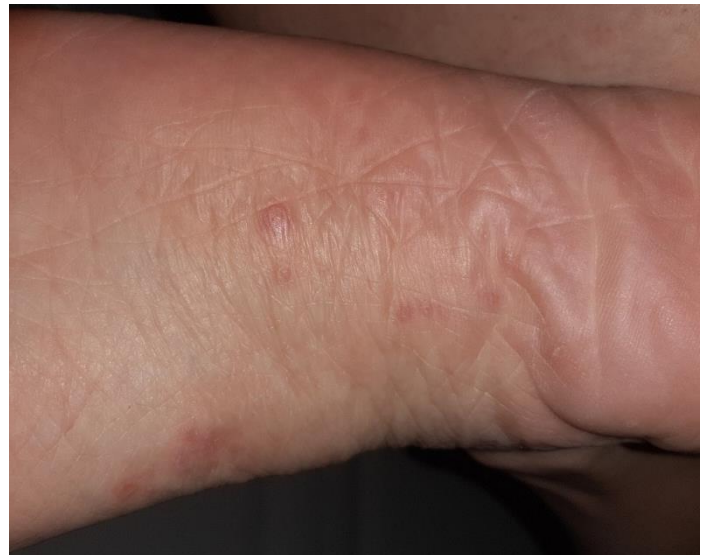

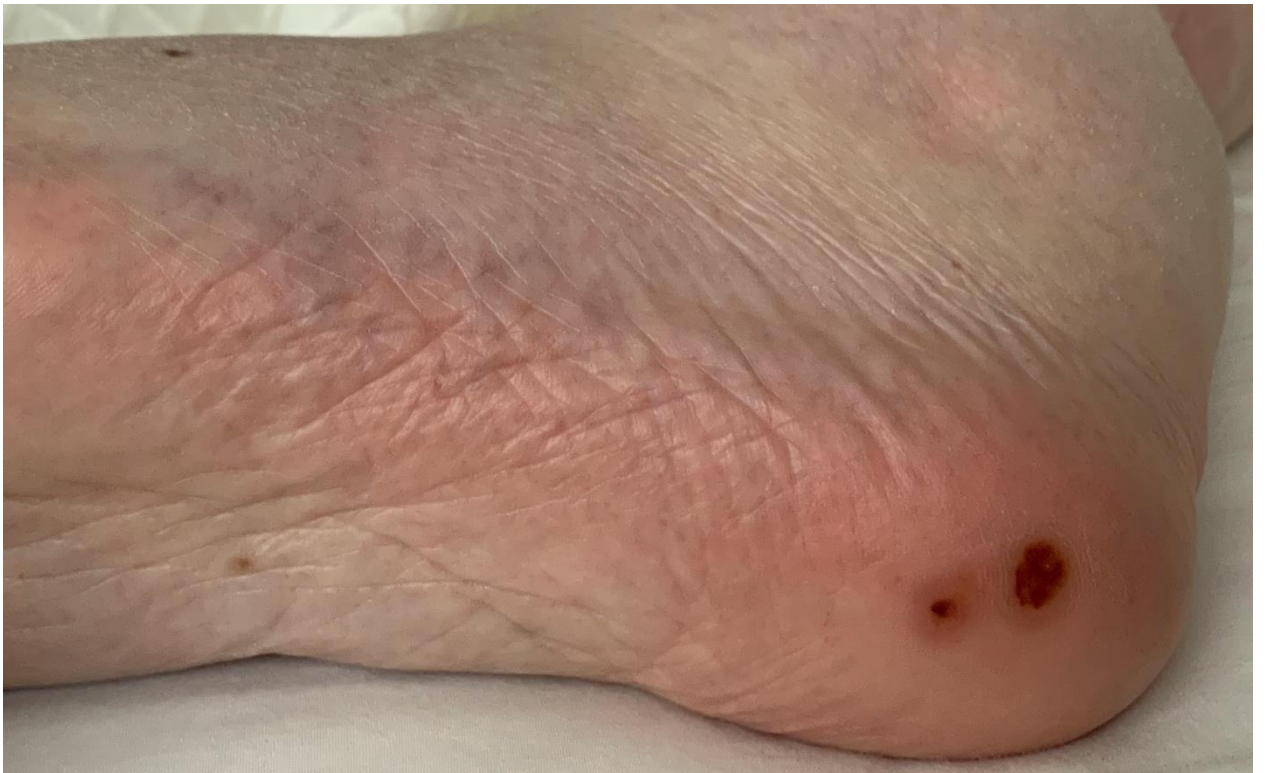

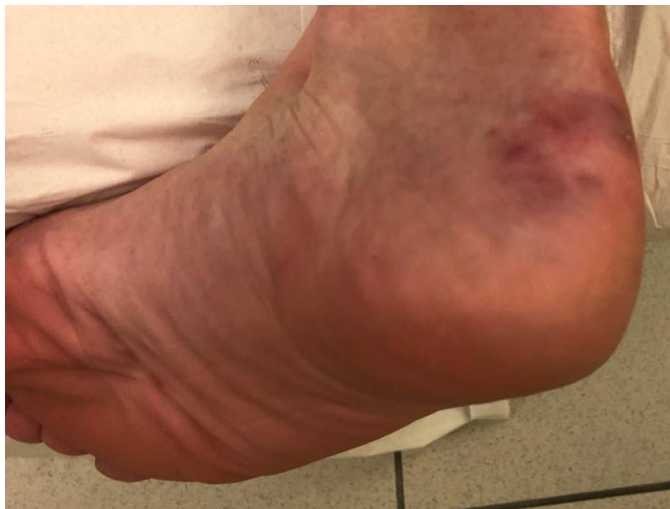

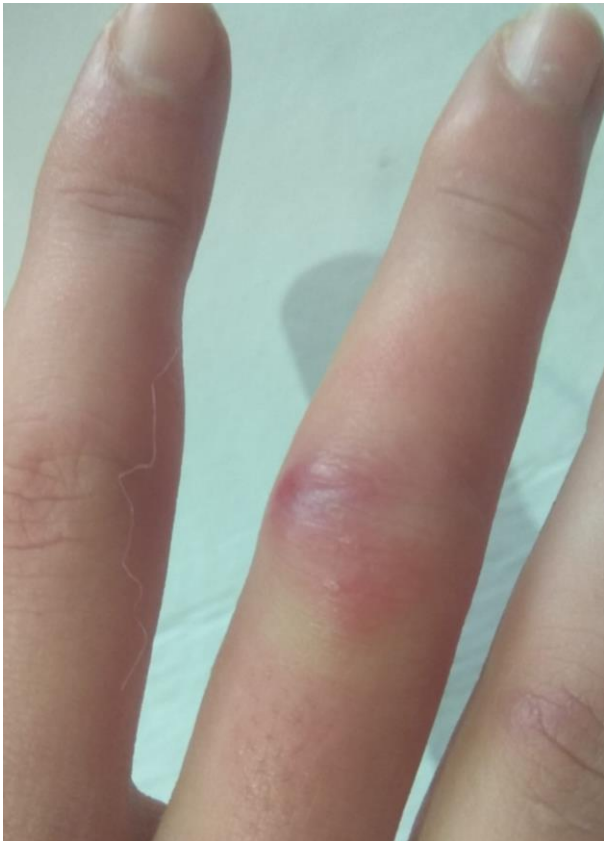

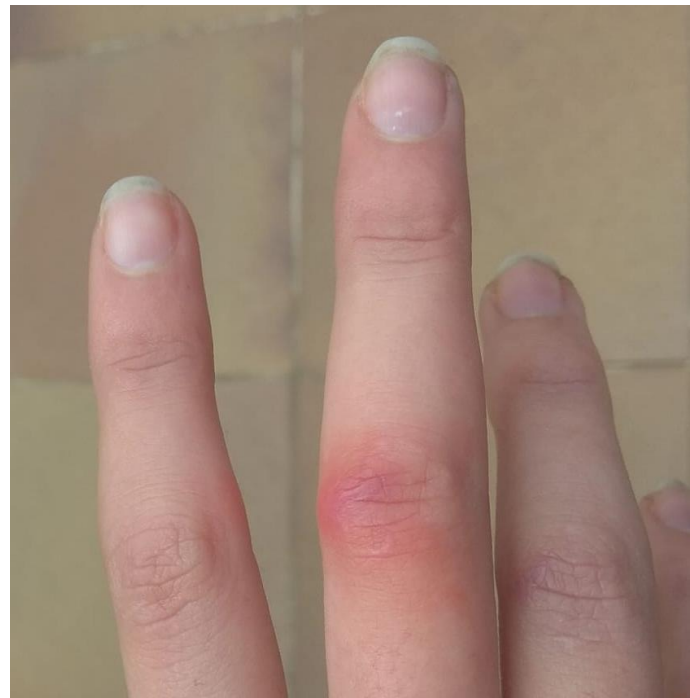

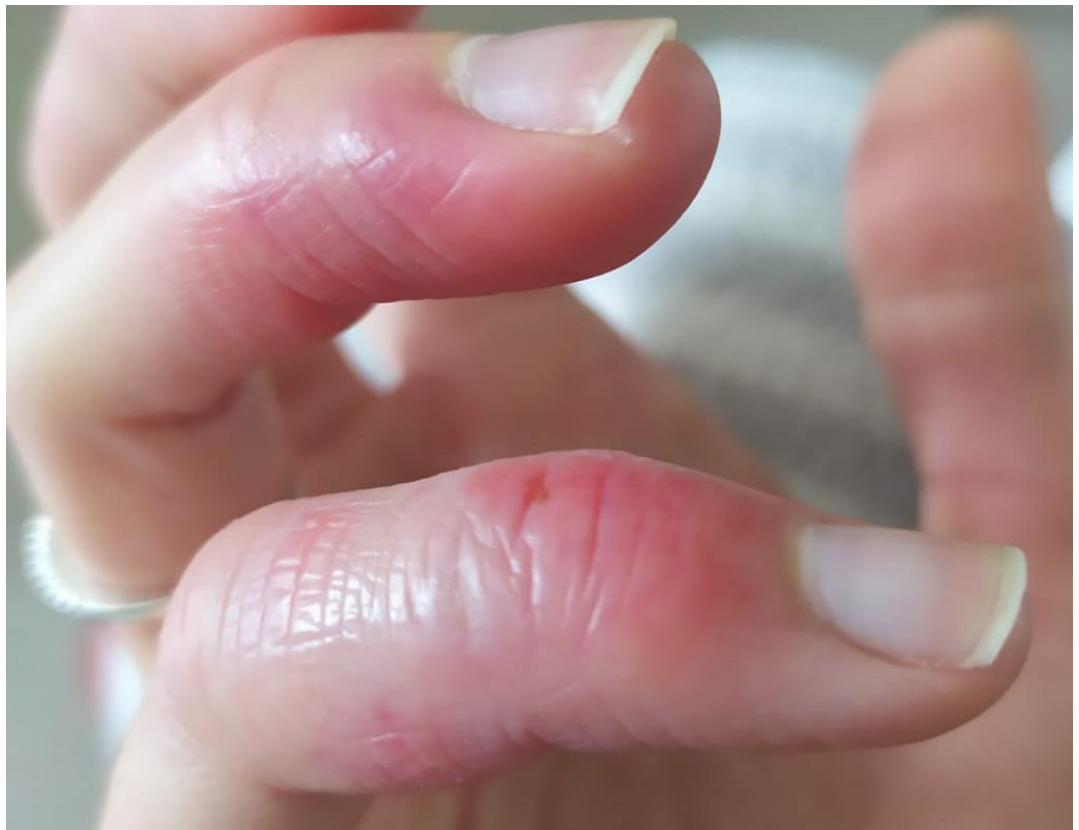

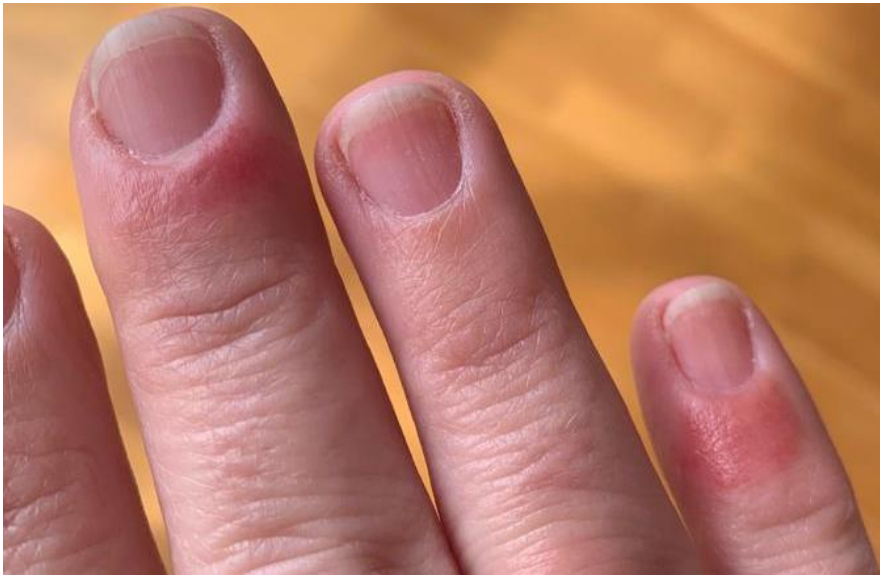

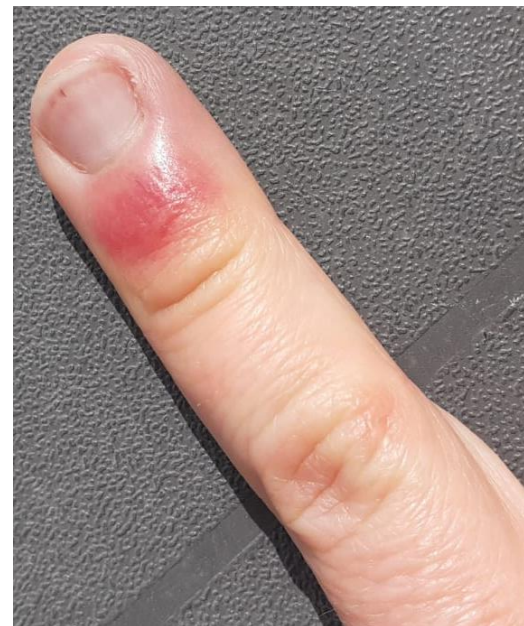

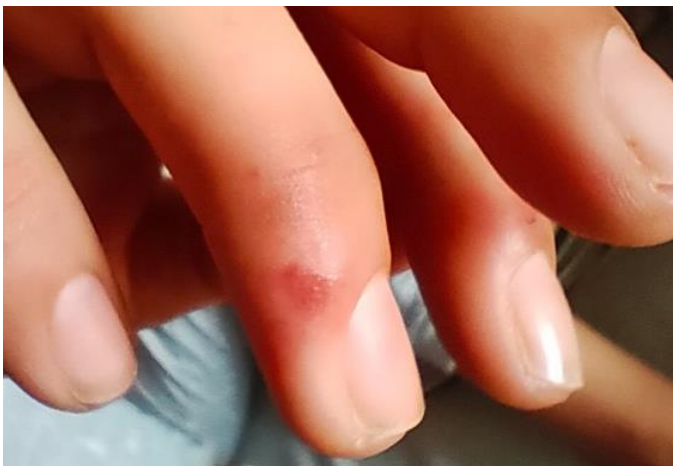

Vesicular Eruption – Confirmed cases













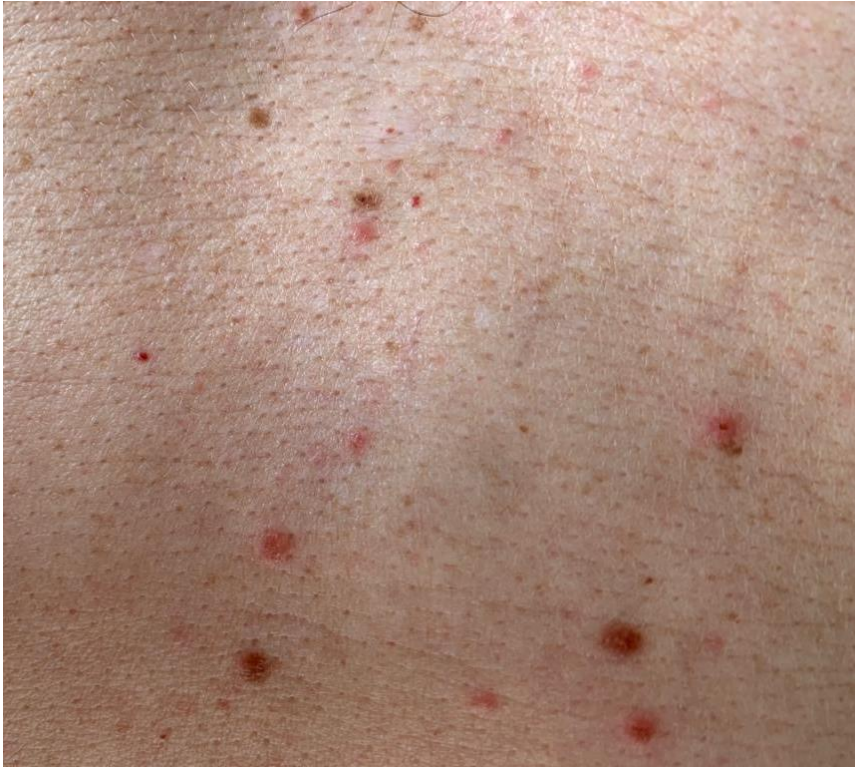

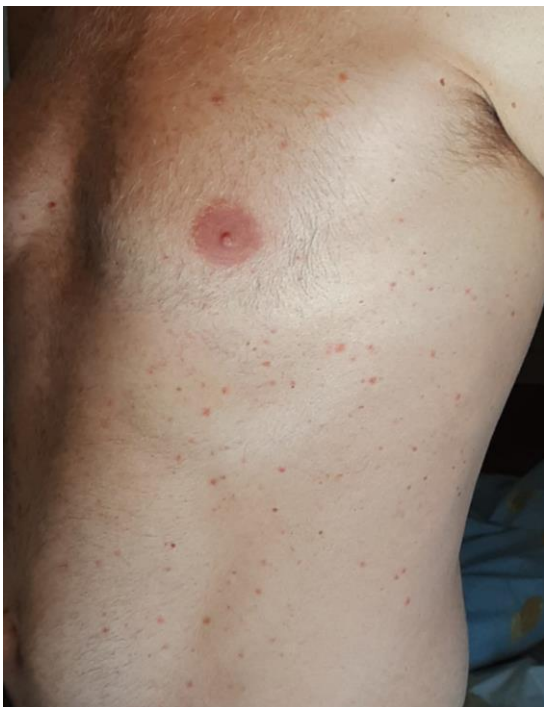

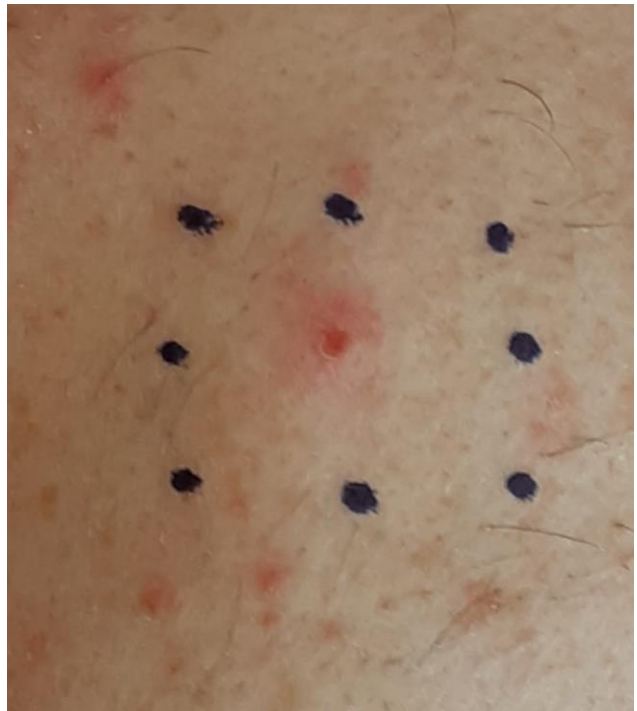

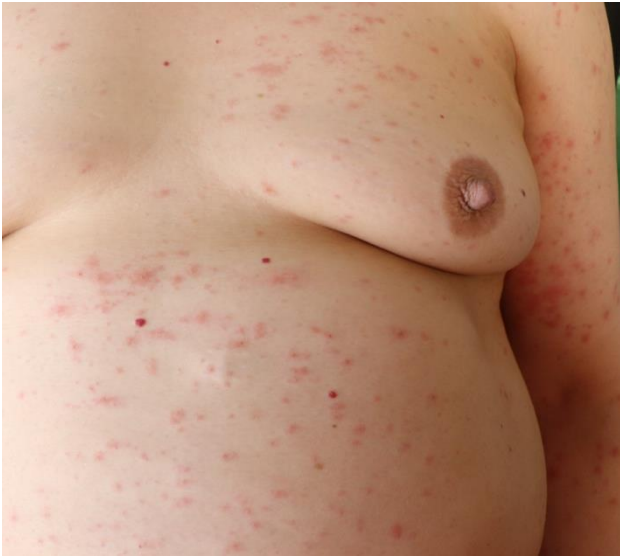

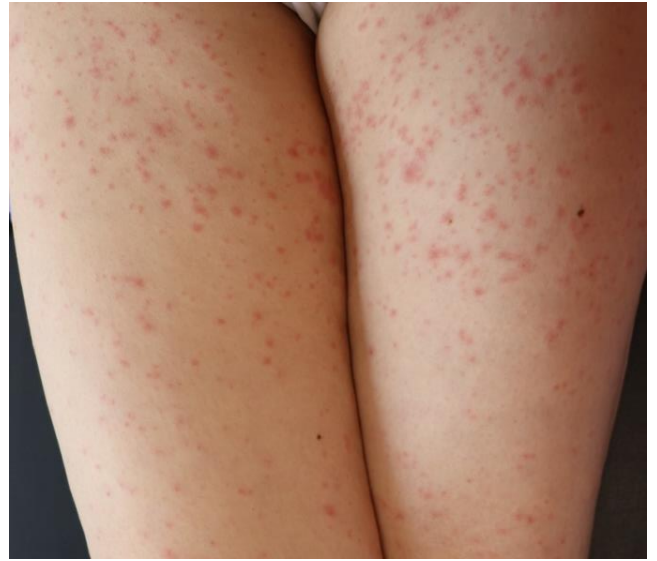

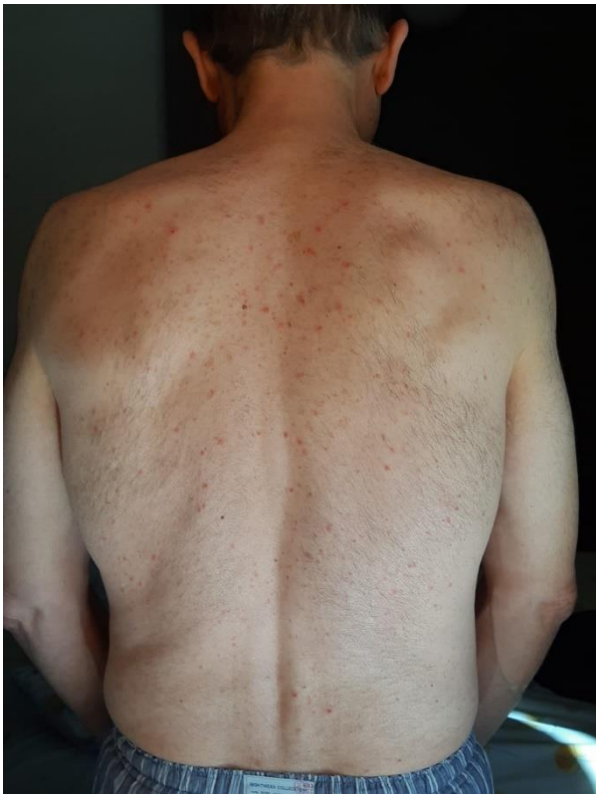

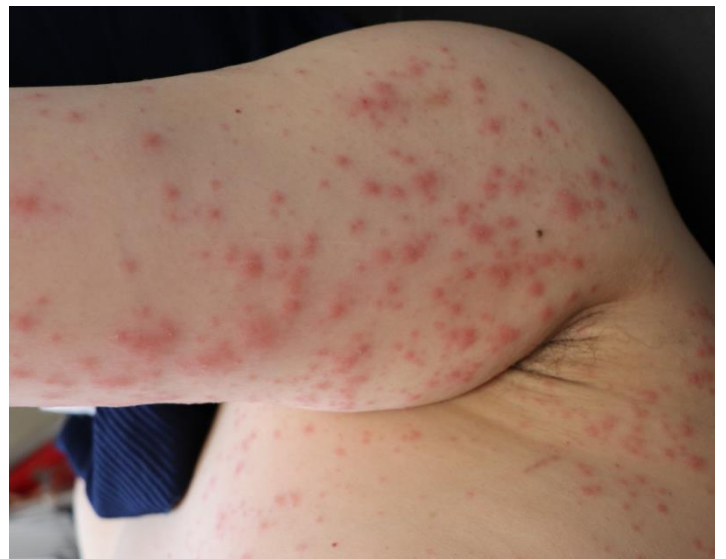

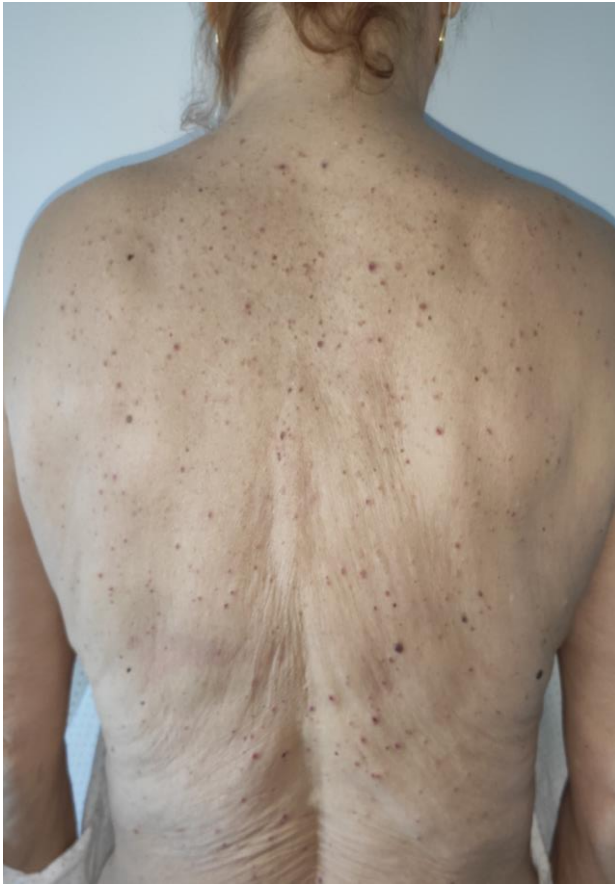

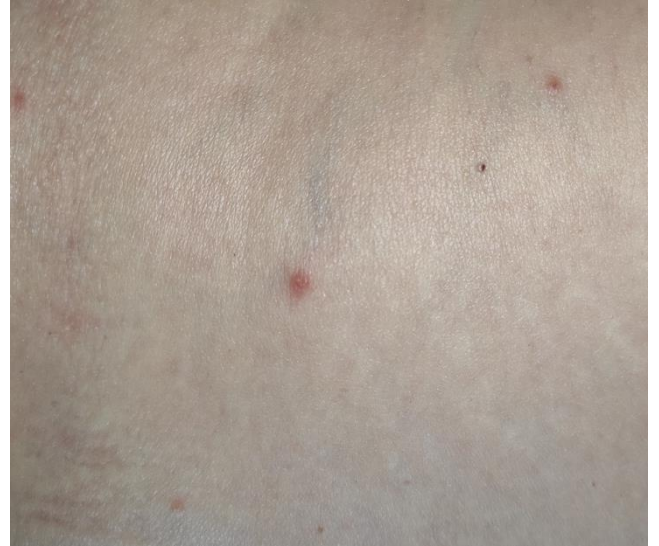

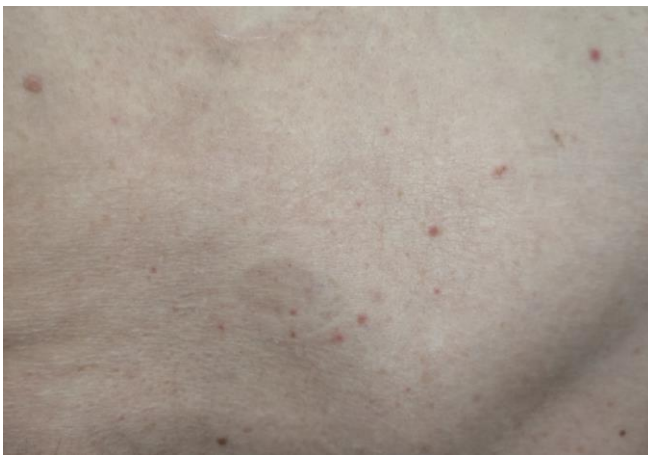

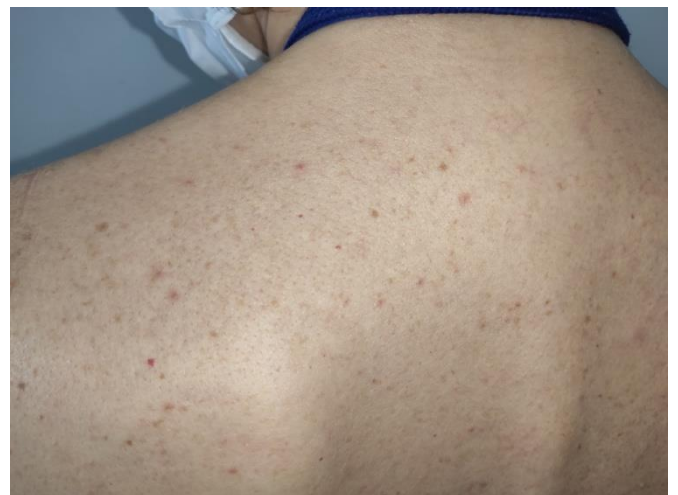

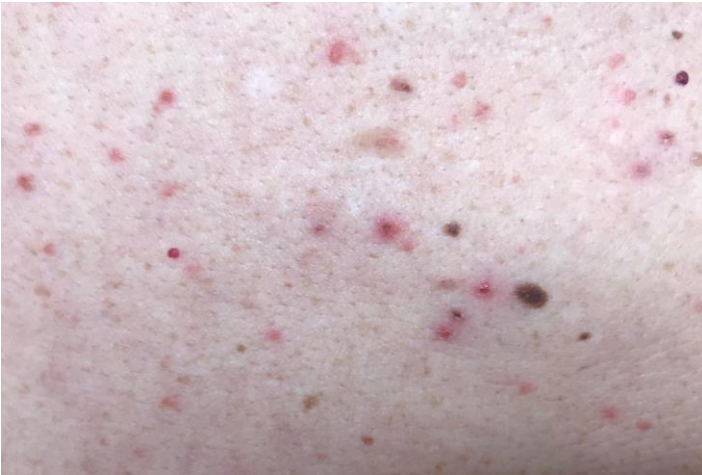

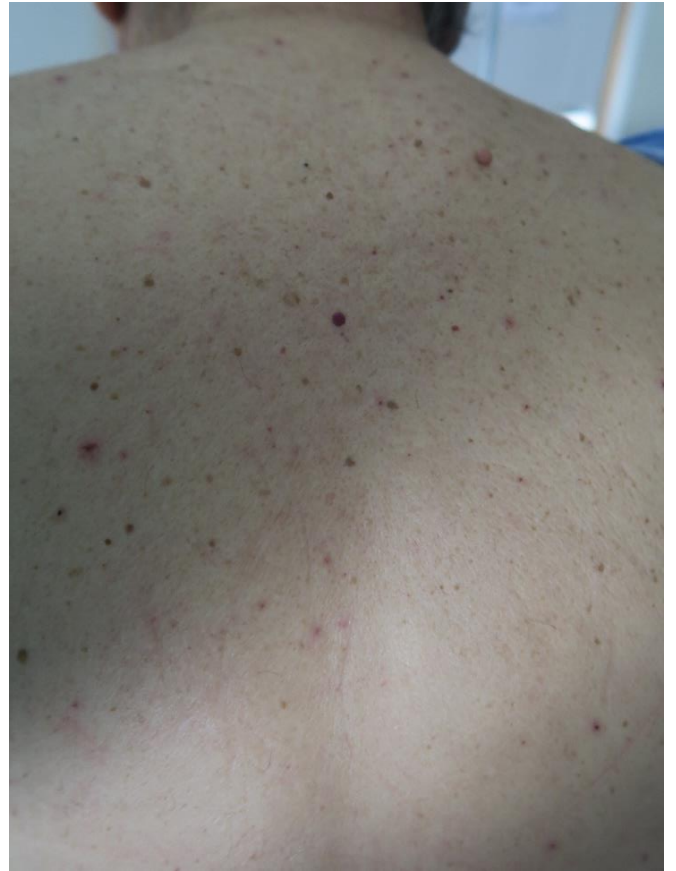

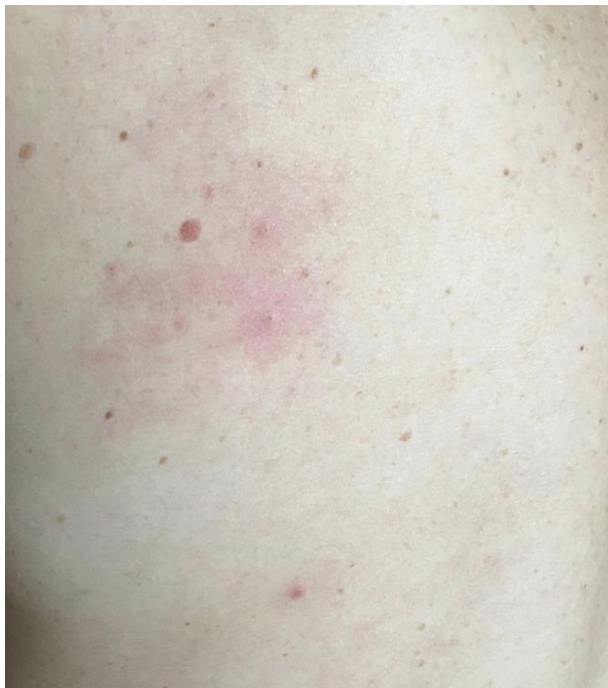

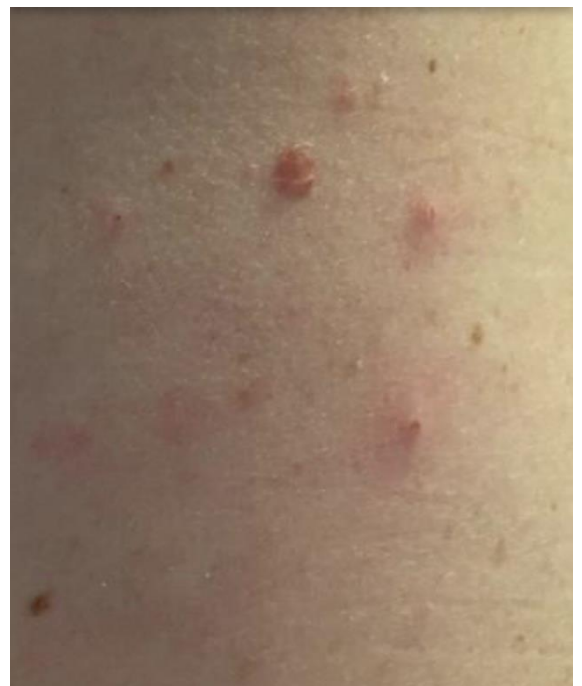

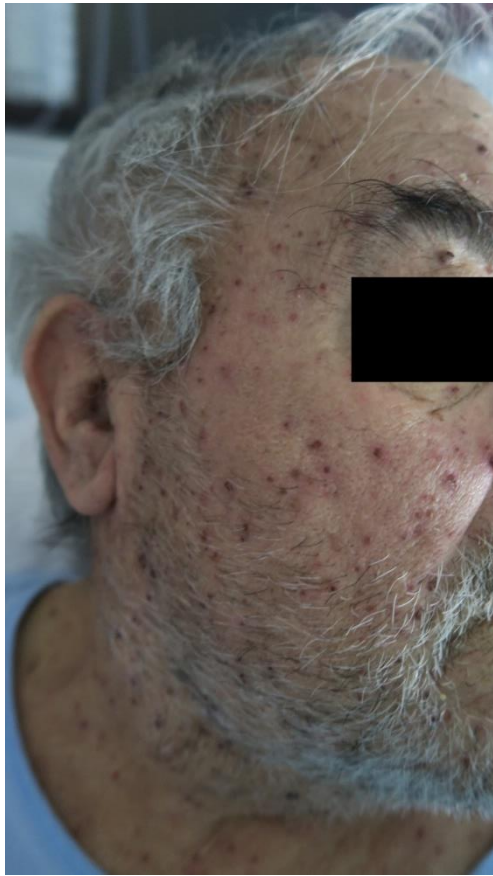

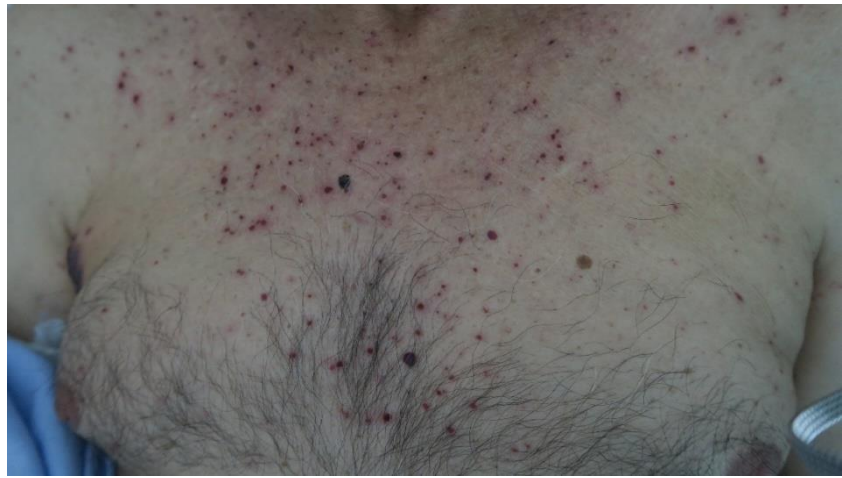

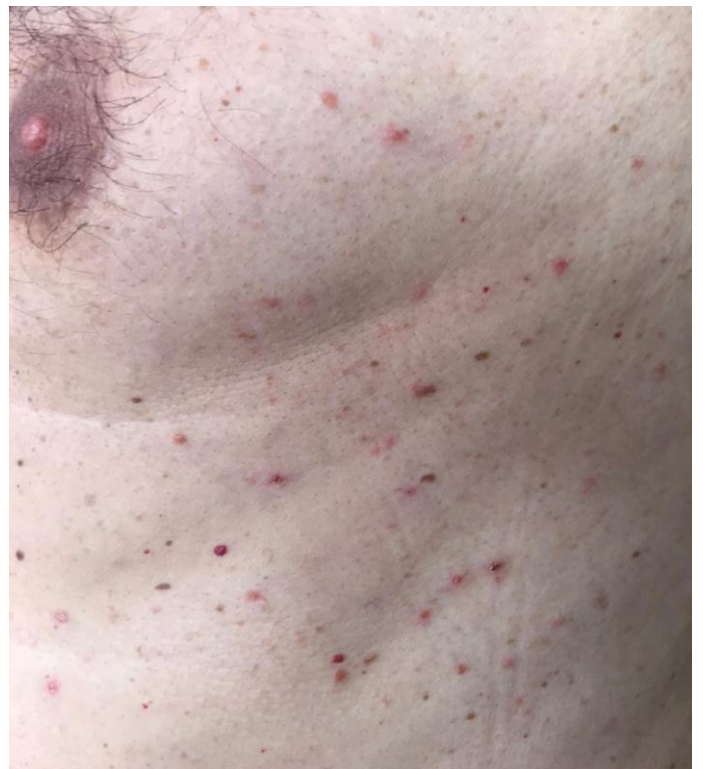

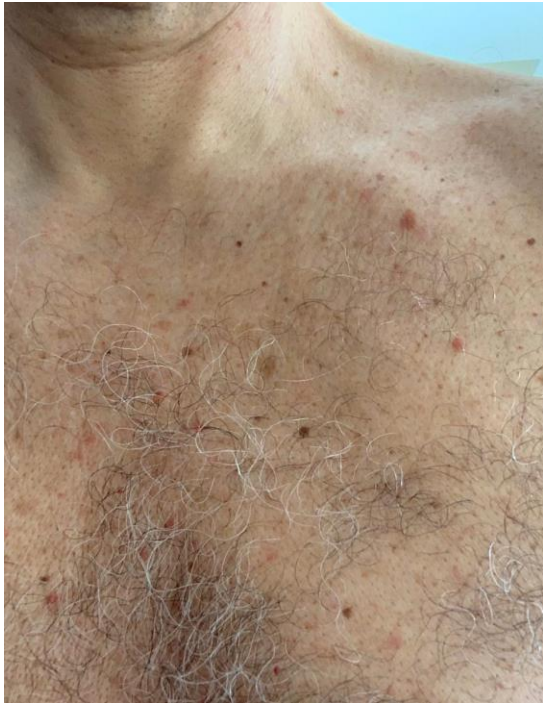

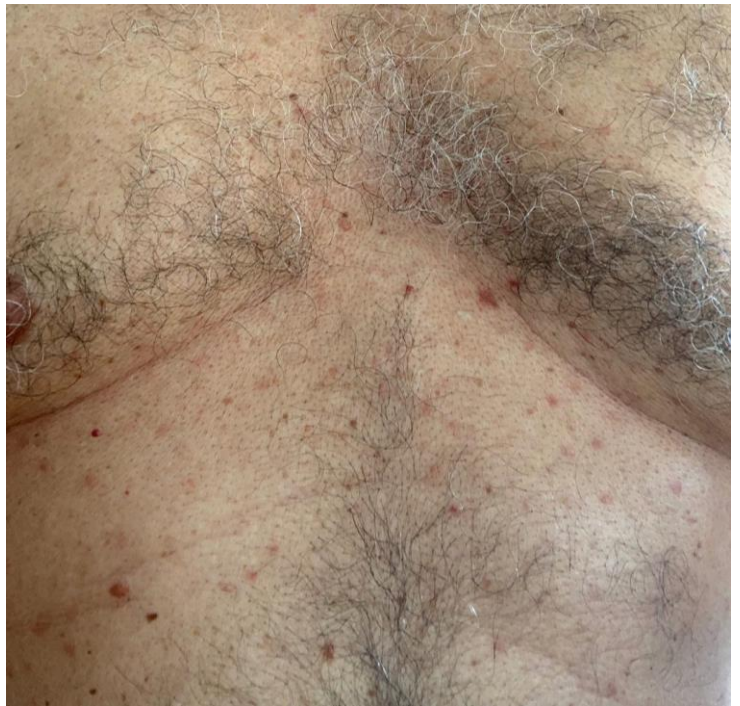

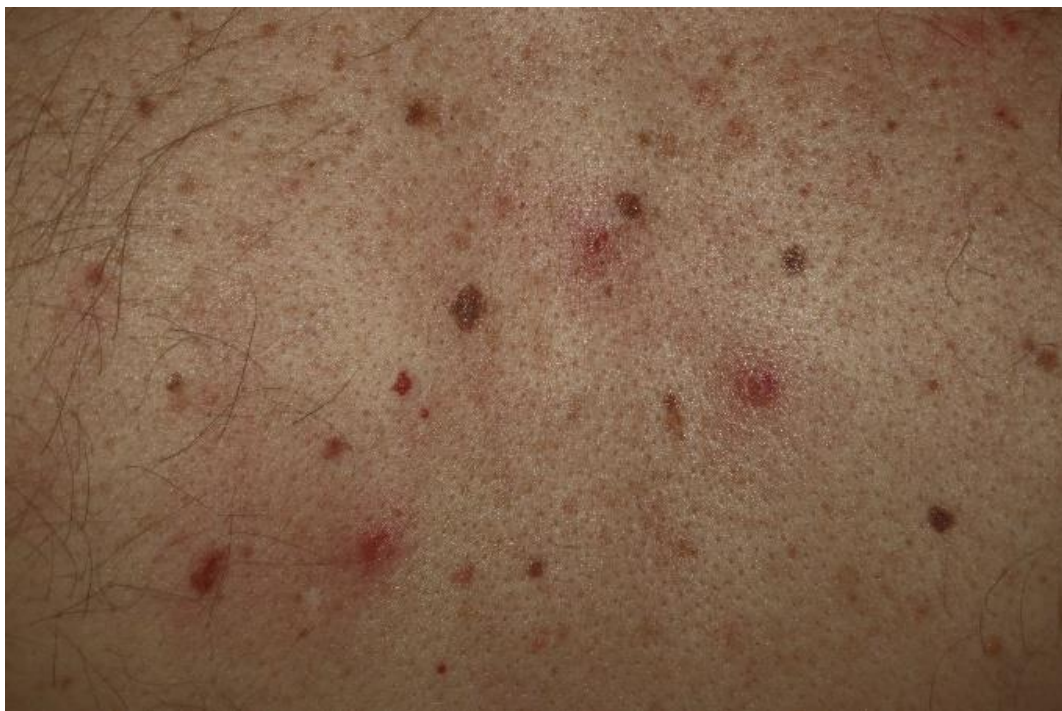

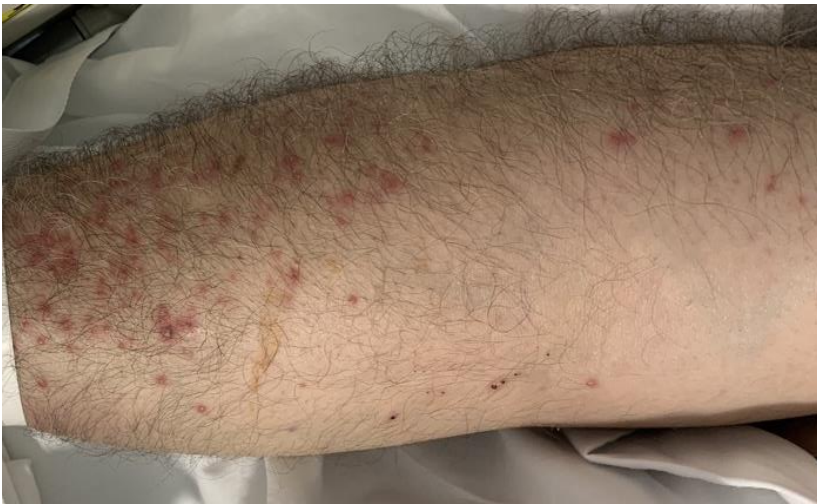

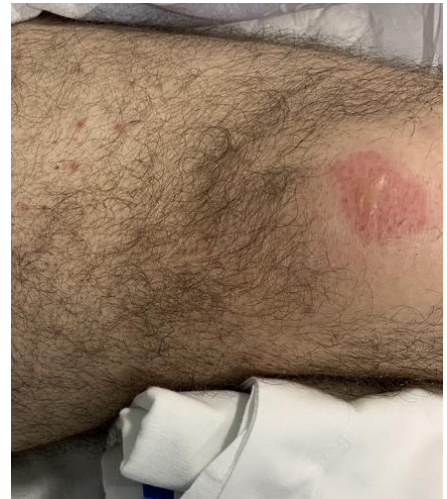

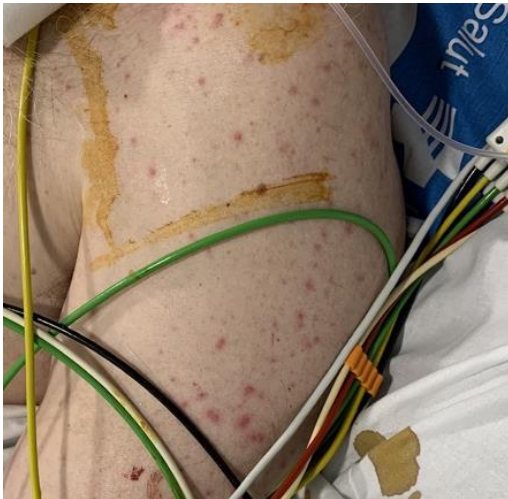

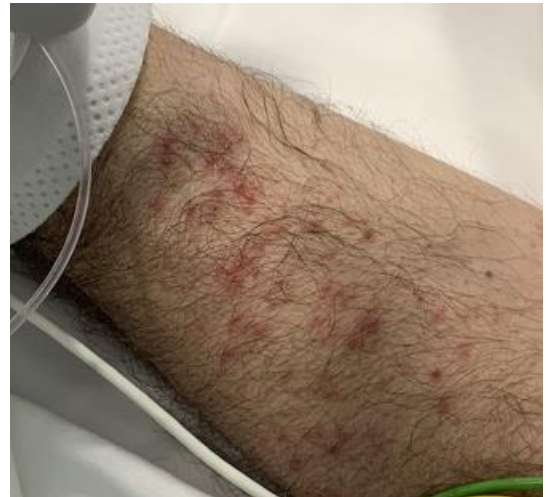

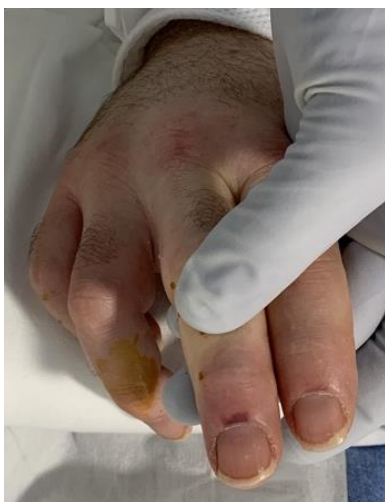

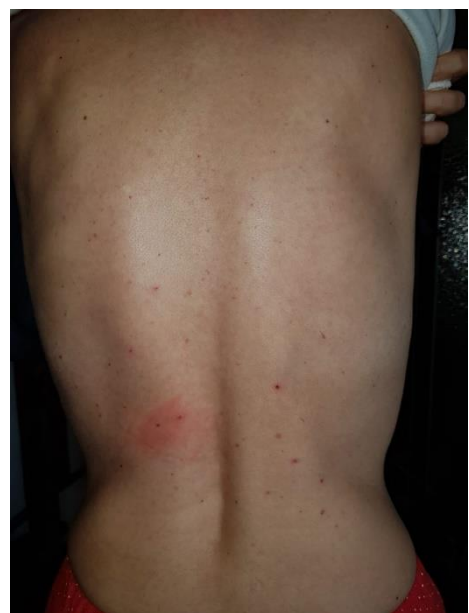

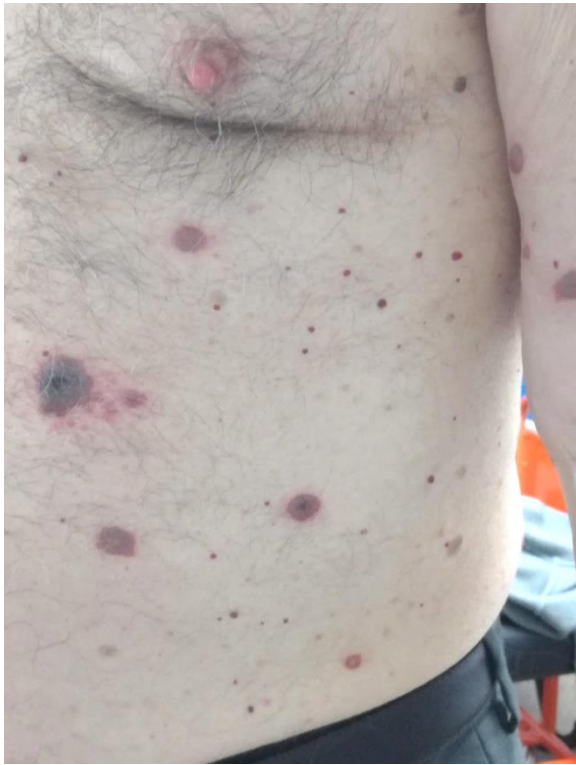

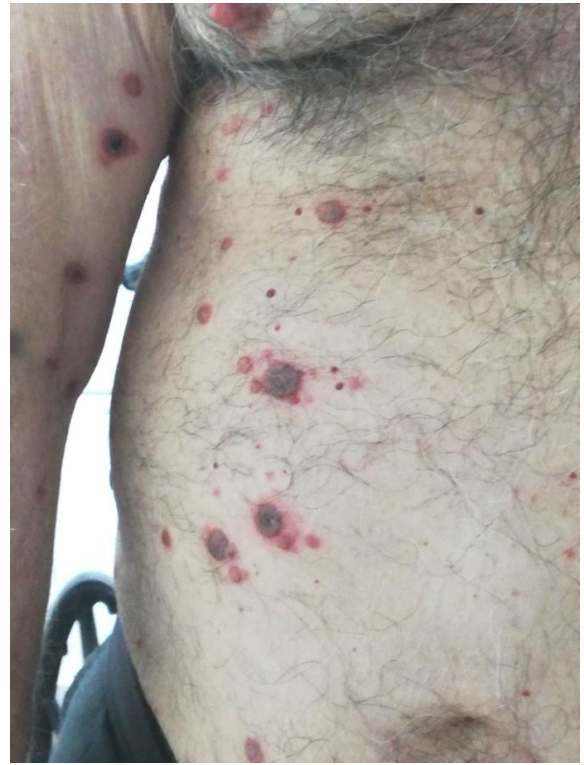

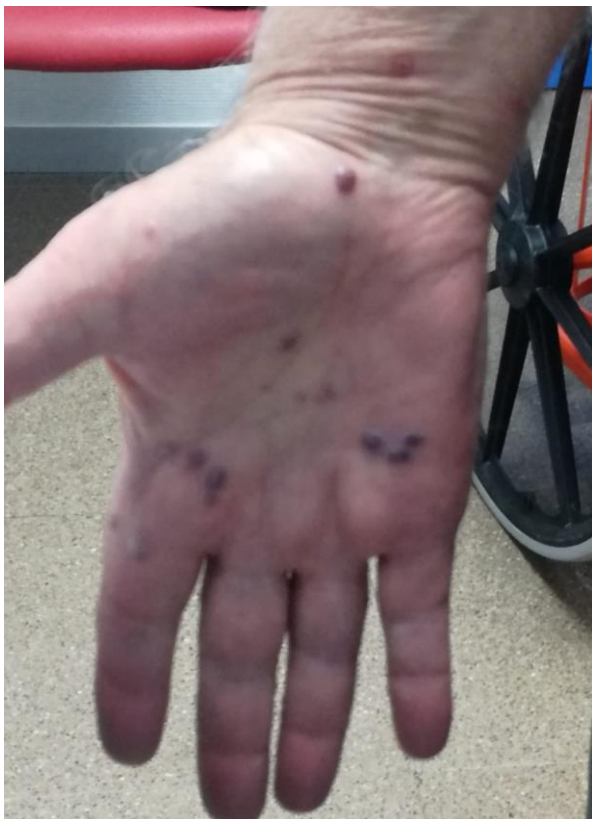

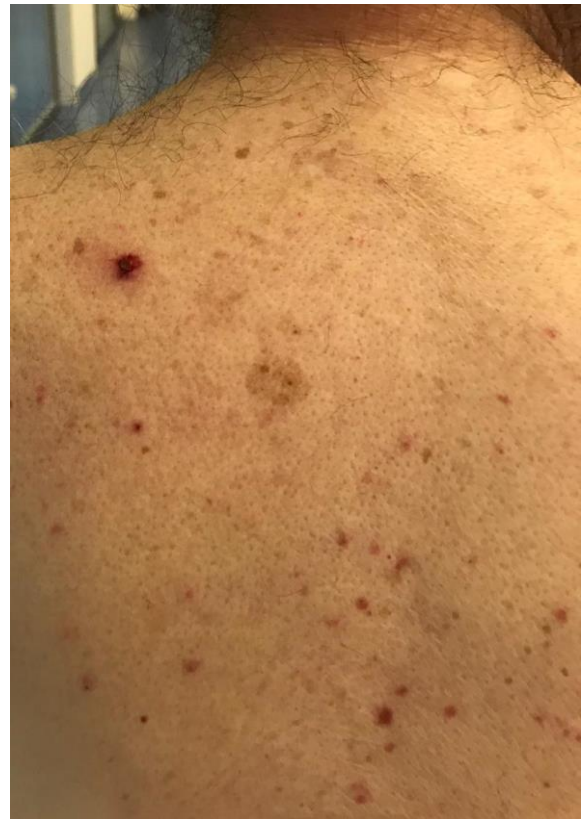

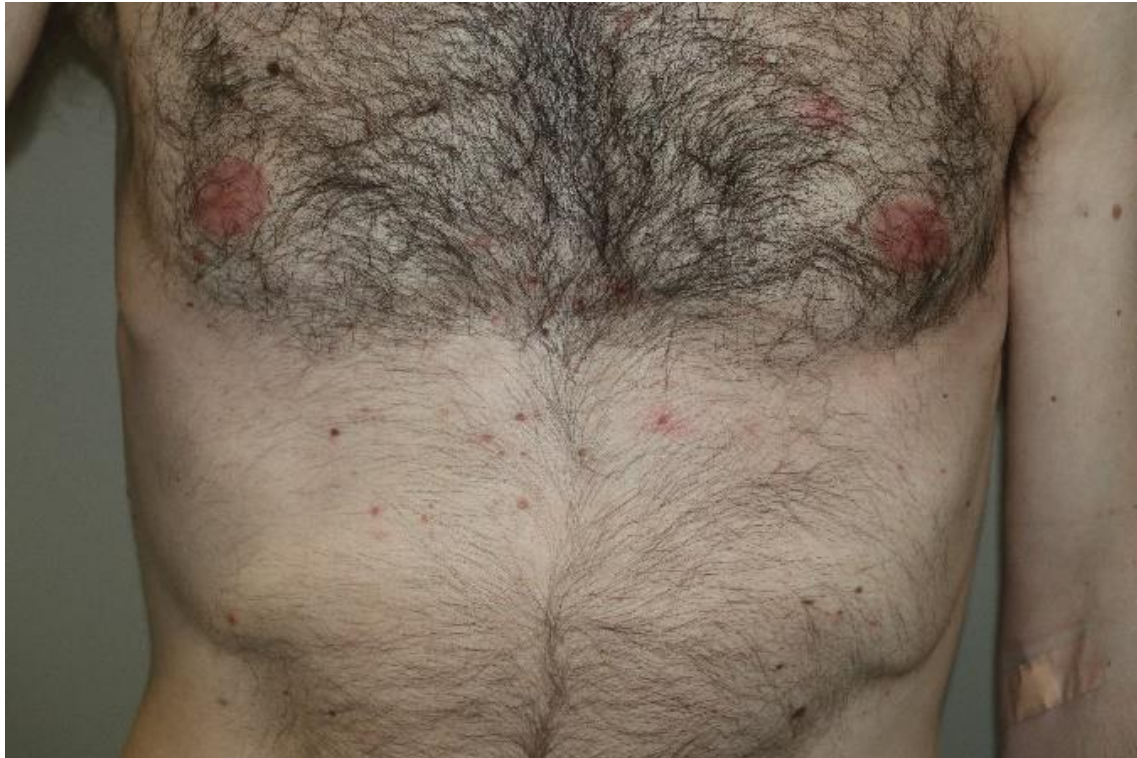

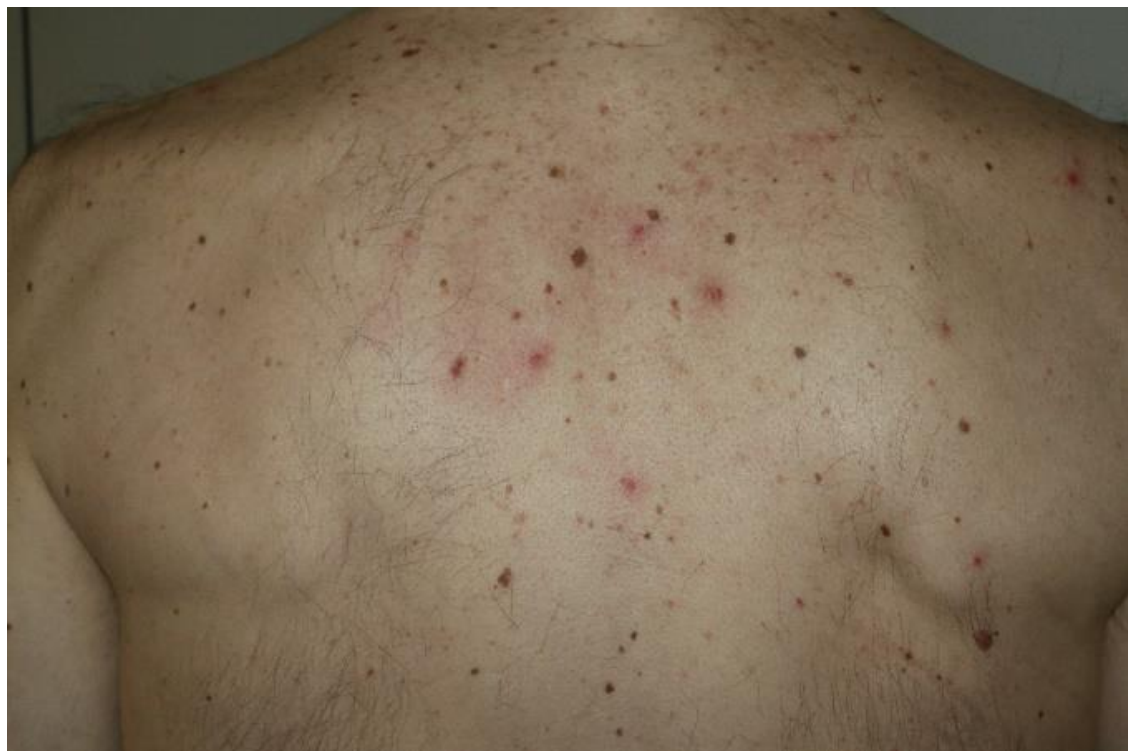

Vesicular Eruption – Suspected cases





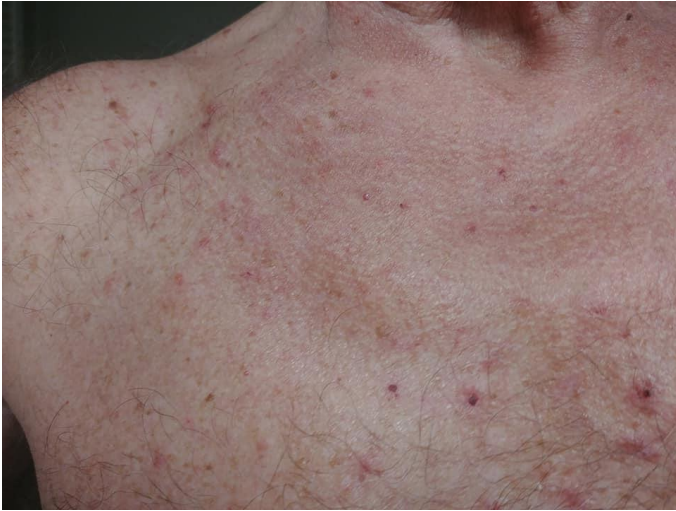

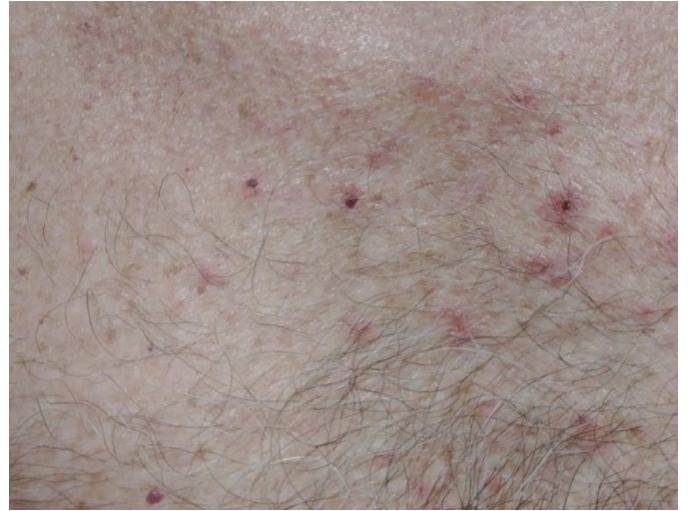

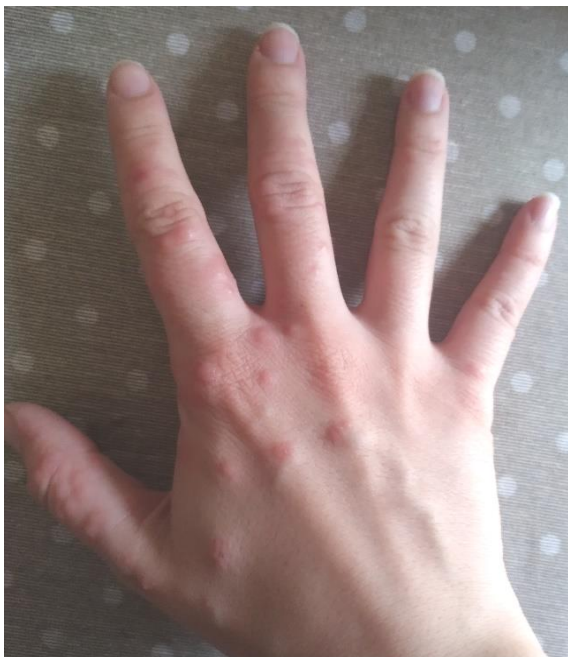

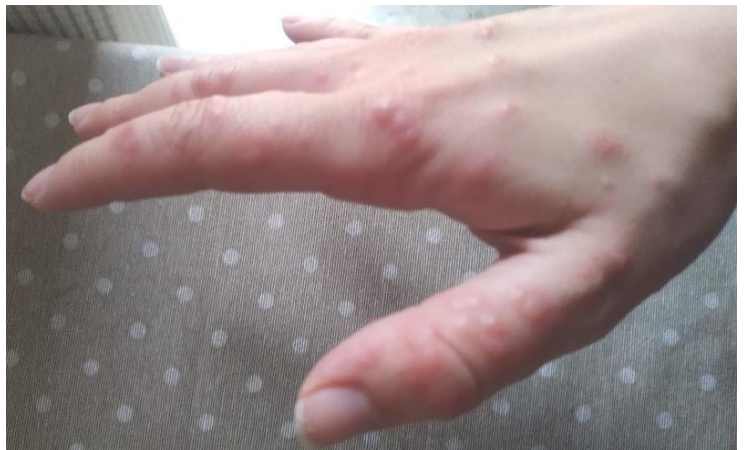

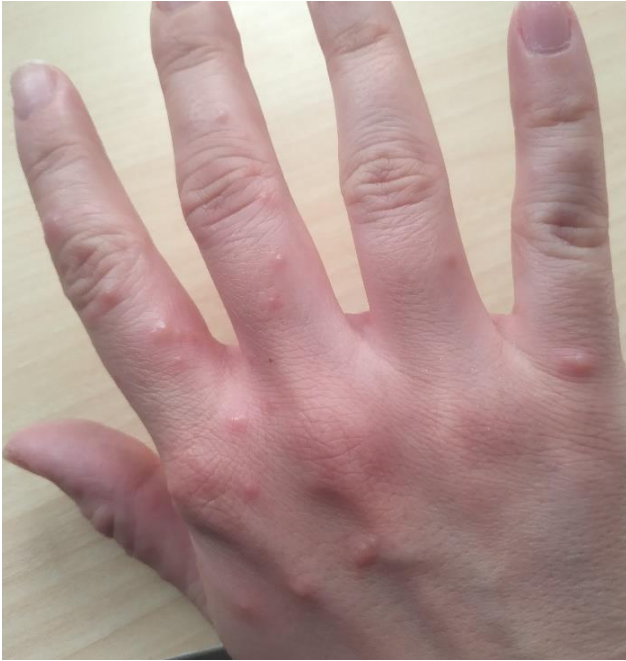

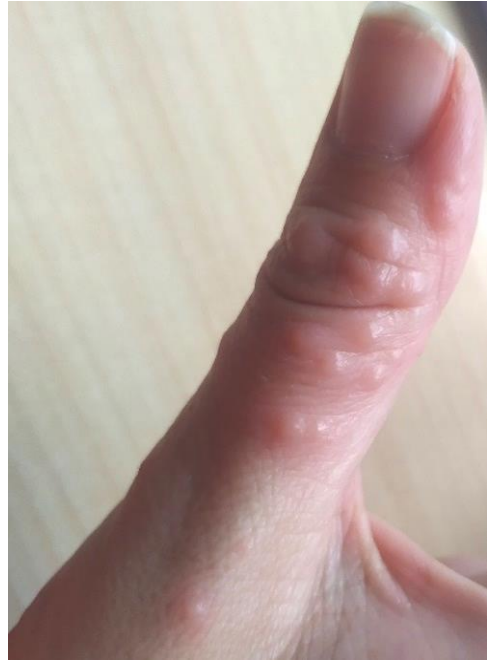

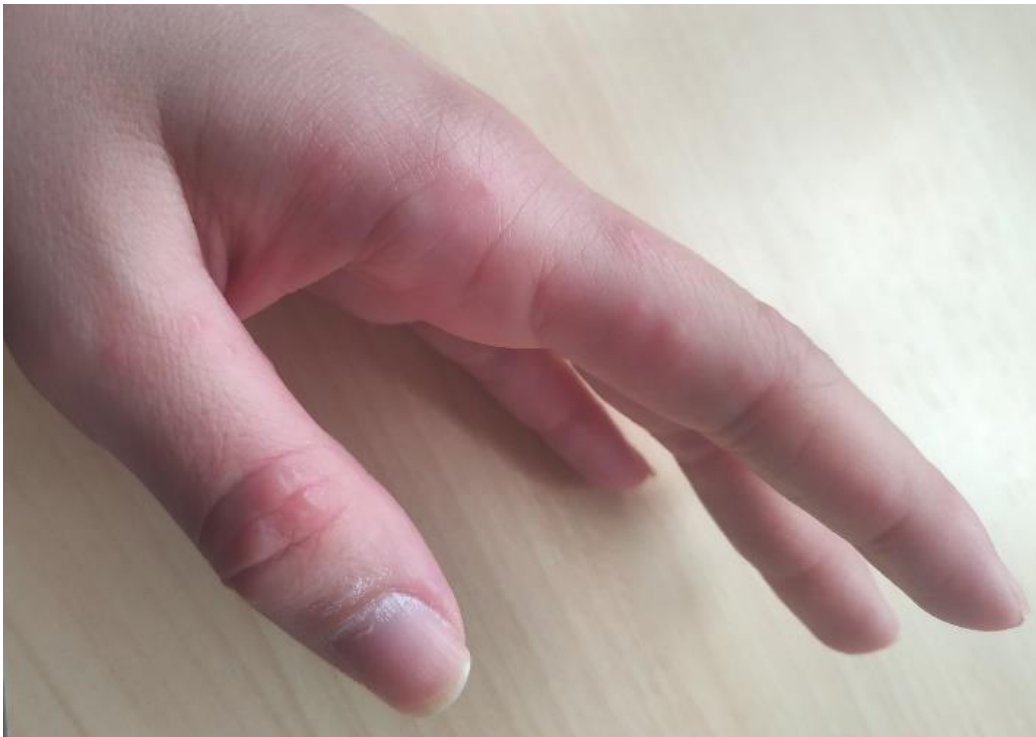

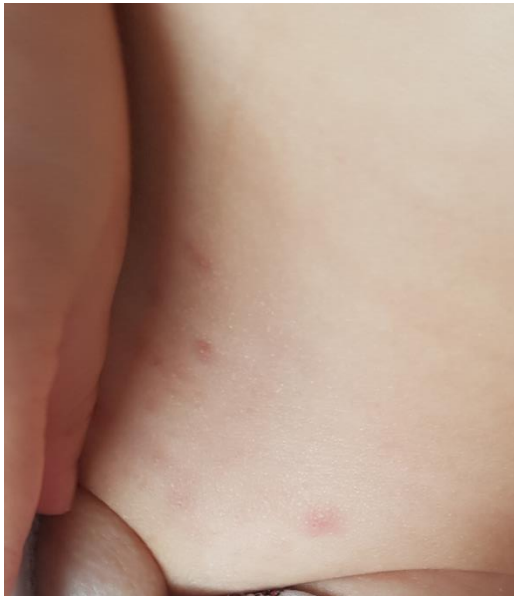

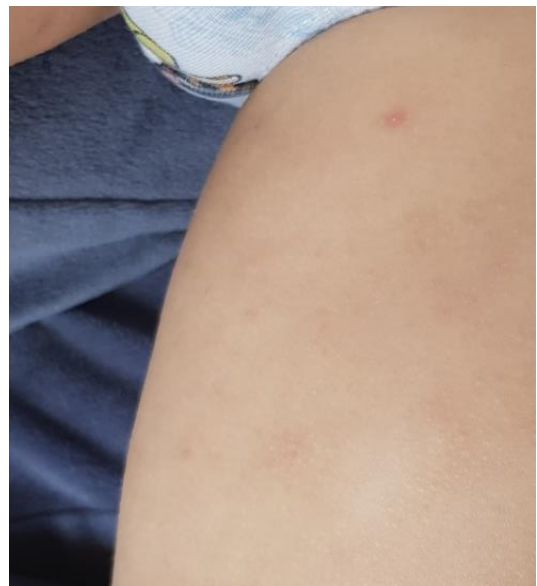

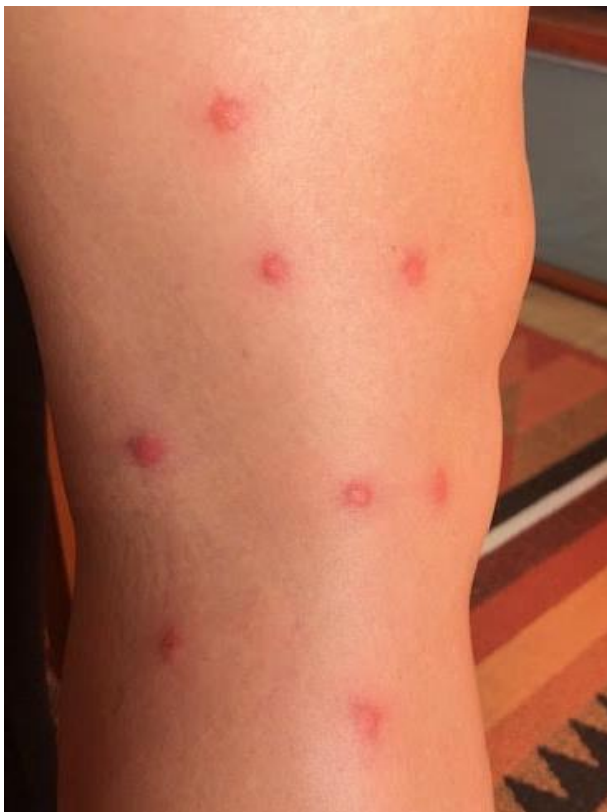

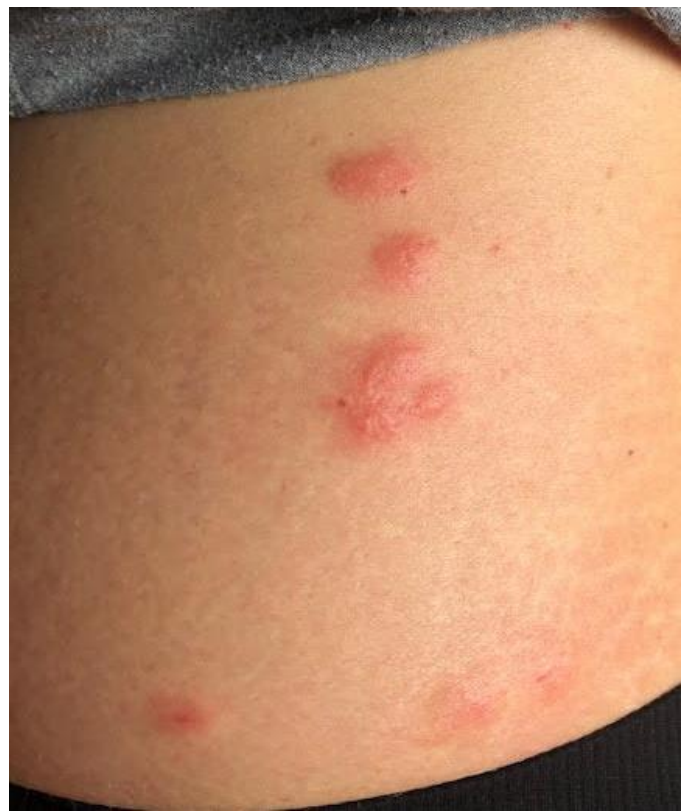

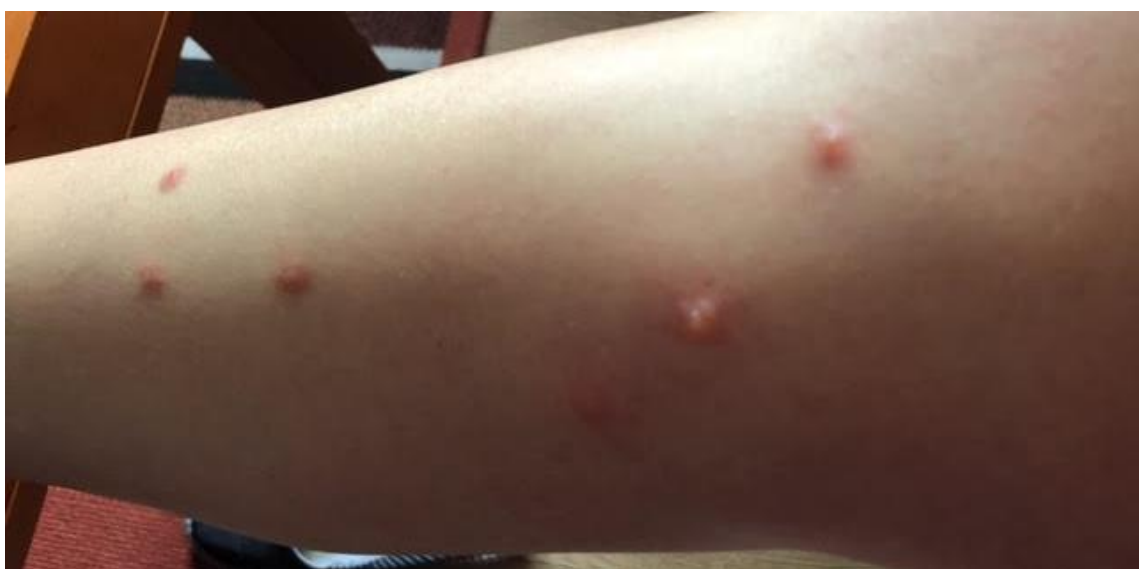

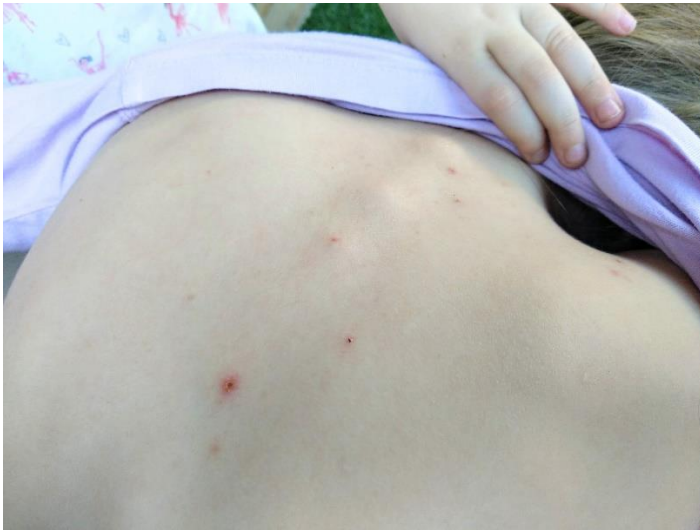

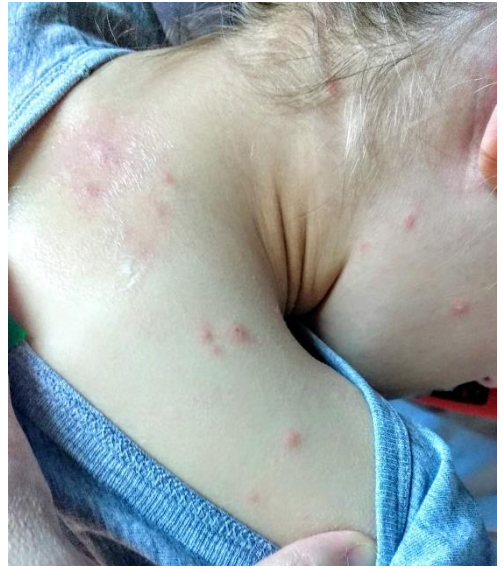

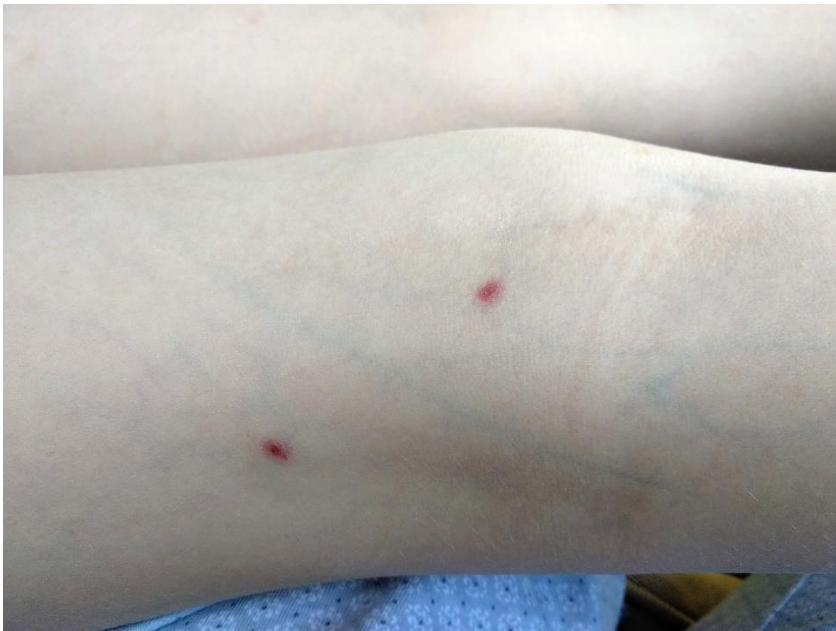

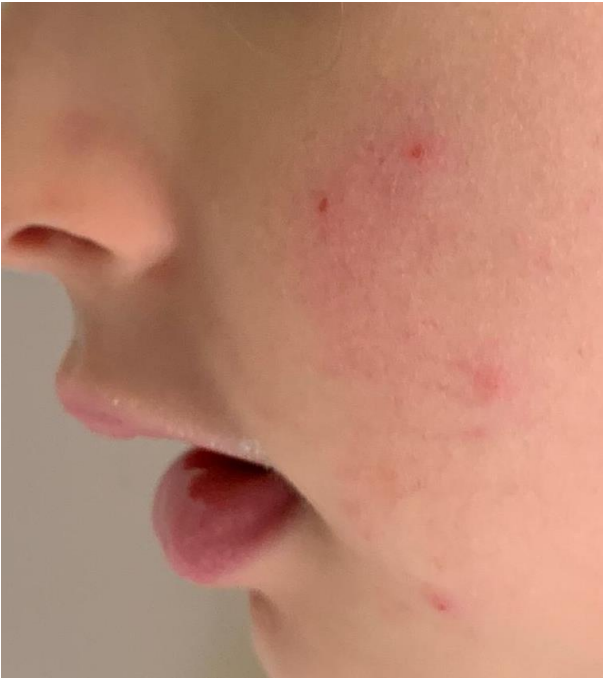

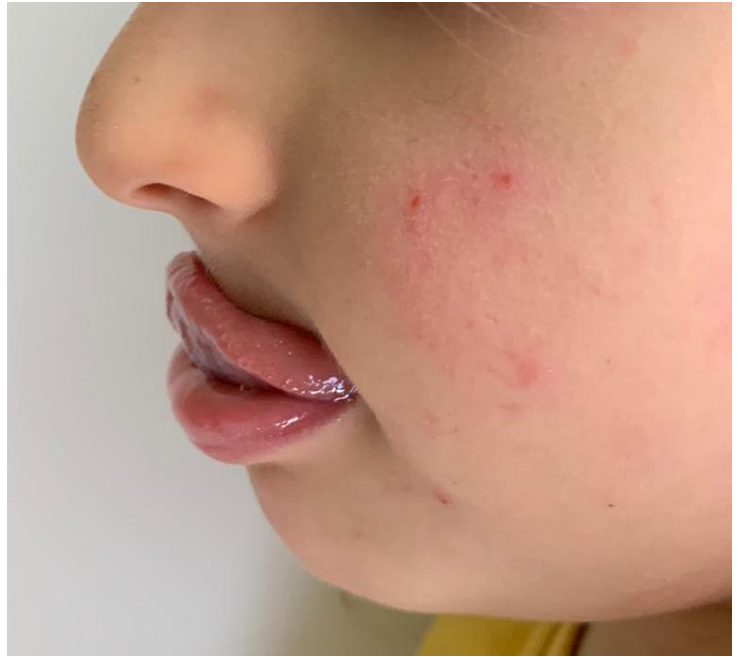

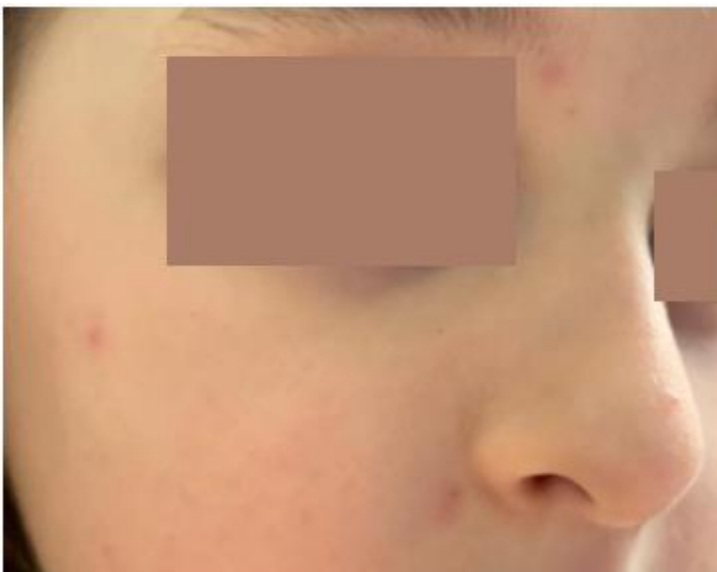

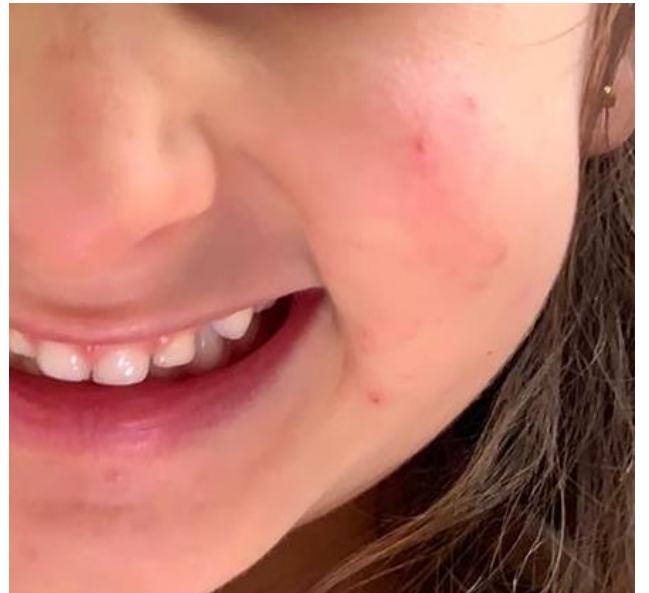

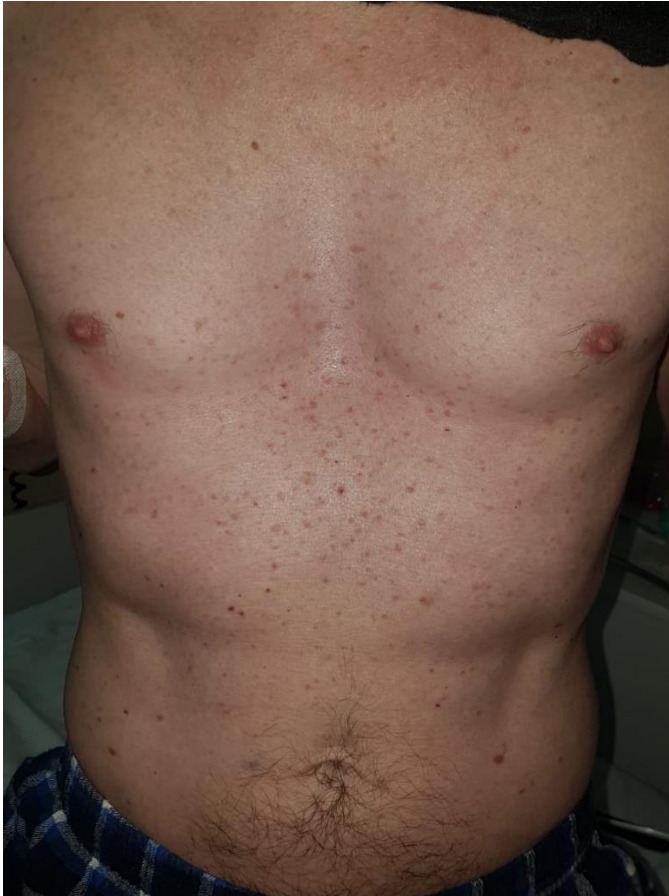

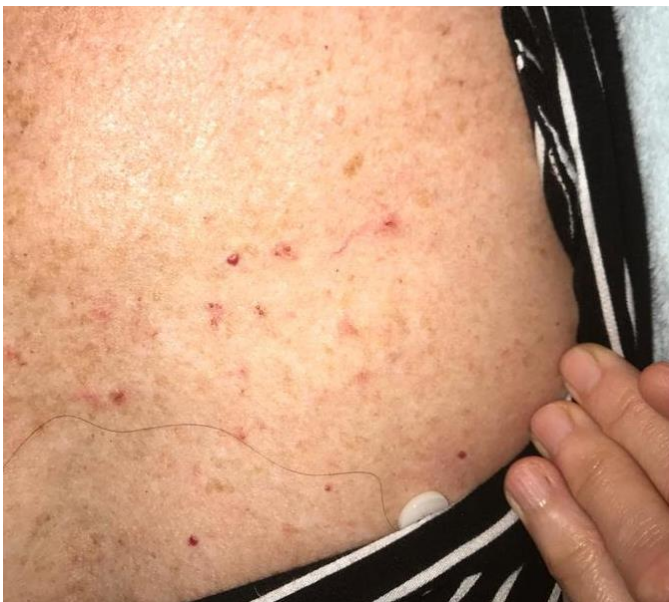

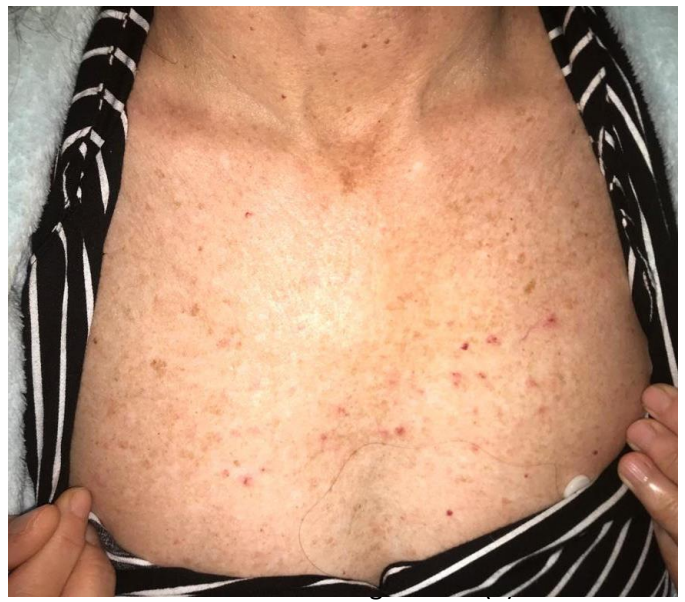

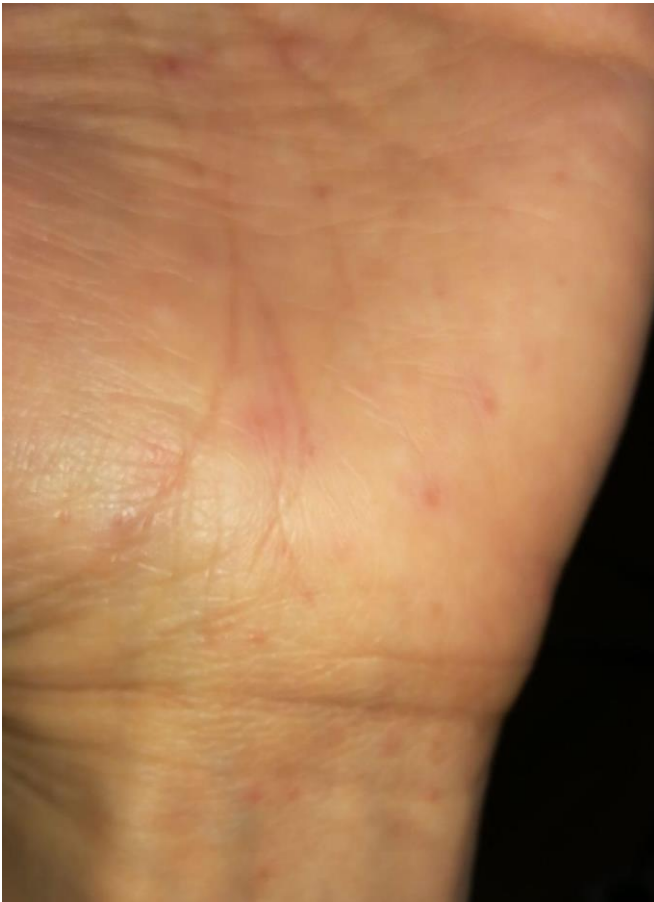

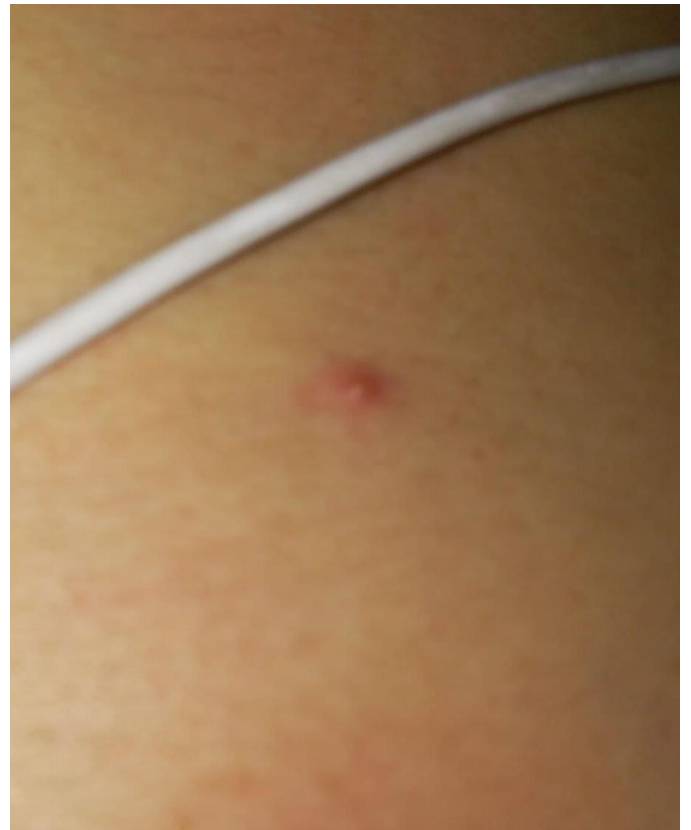

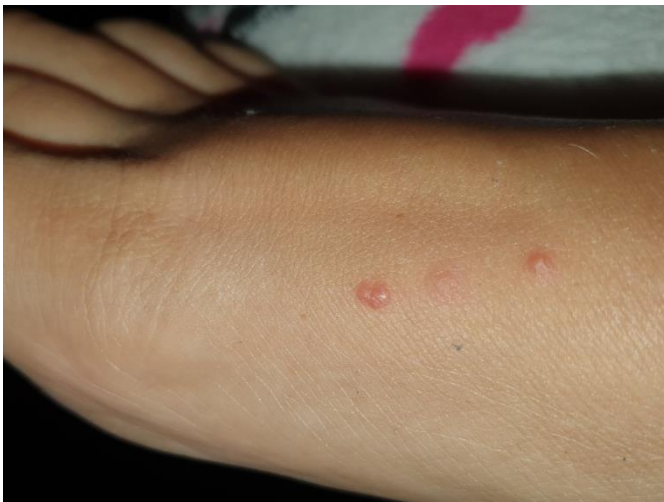

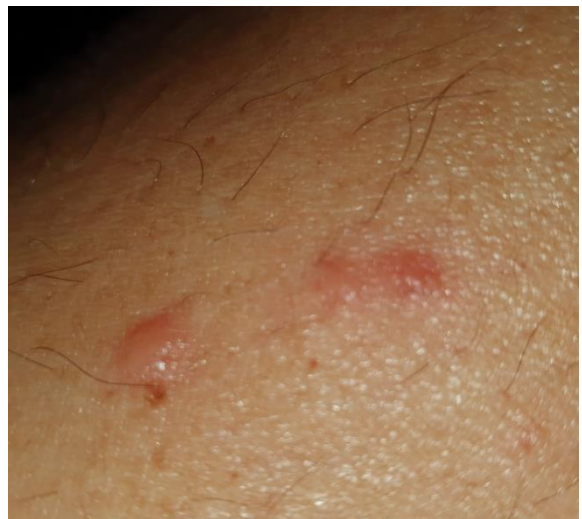

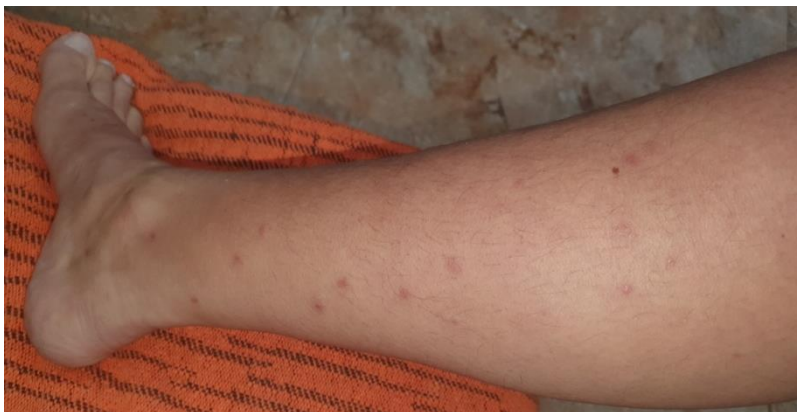

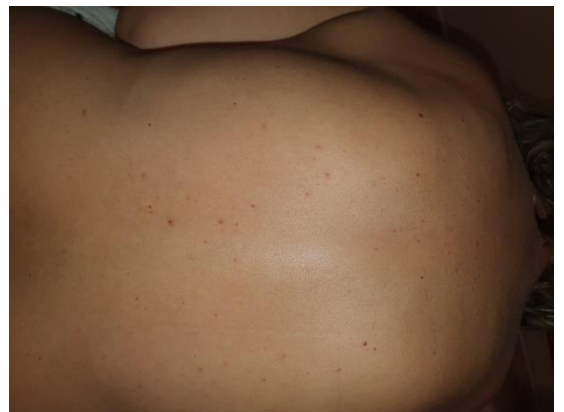

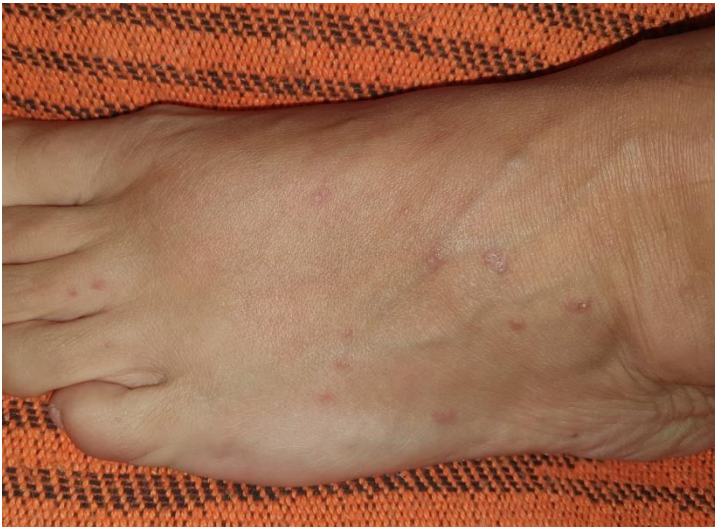

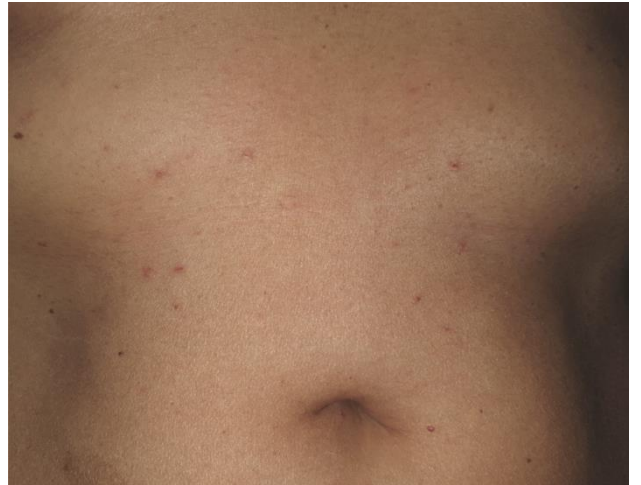

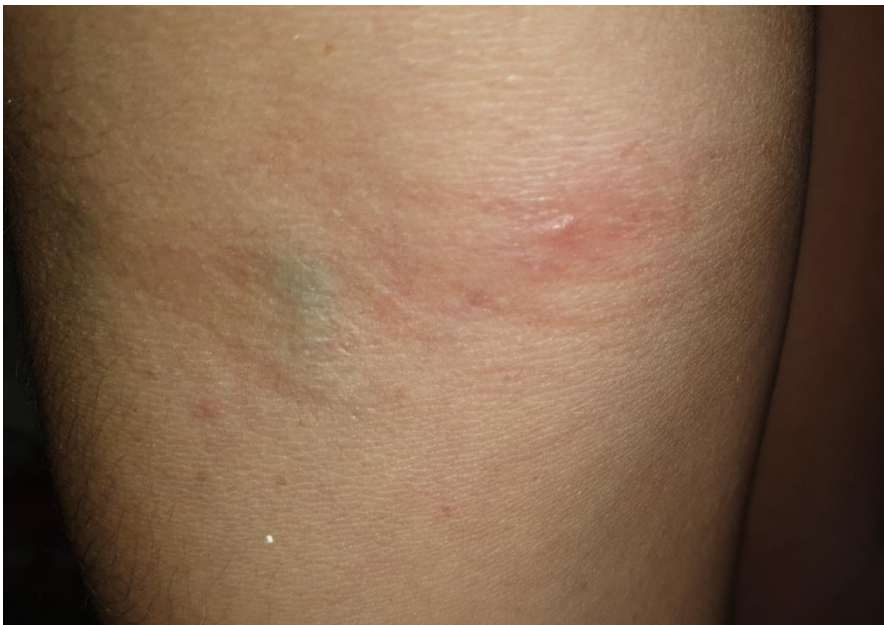

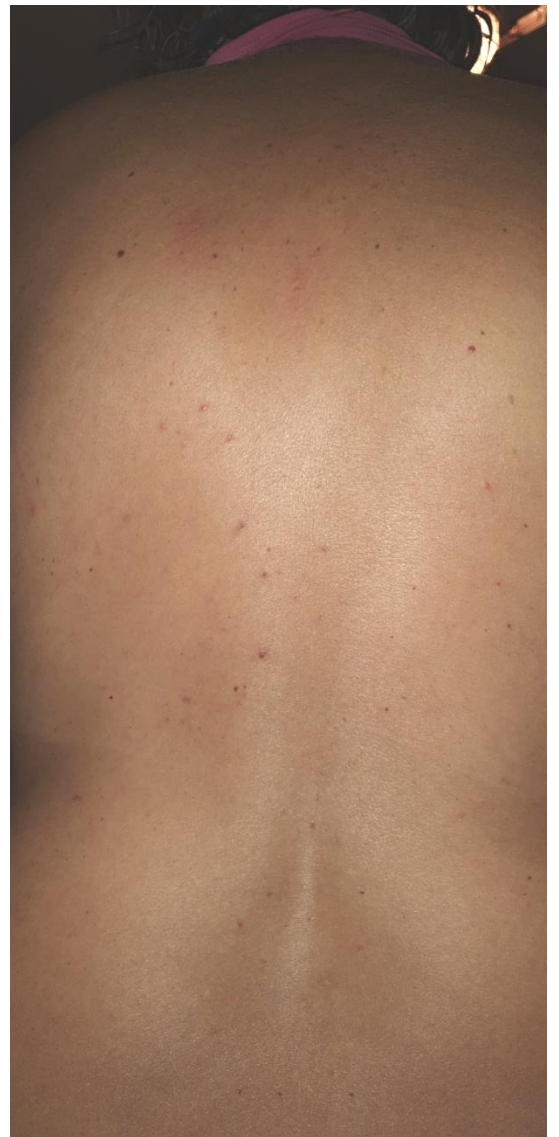

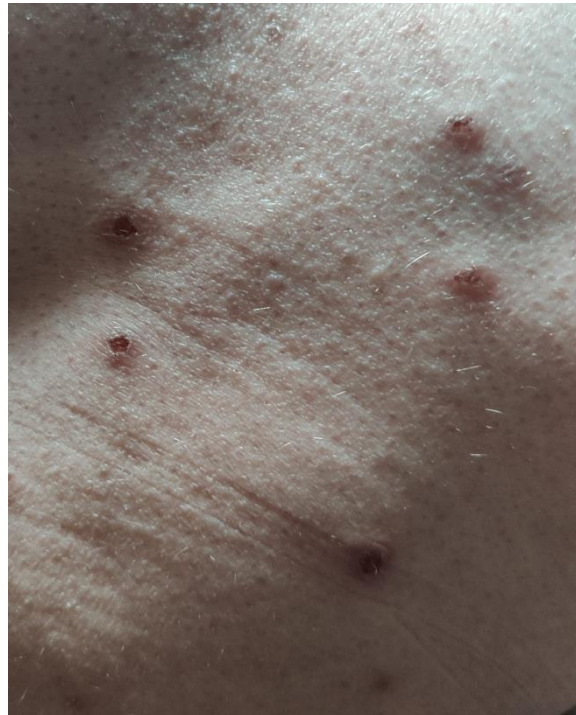

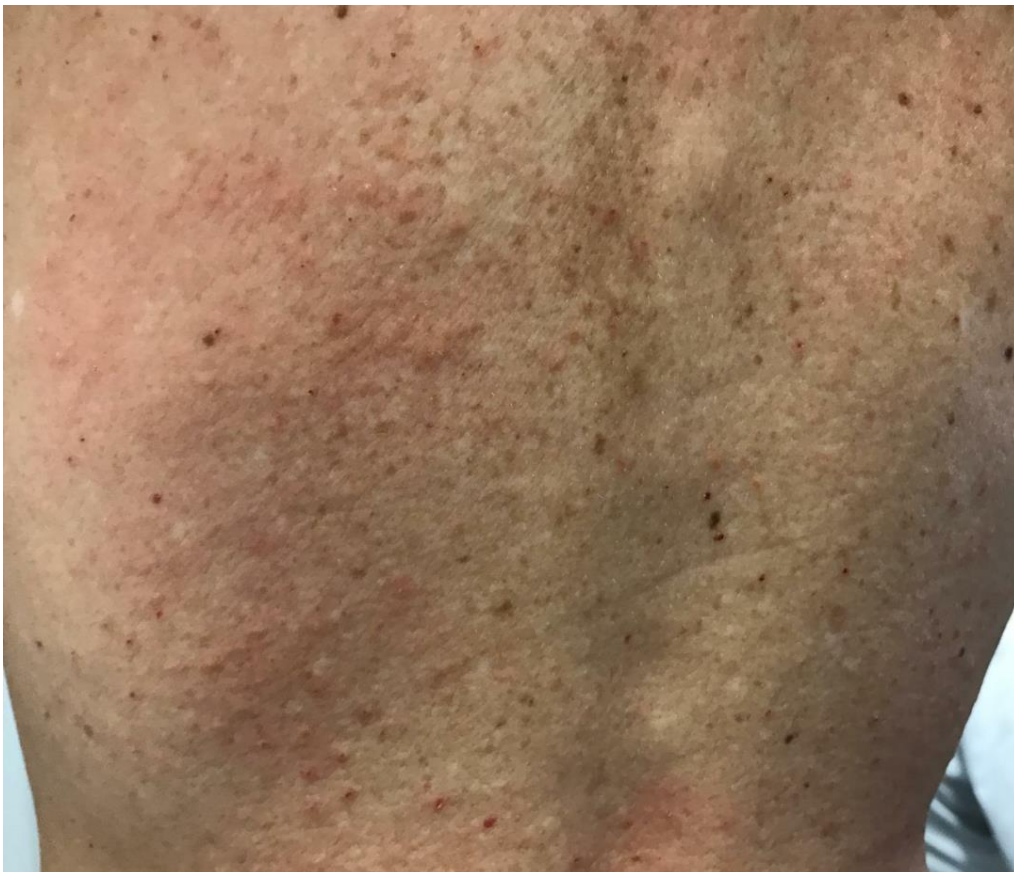

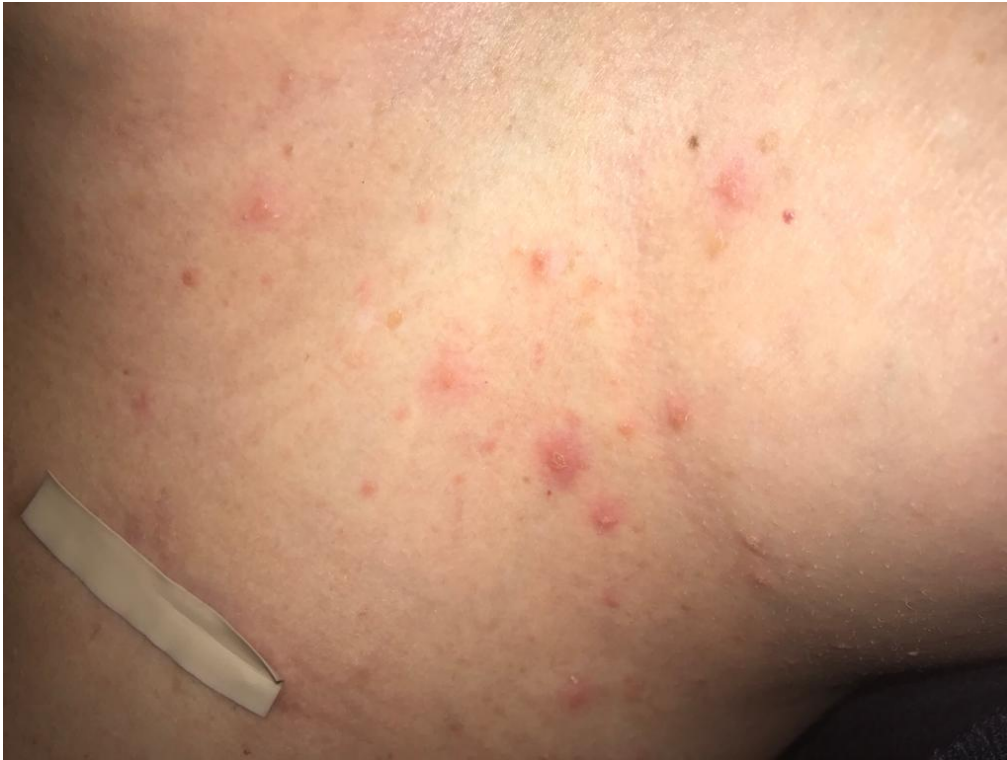

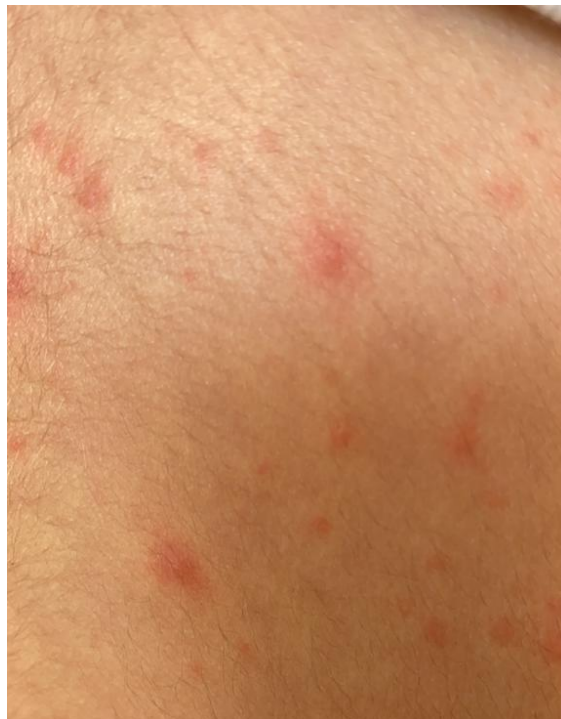

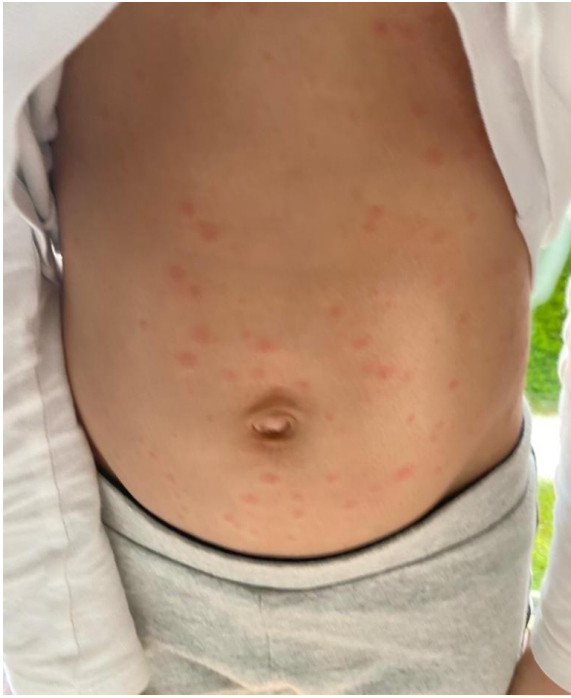

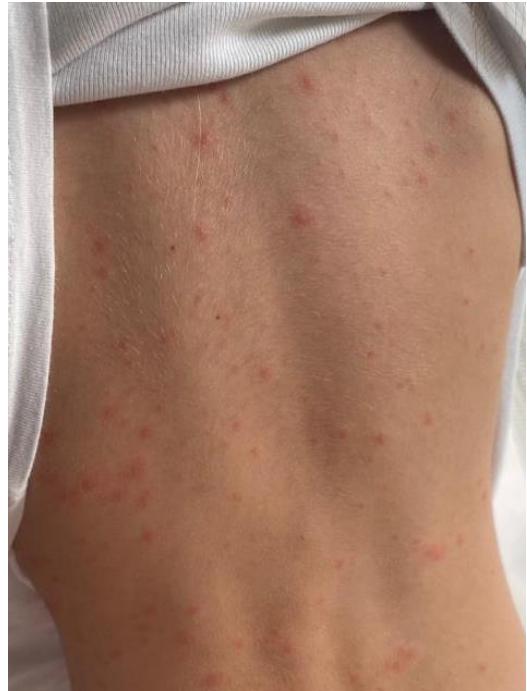

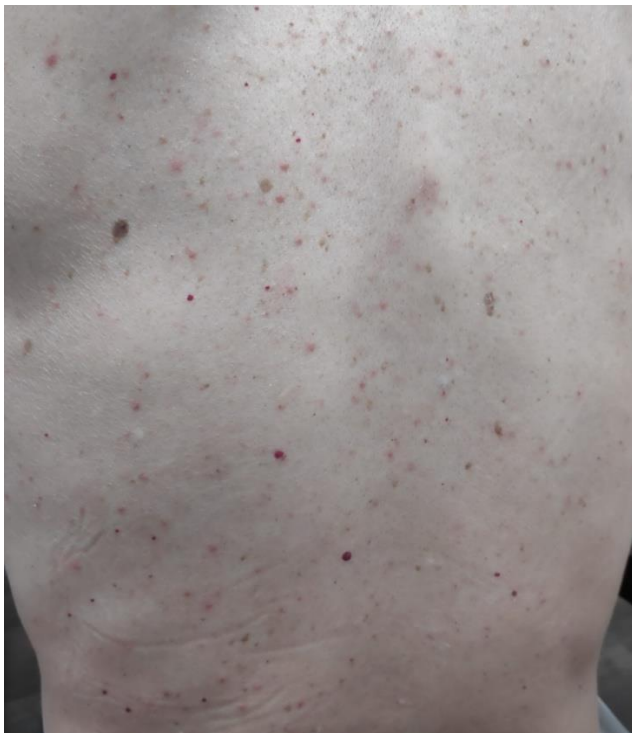

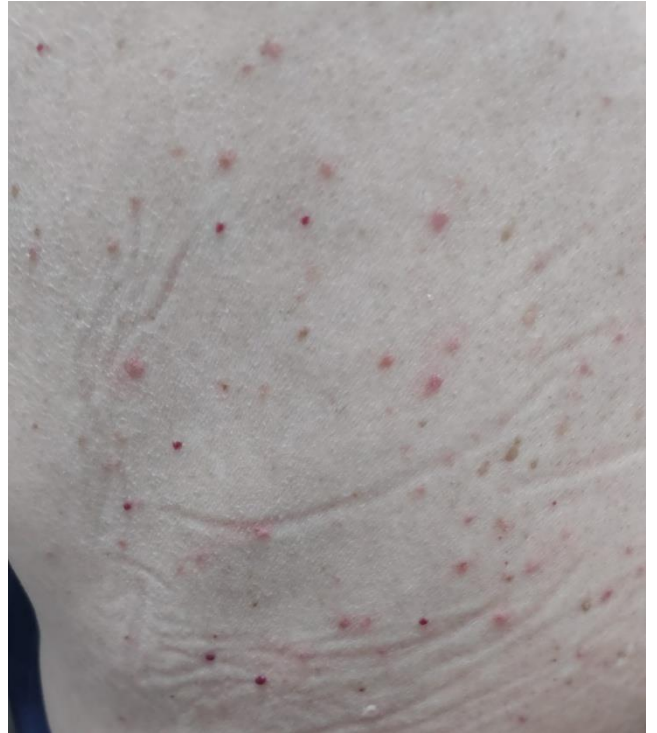

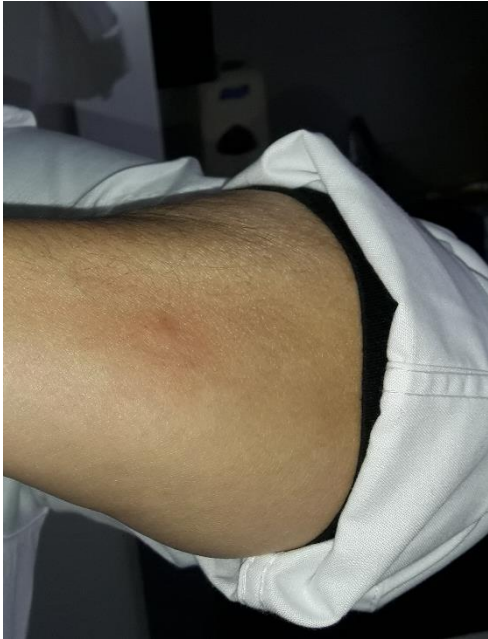

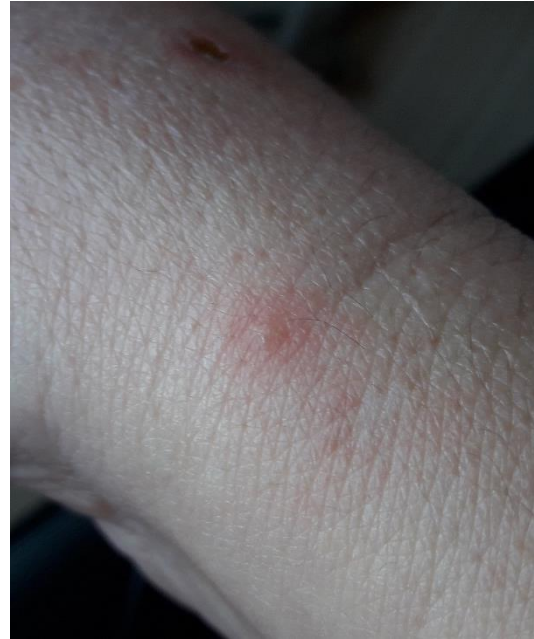

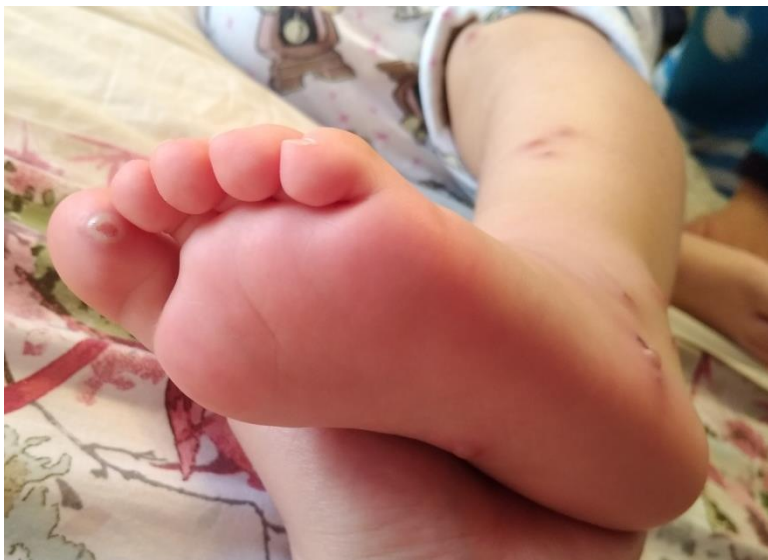

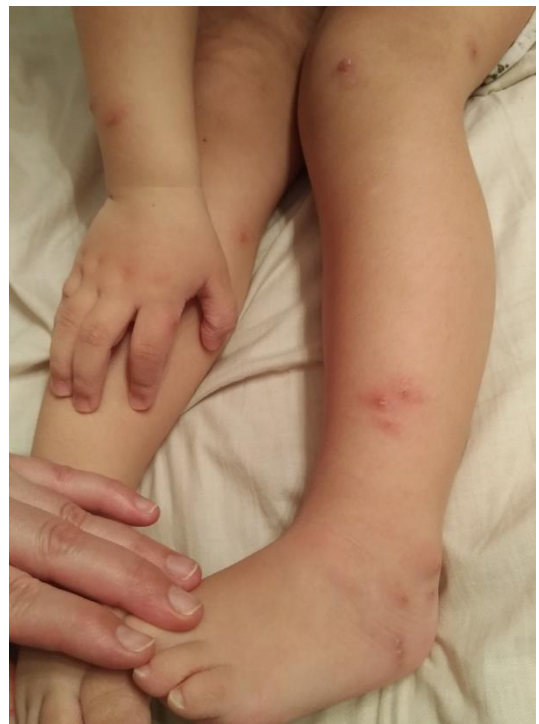

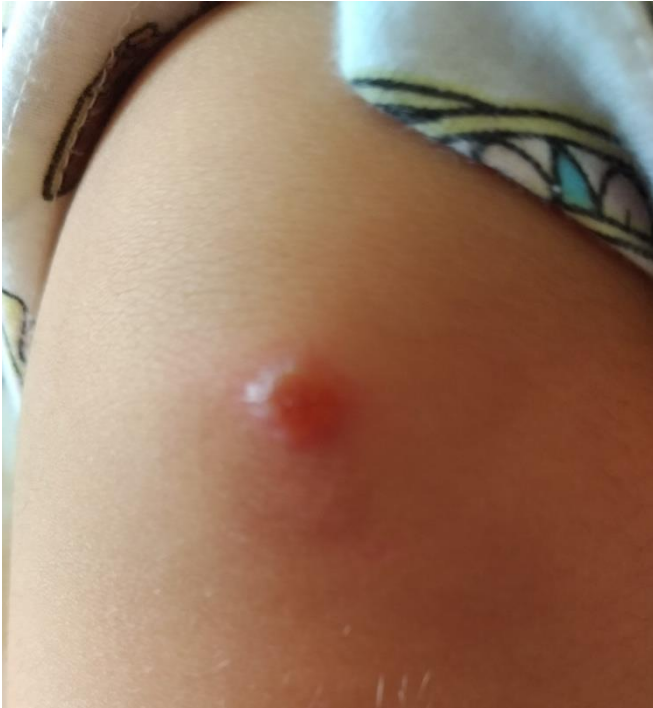

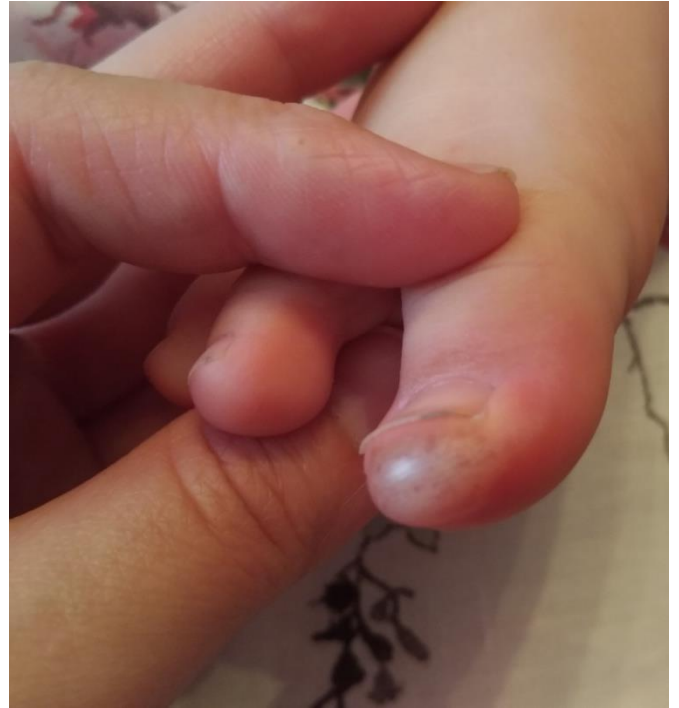

Urticarial Eruption – Confirmed cases



















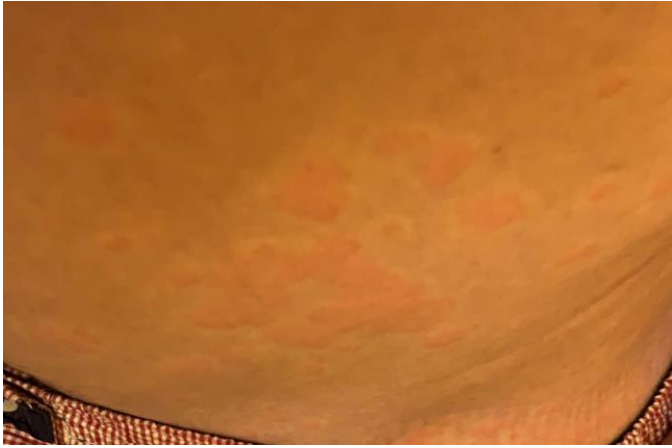

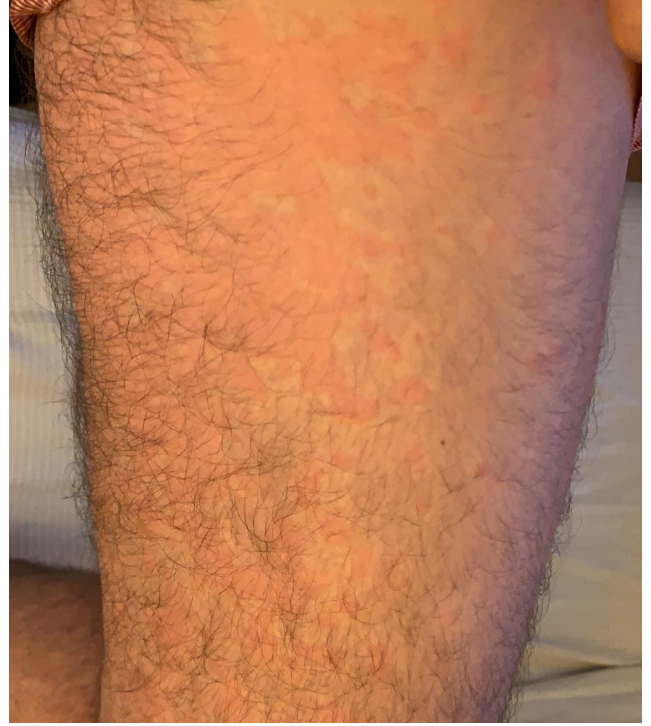

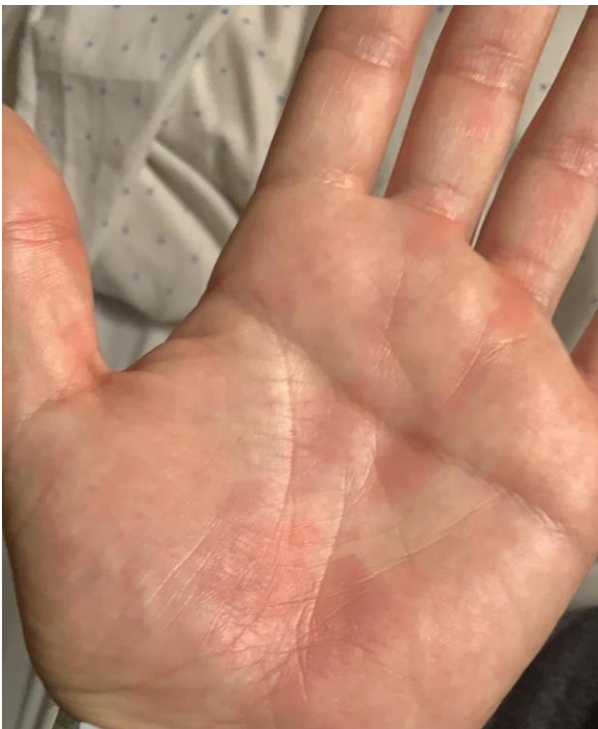

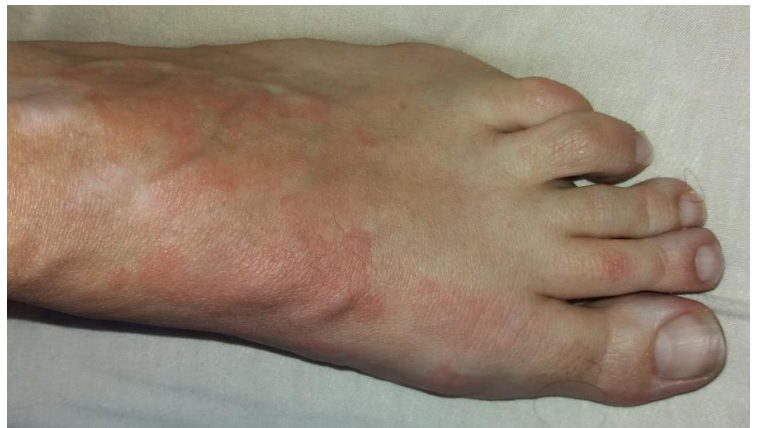

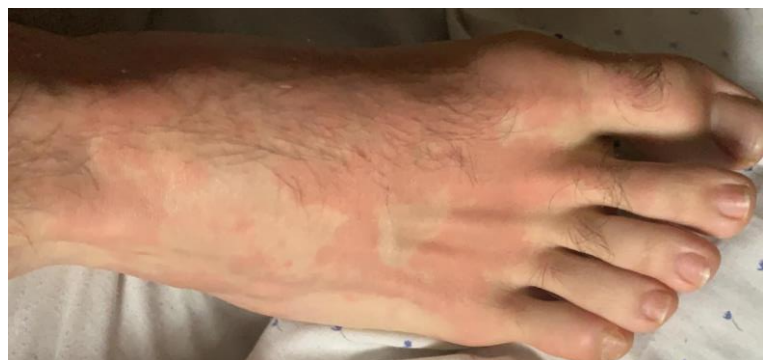

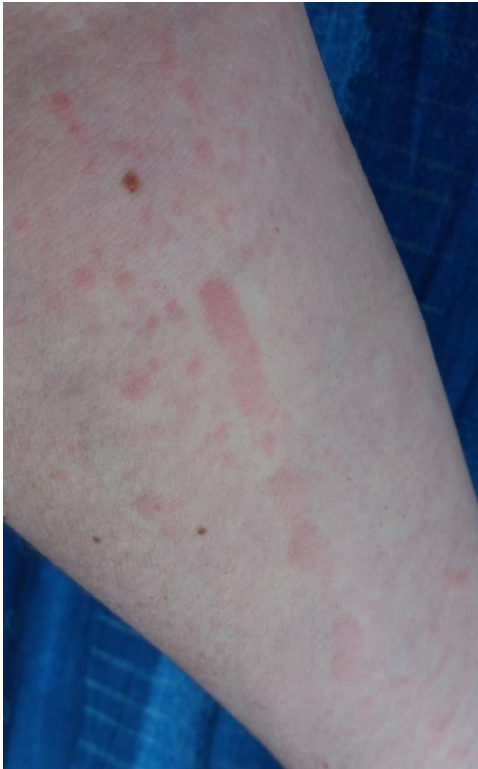

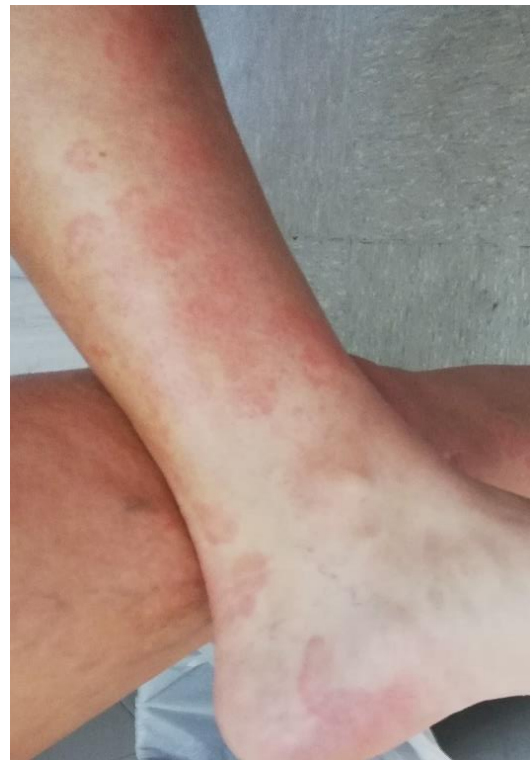

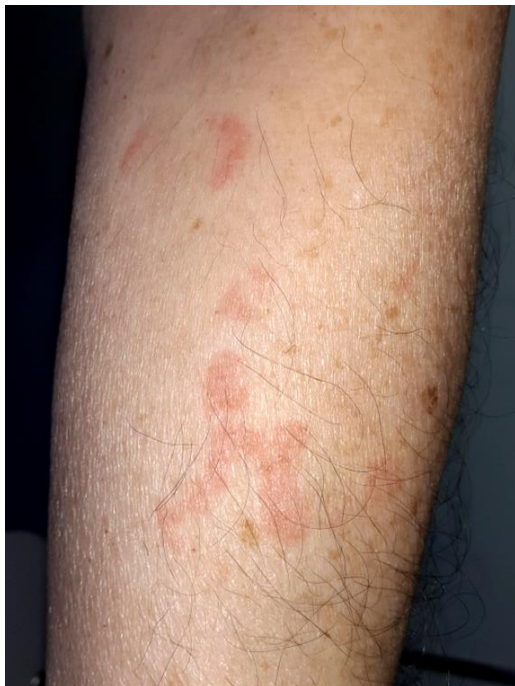

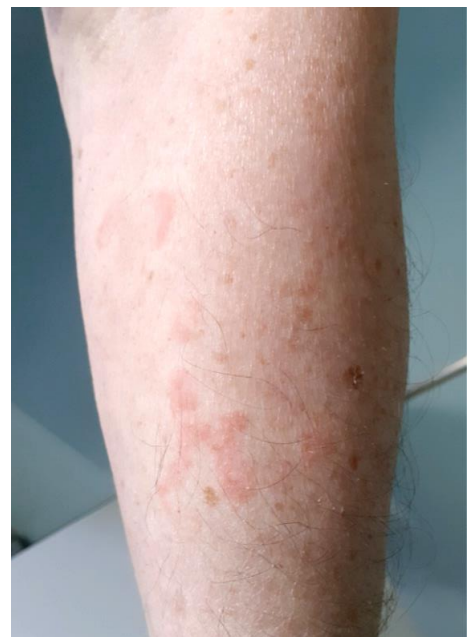

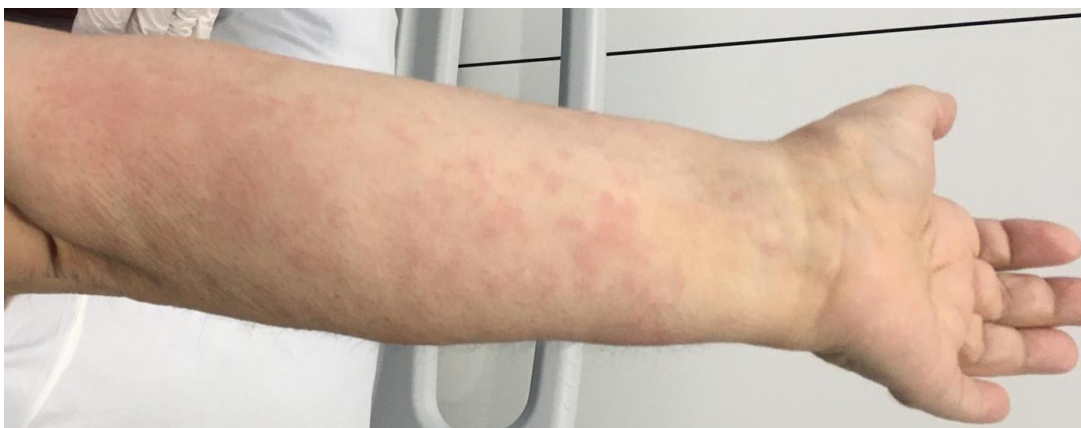

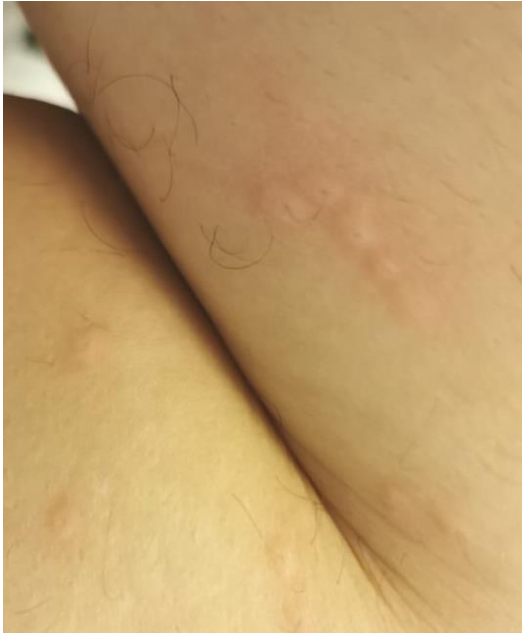

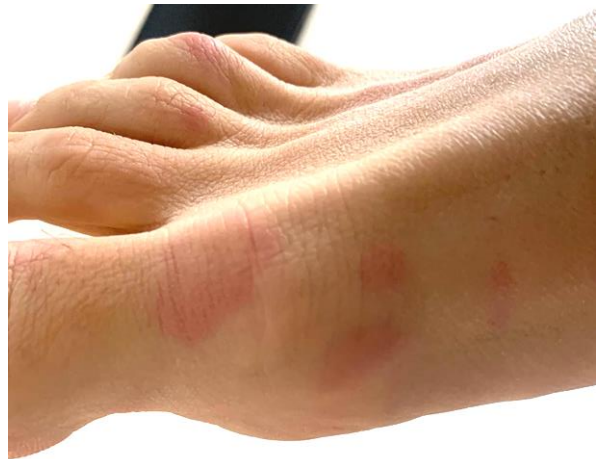

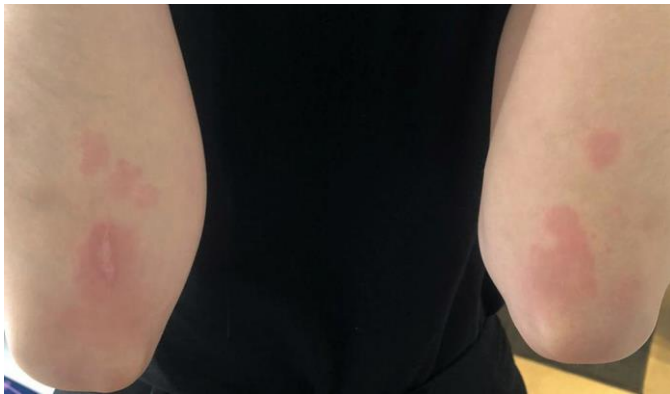

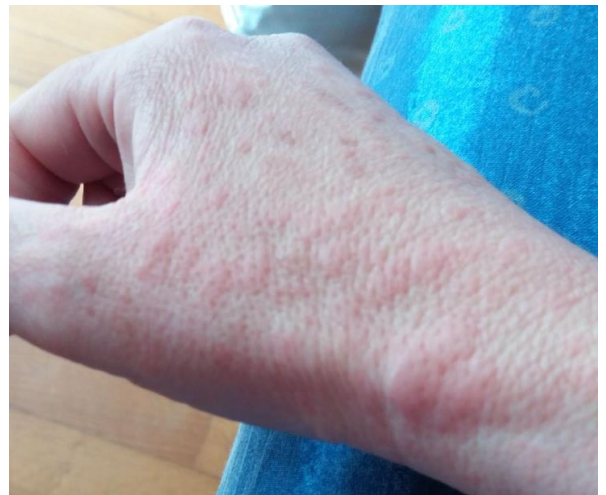

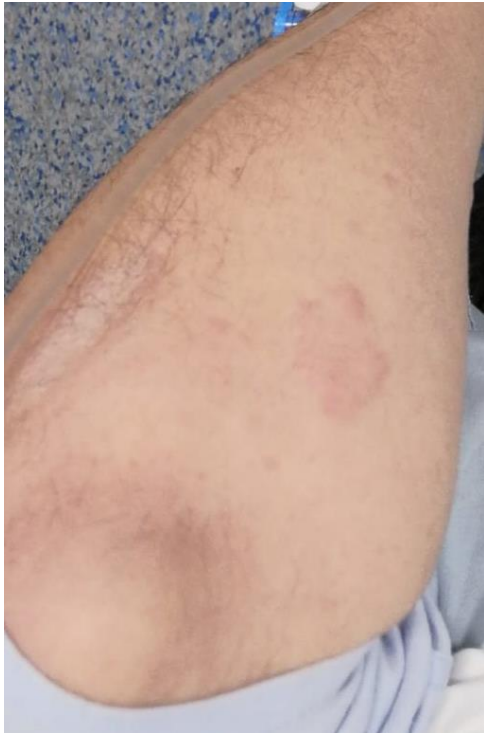

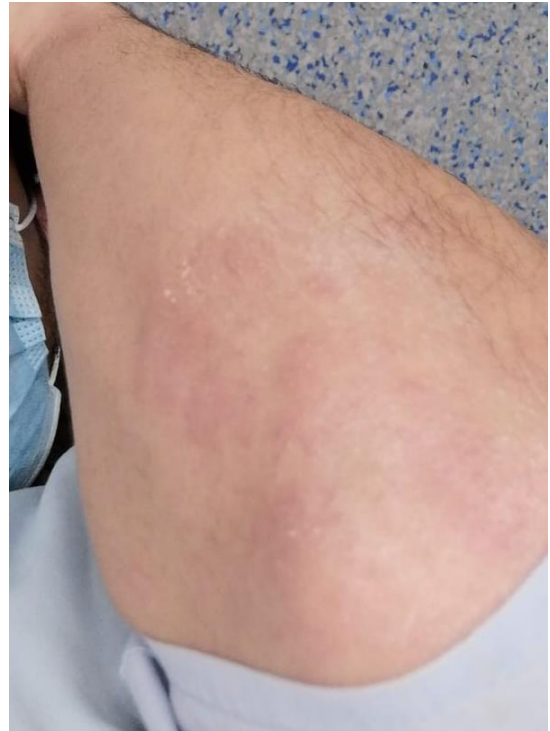

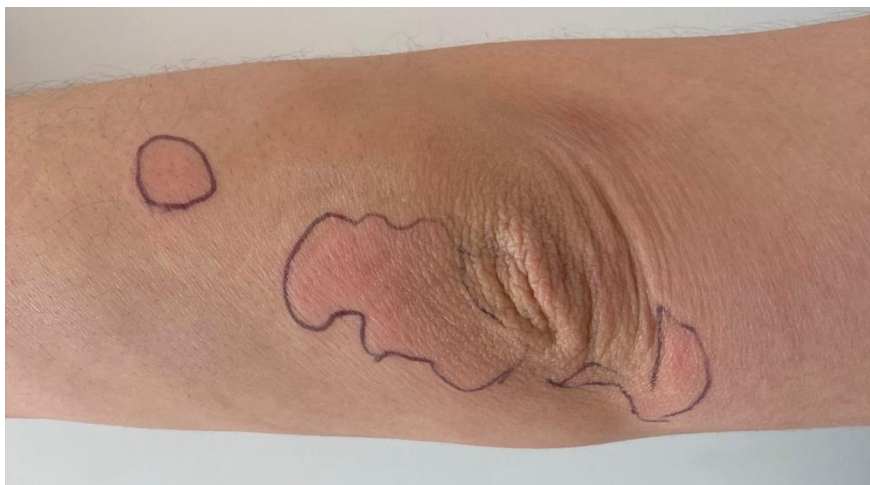

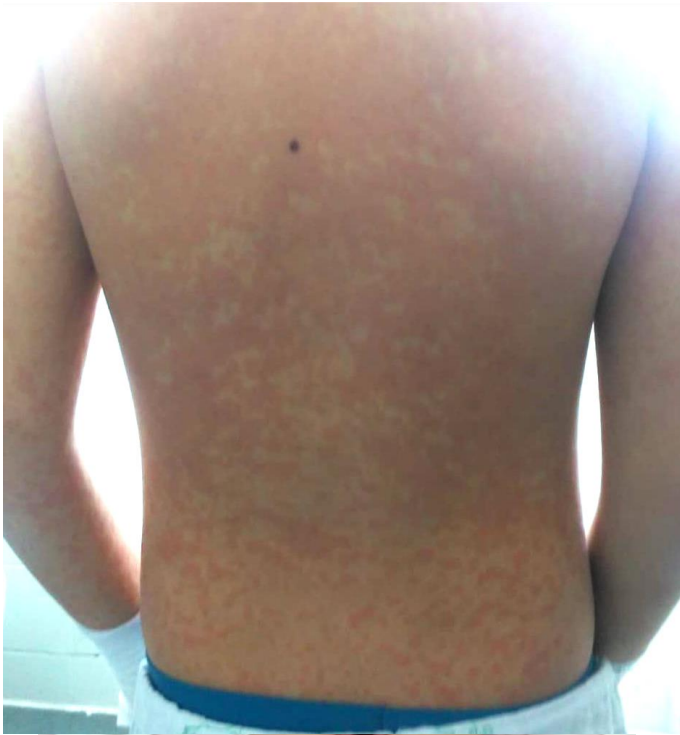

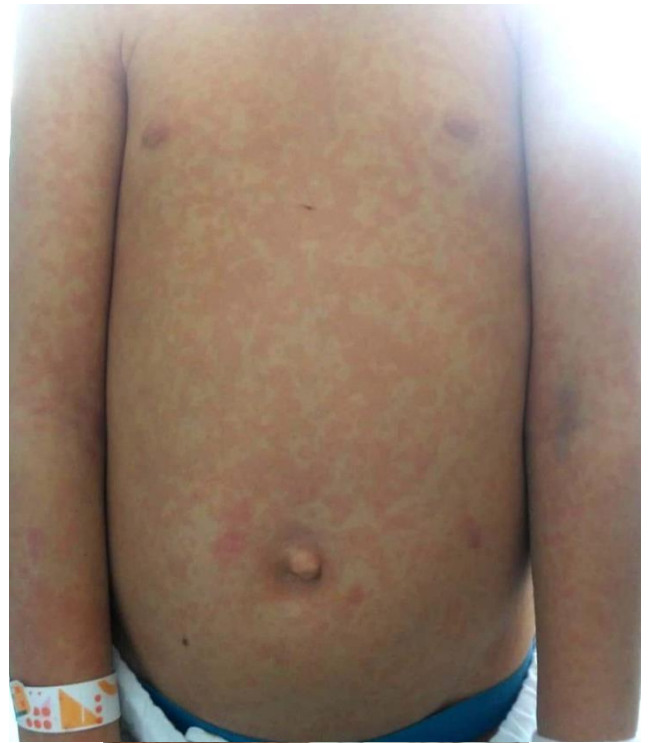

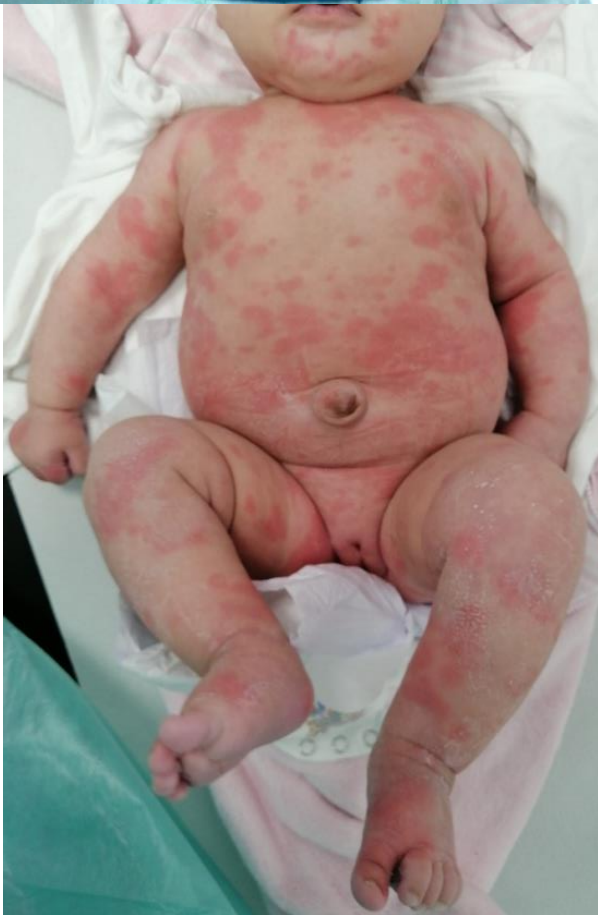

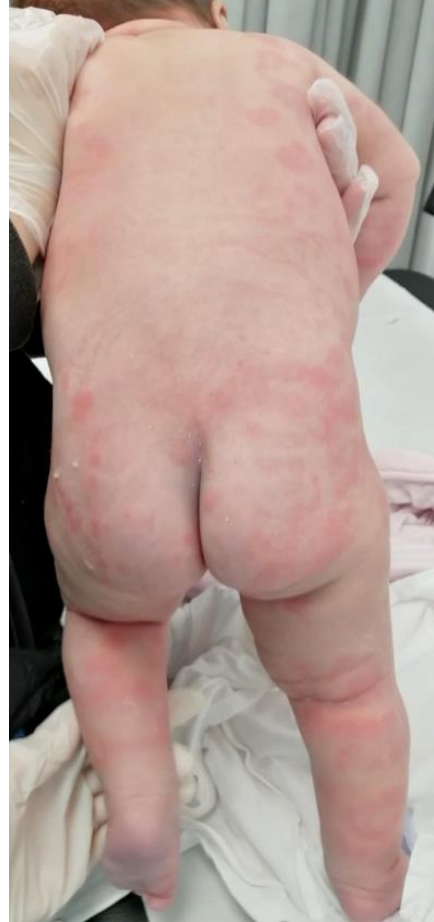

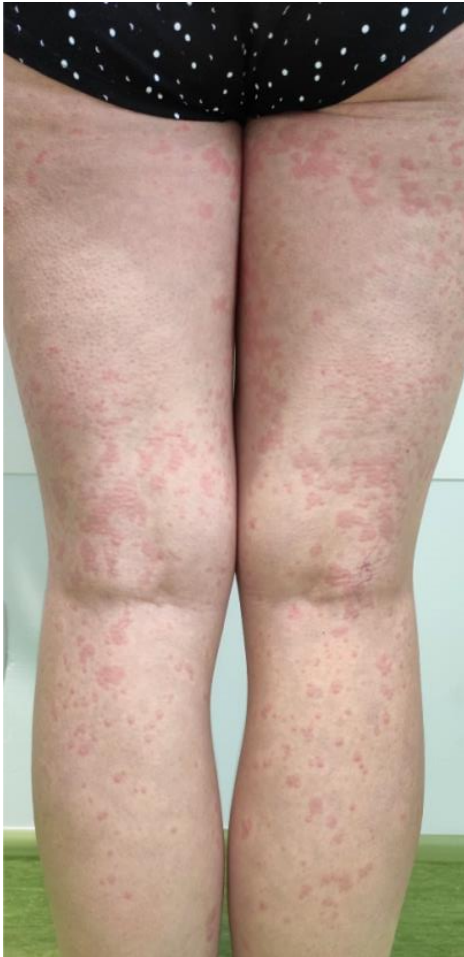

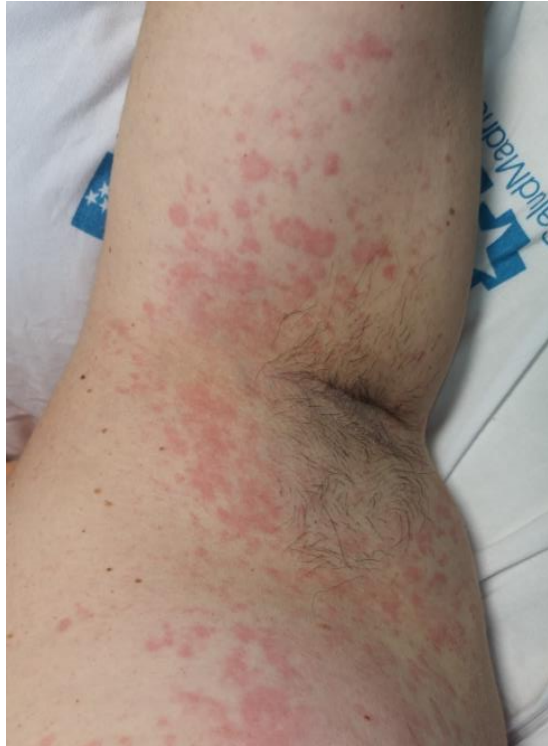

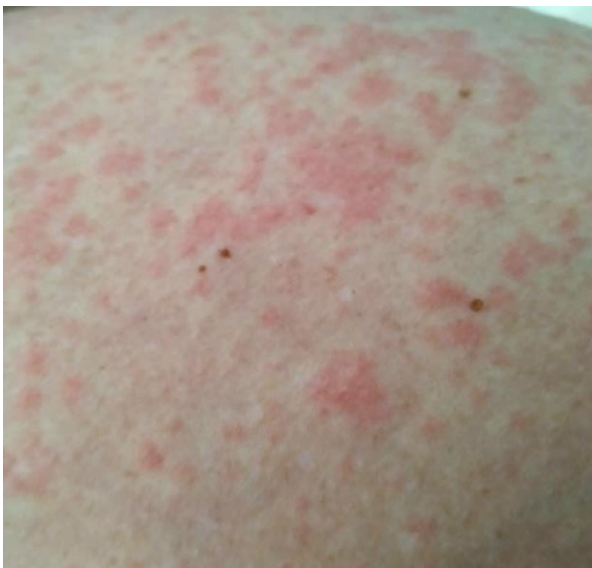

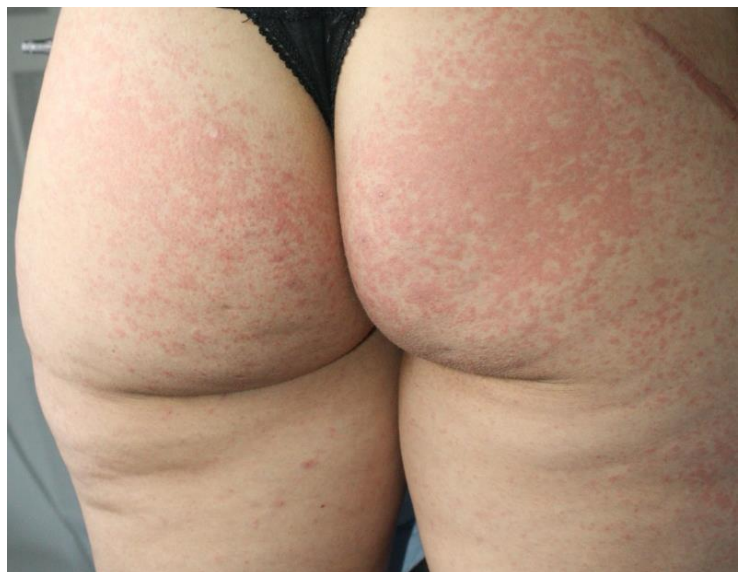

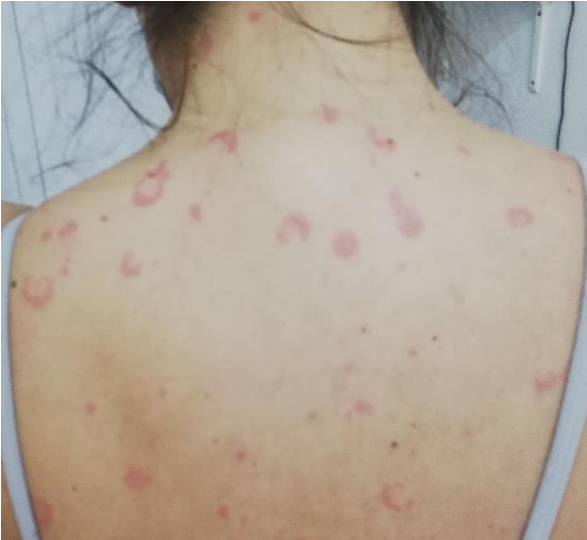

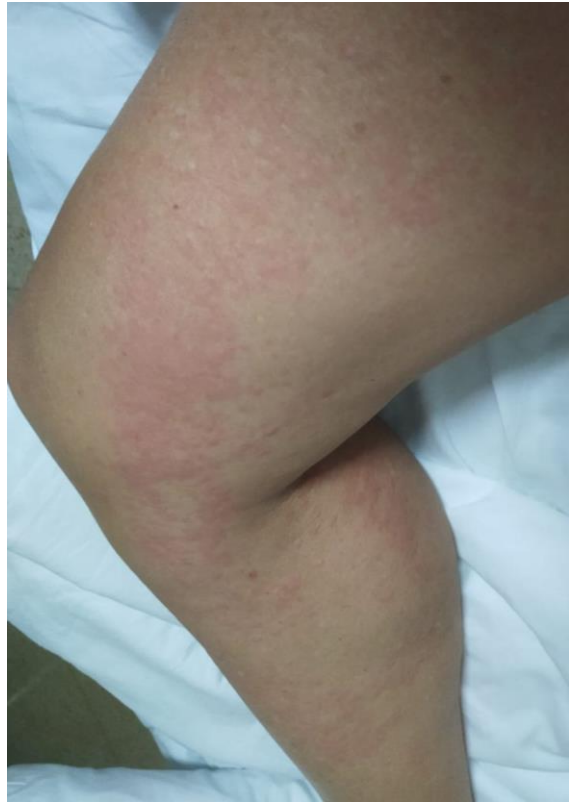

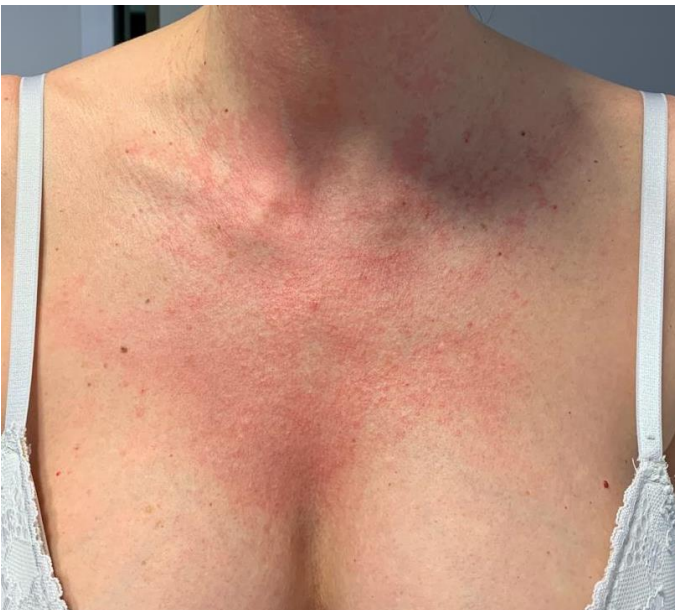

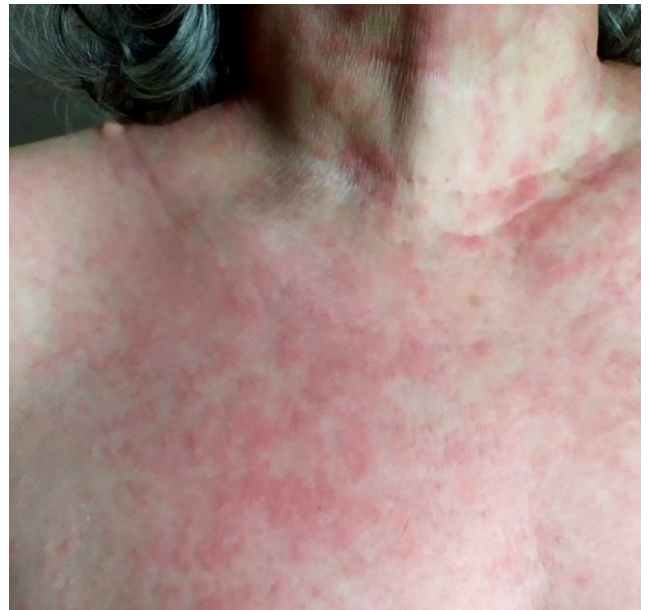

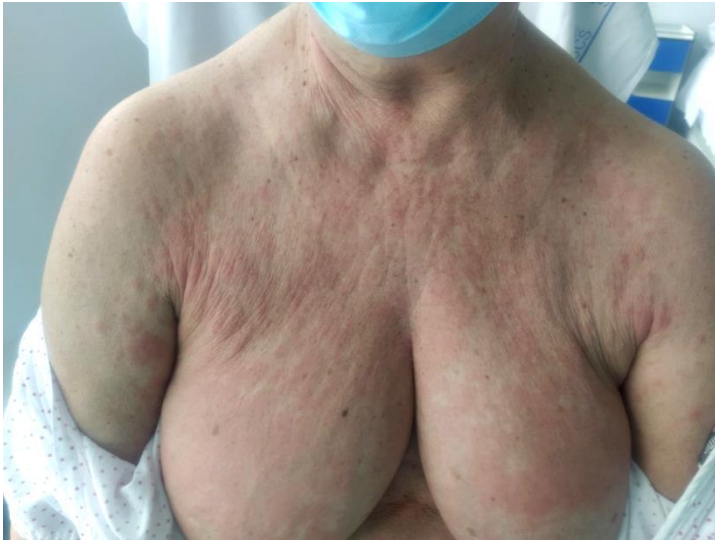

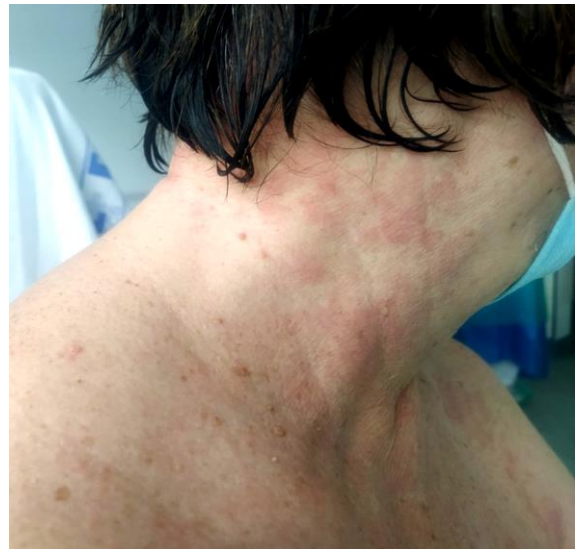

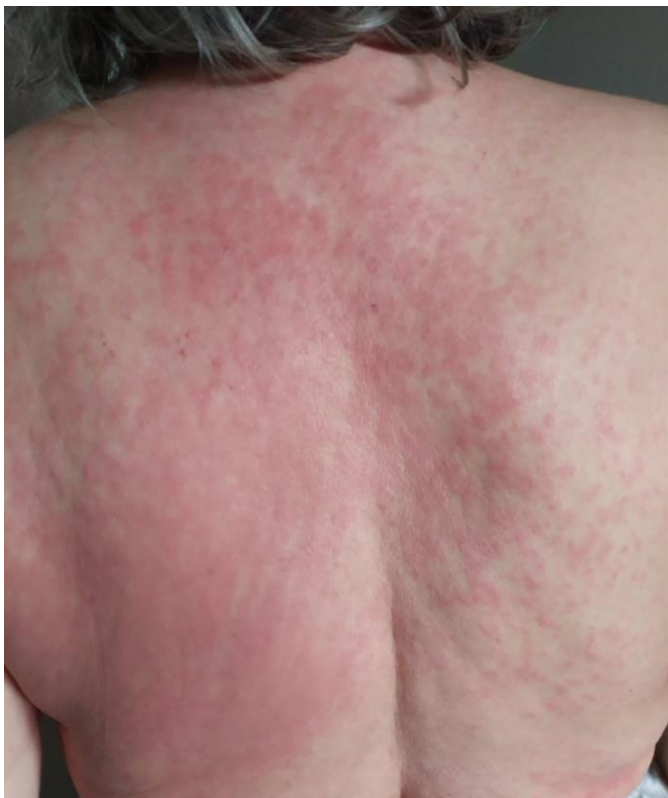

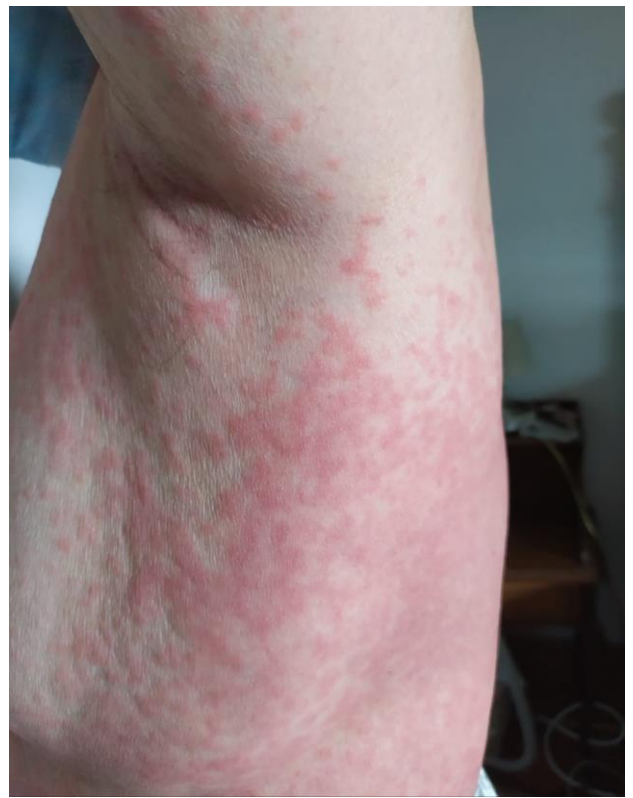

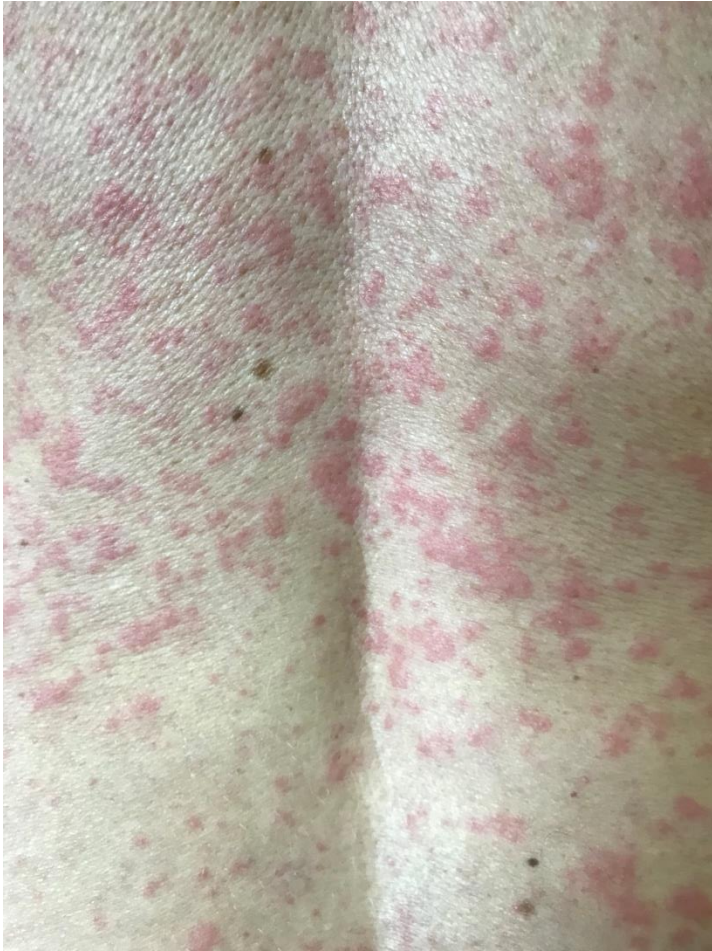

Urticarial Eruption – Suspected cases







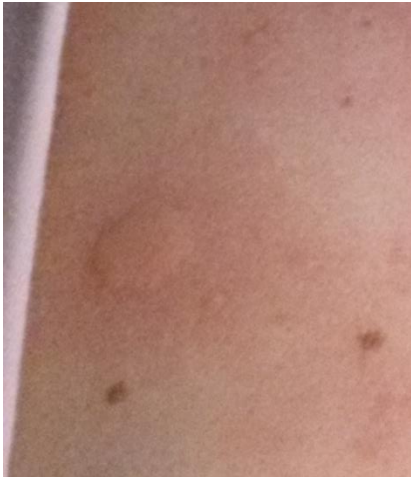

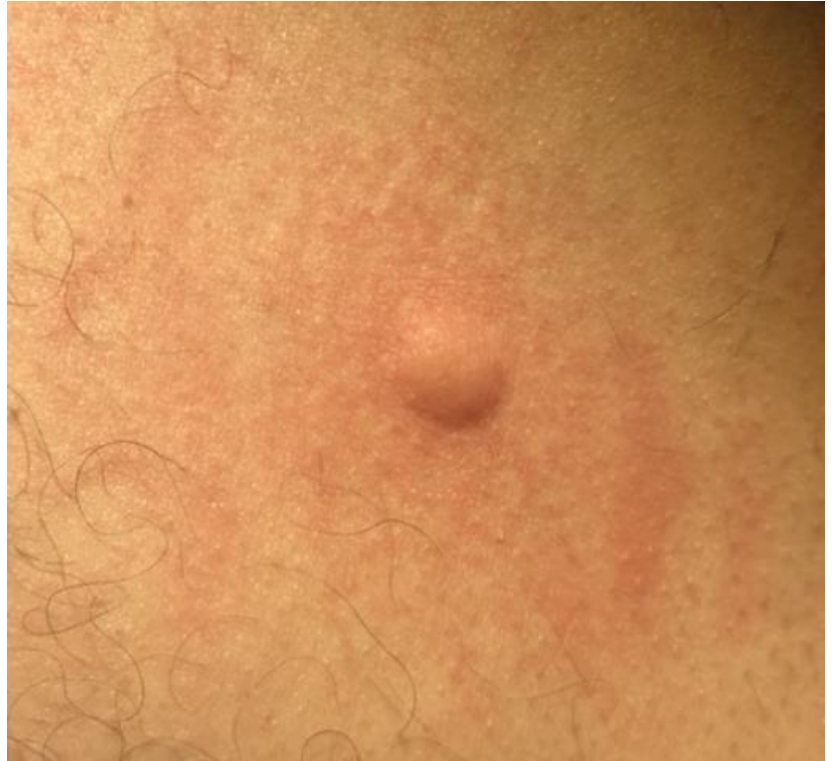

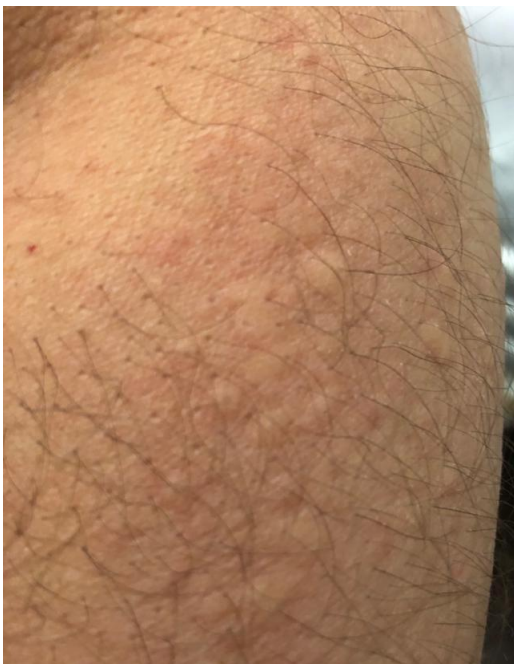

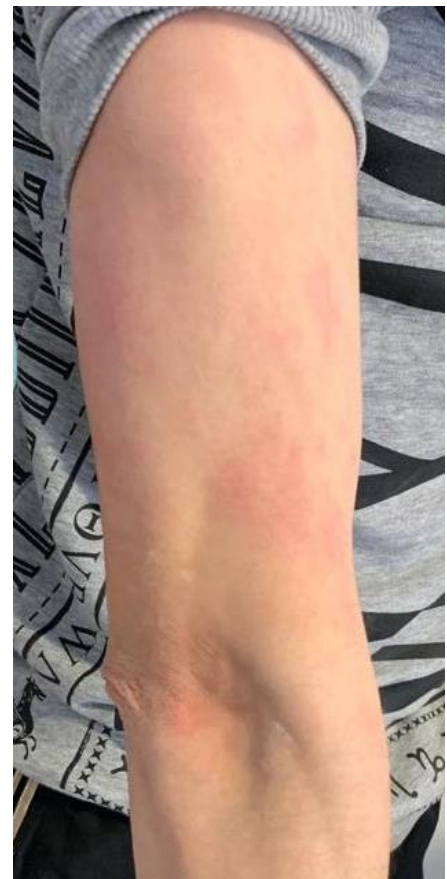

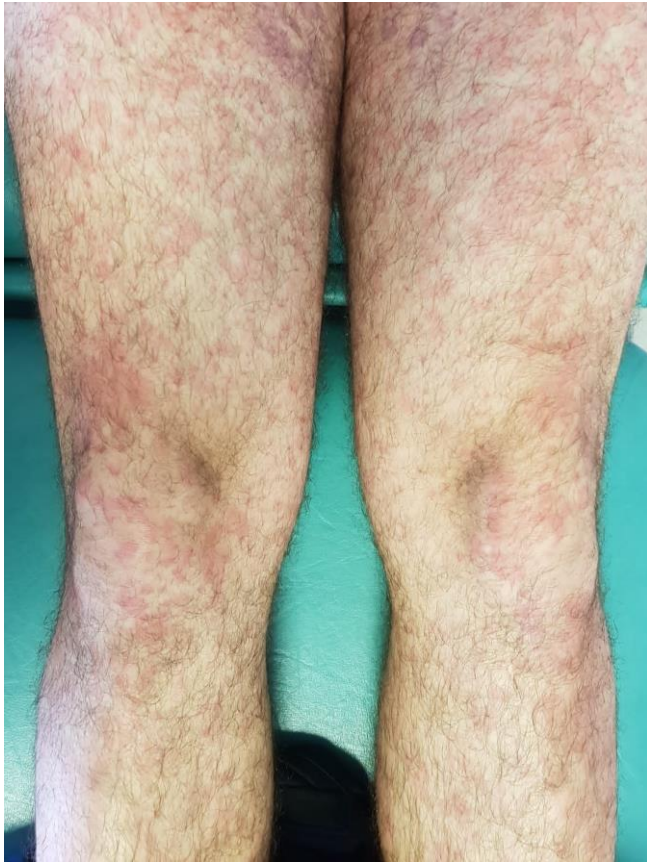

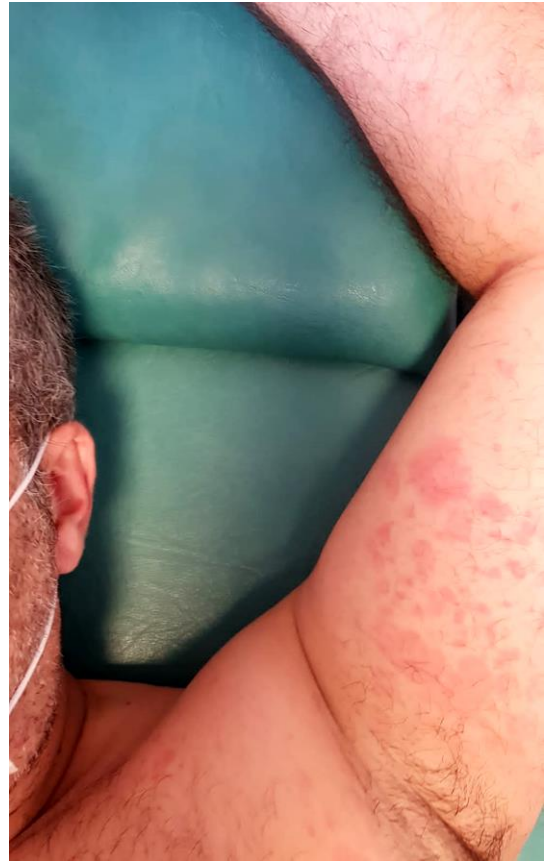

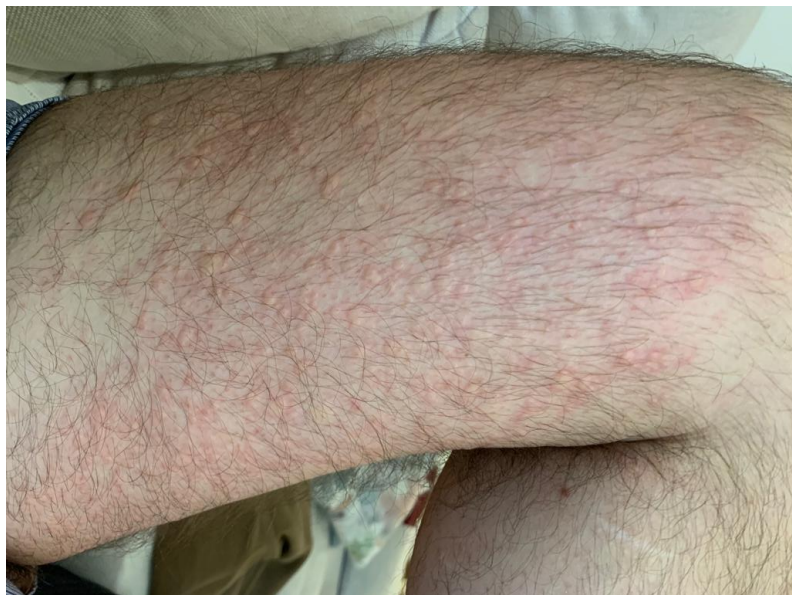

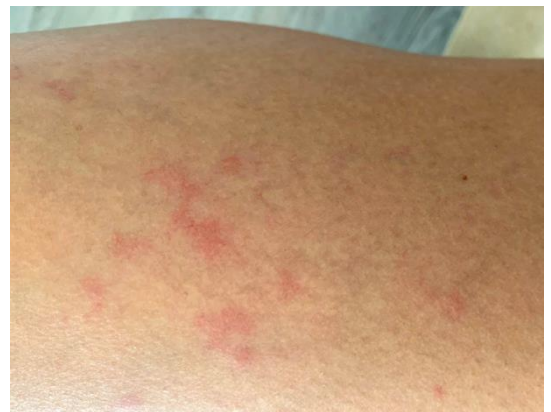

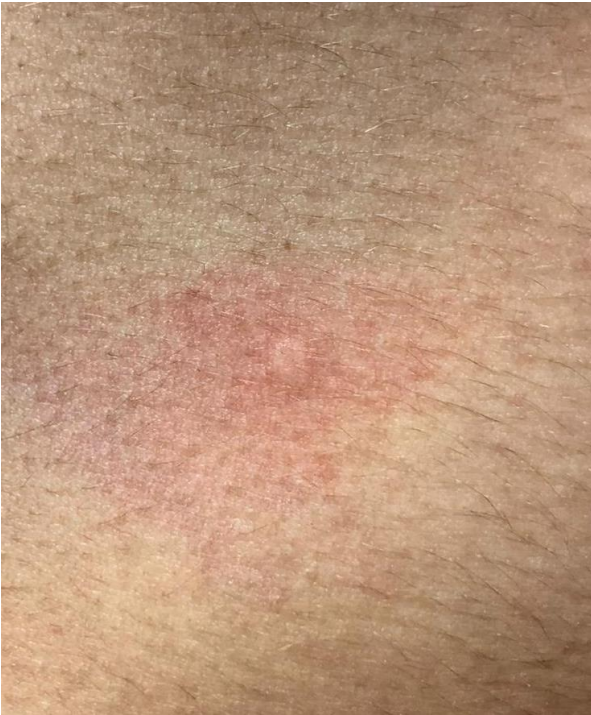

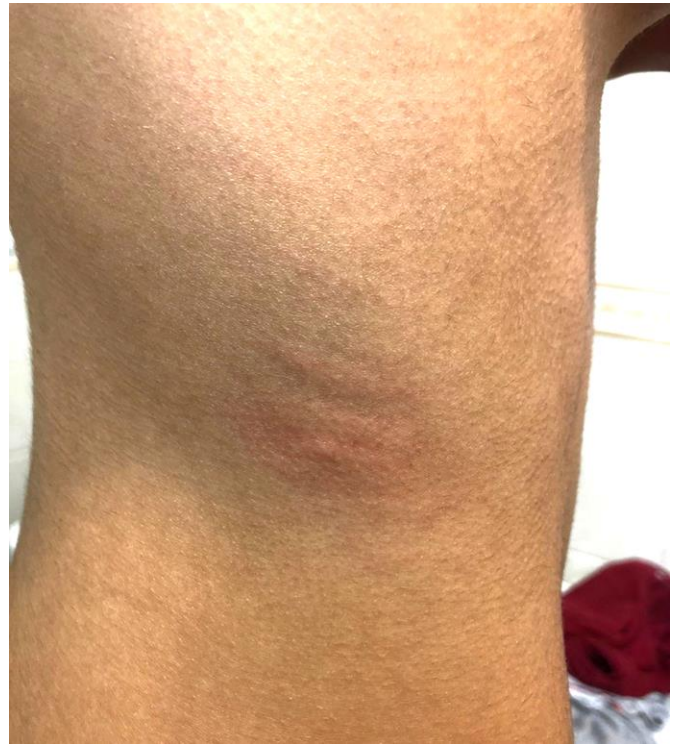

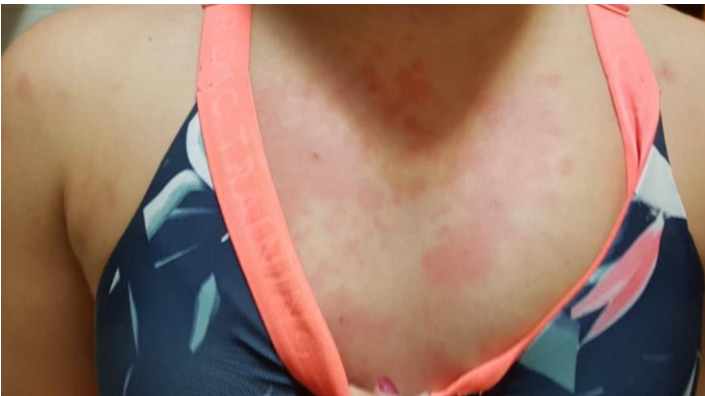

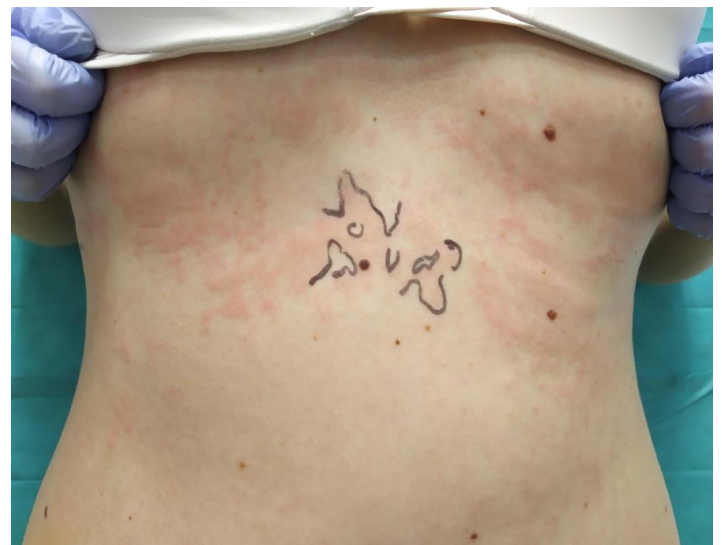

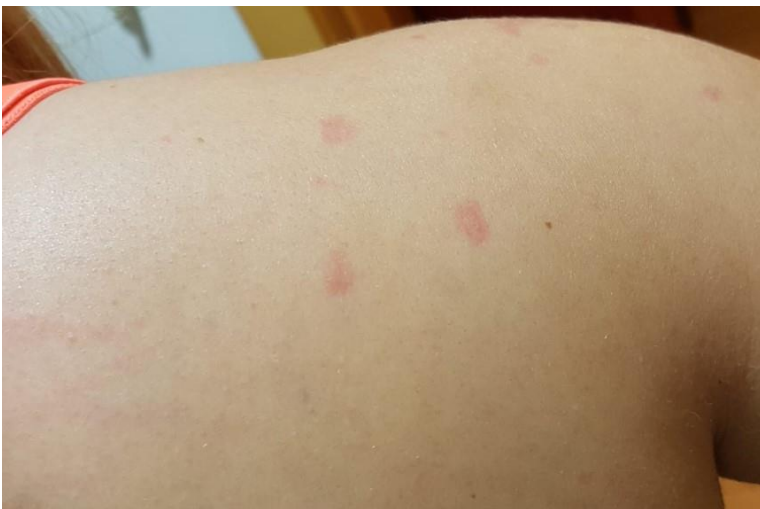

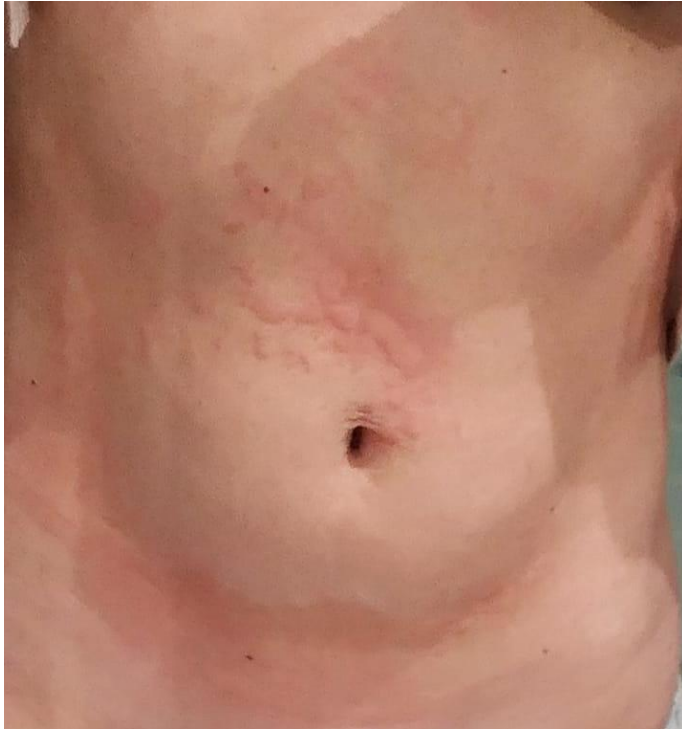

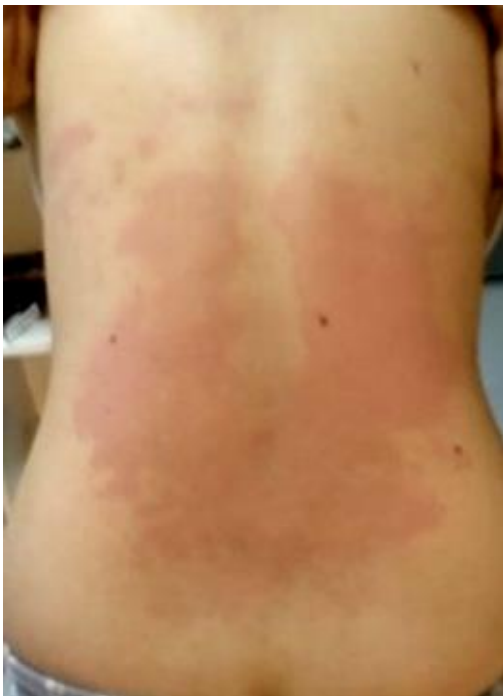

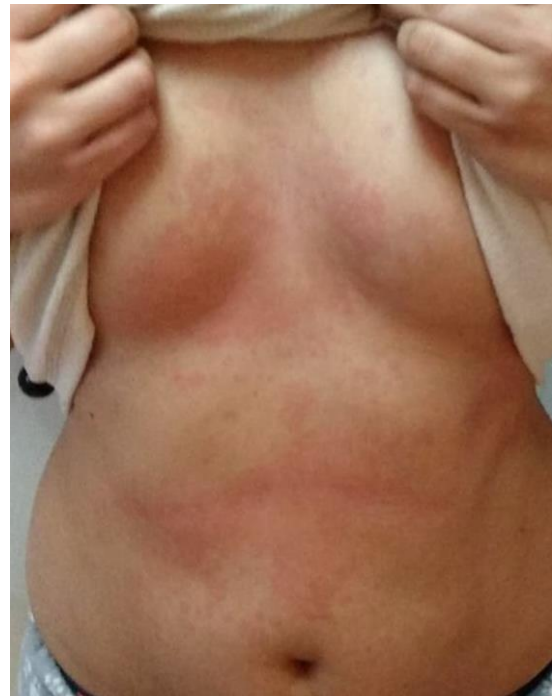

Maculopapular eruption – Confirmed cases

Pityriasis rosea-like







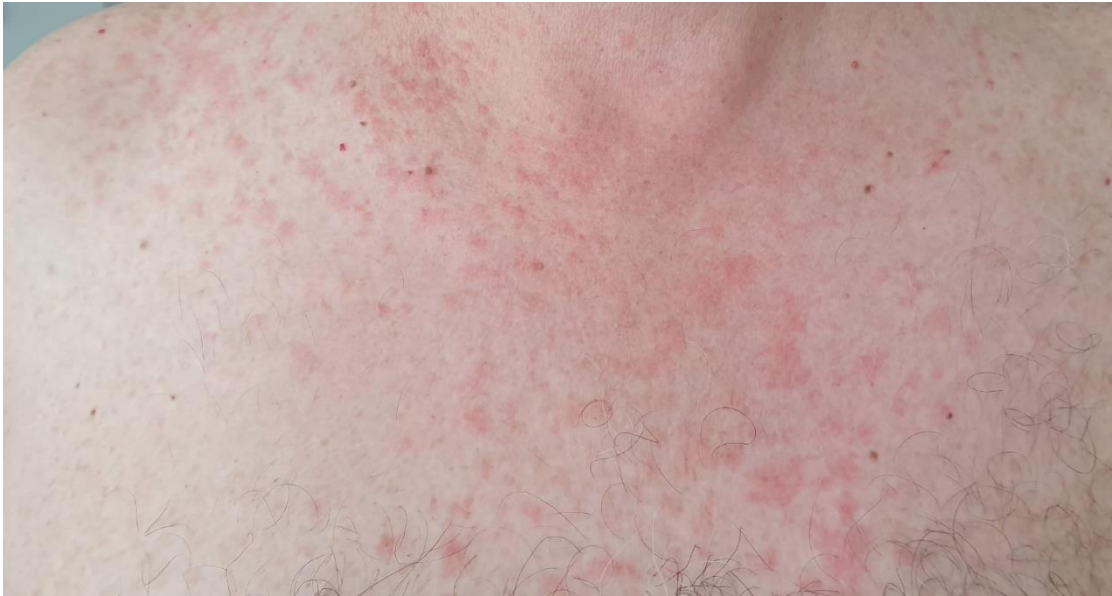

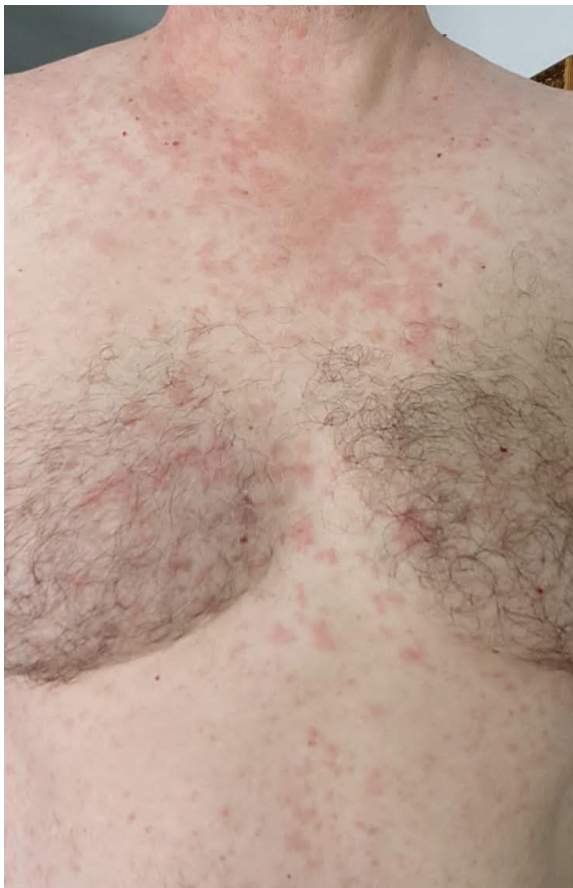

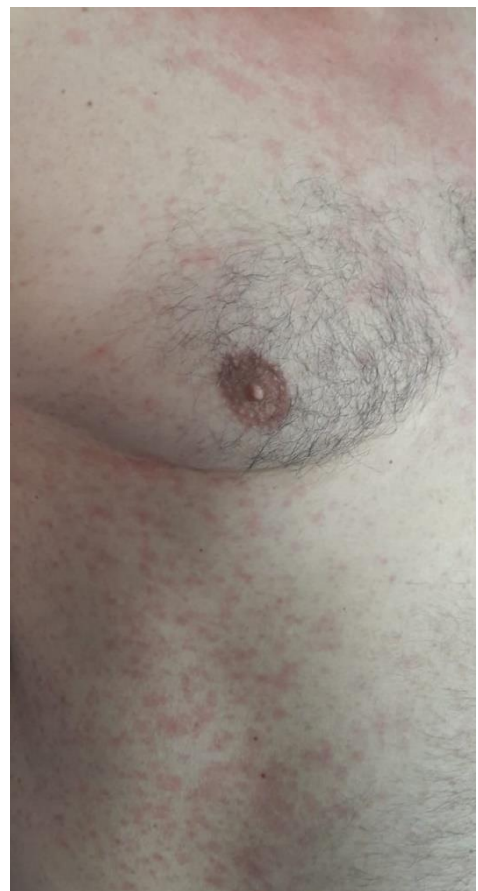

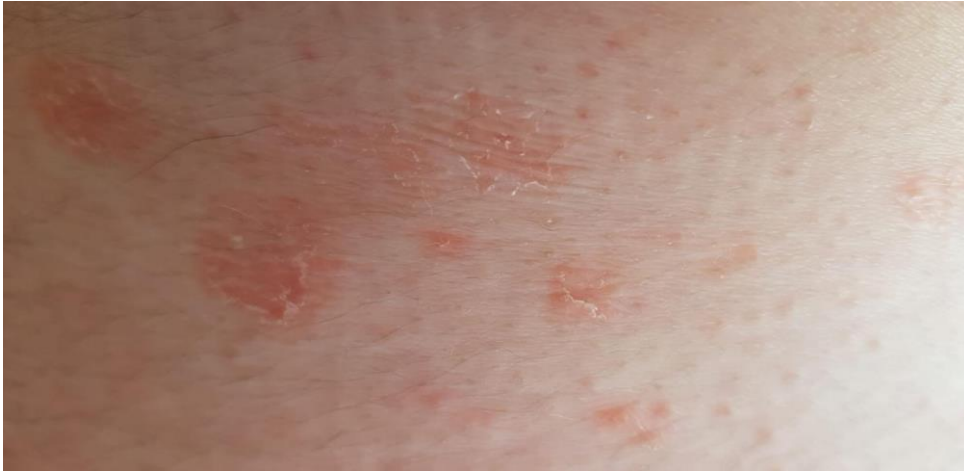

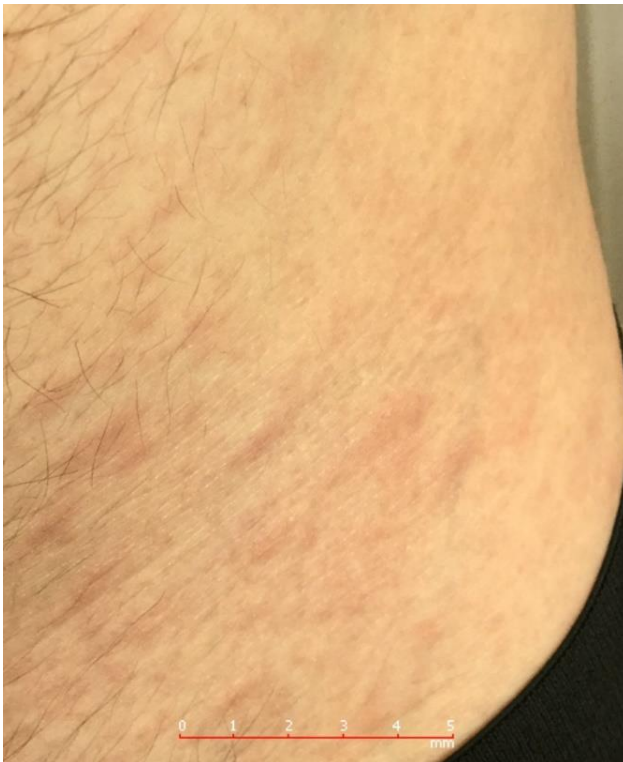

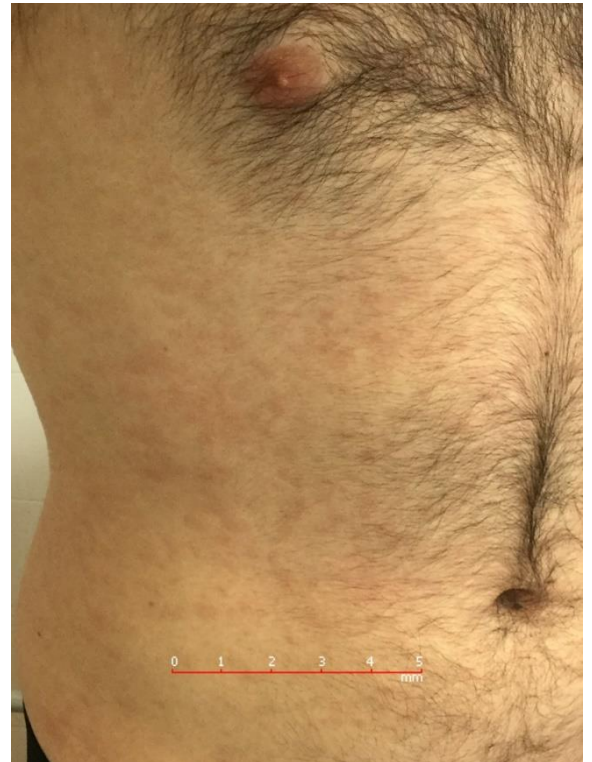

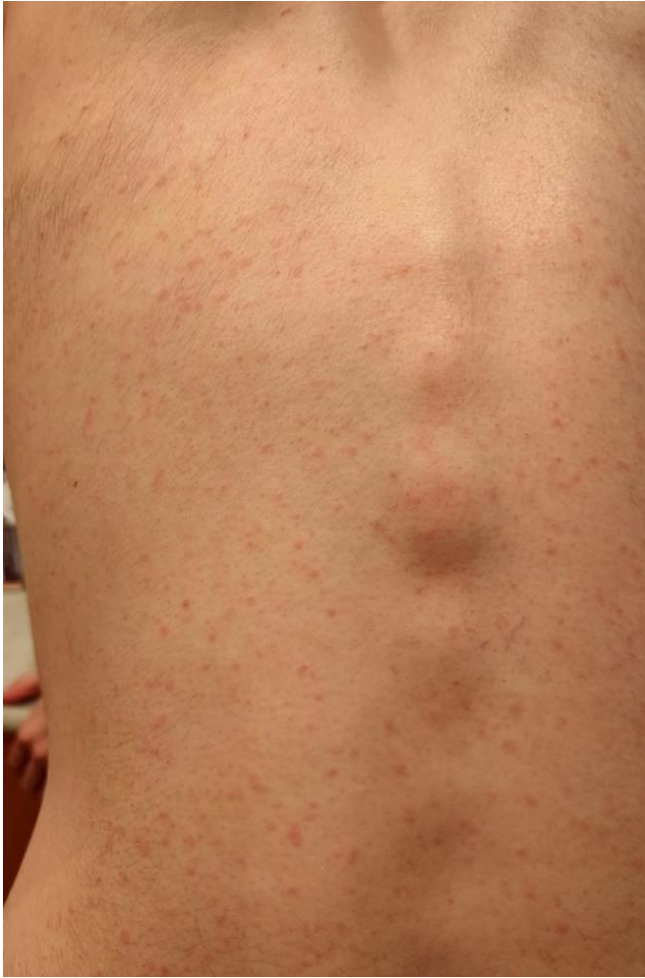

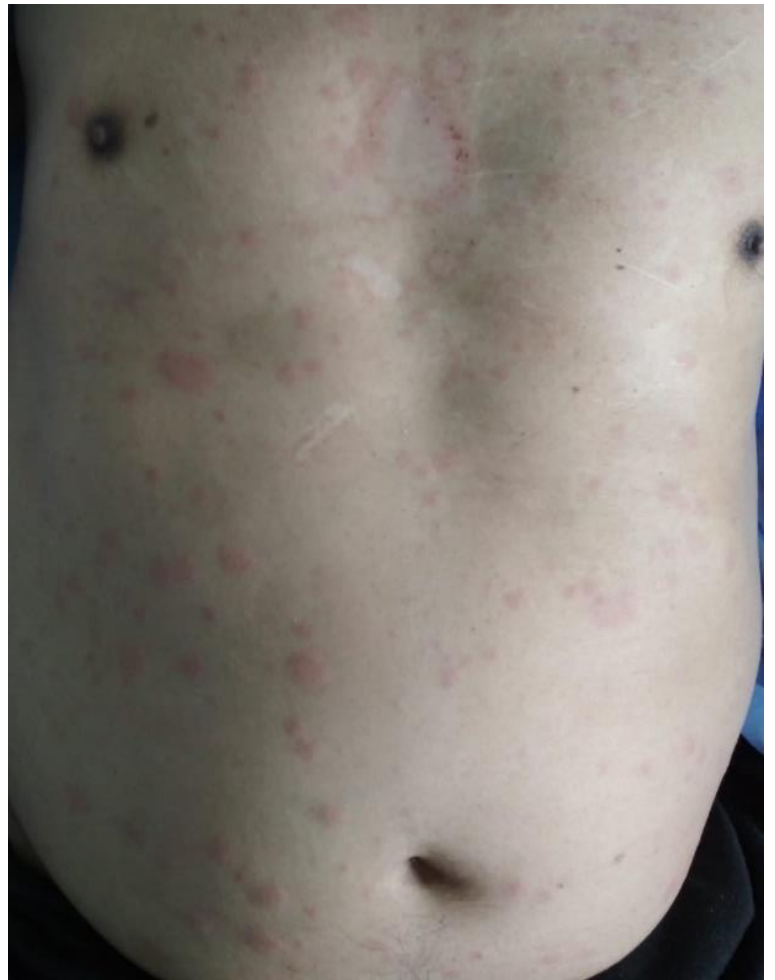

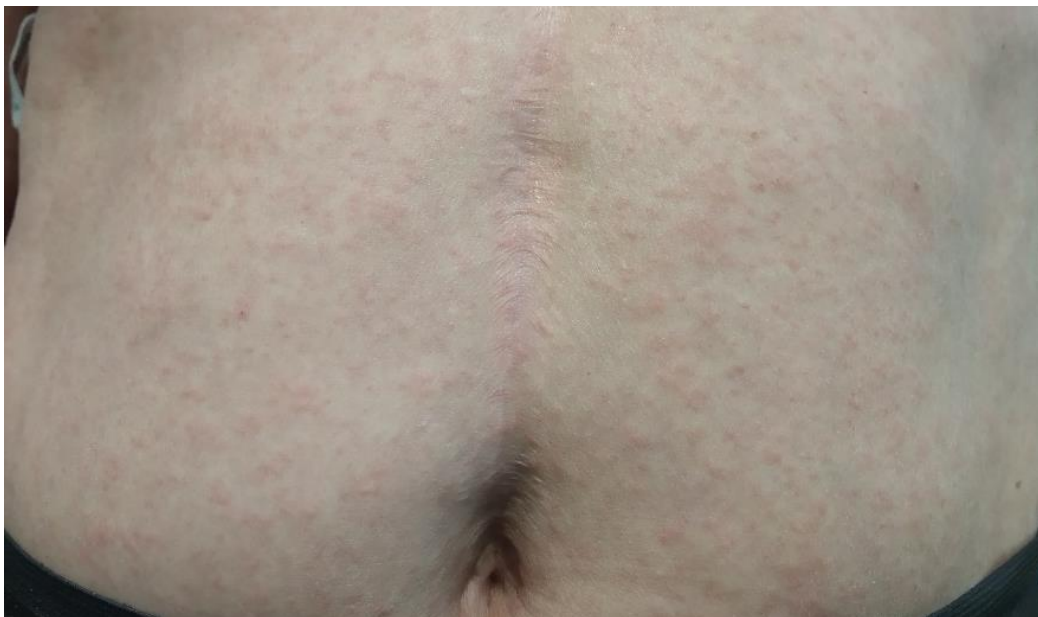

Perifollicular eruption





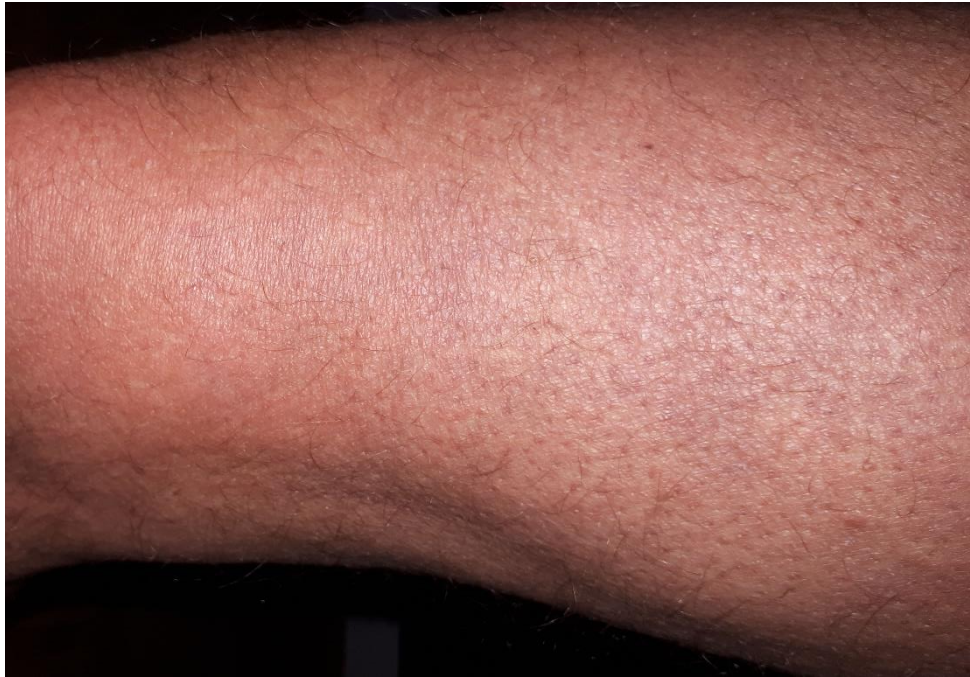

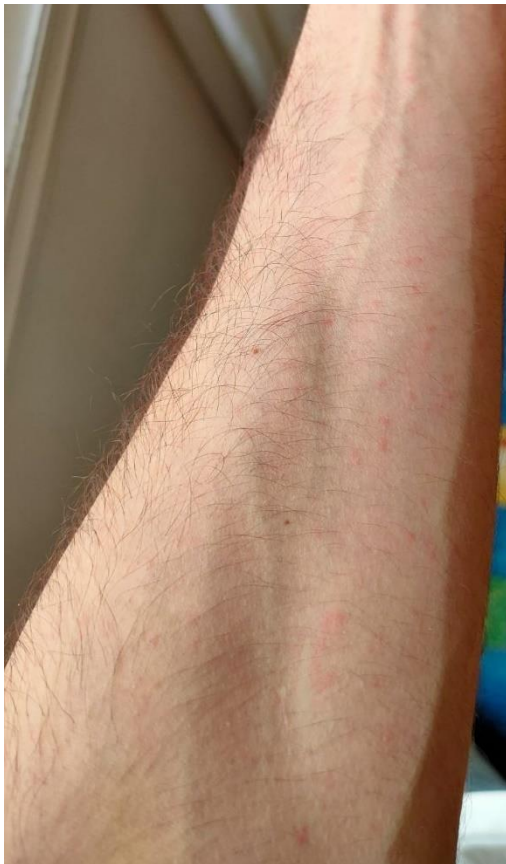

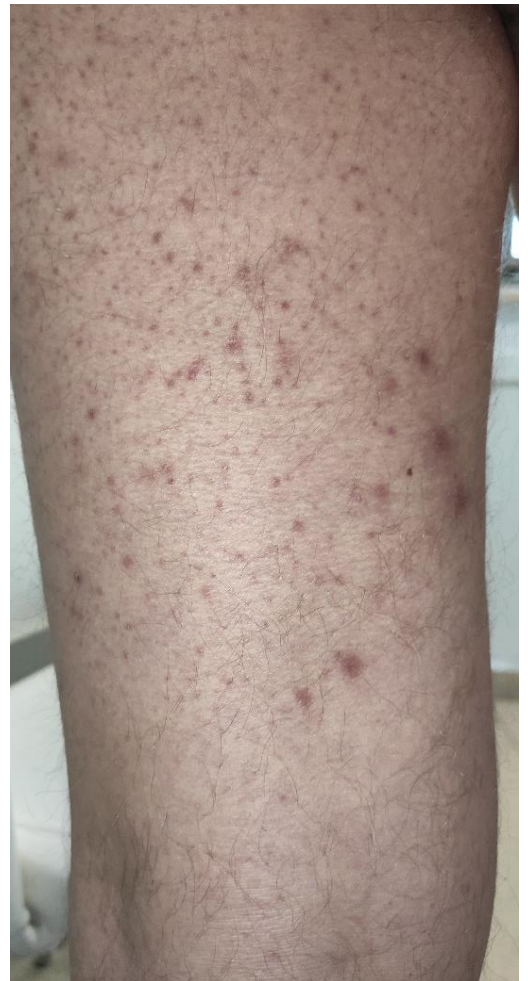

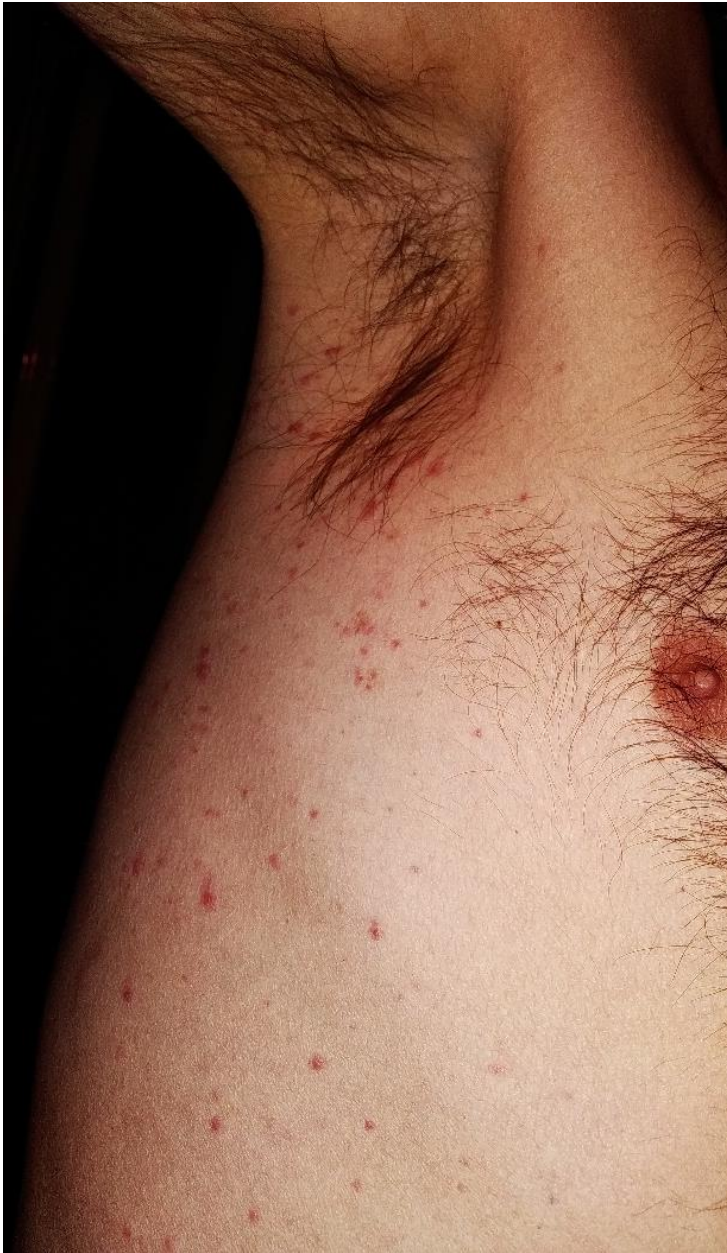

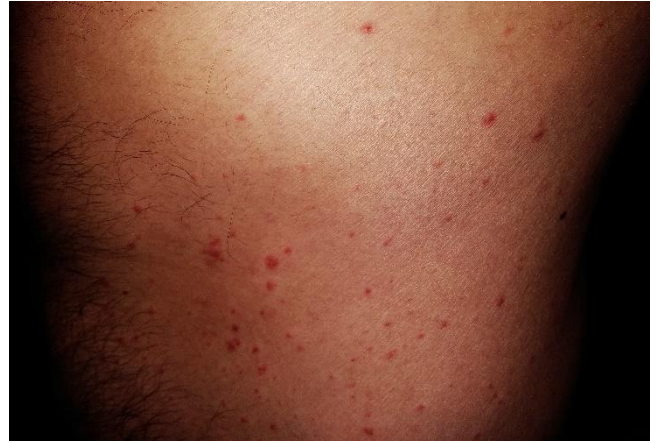

Erythema multiforme-like



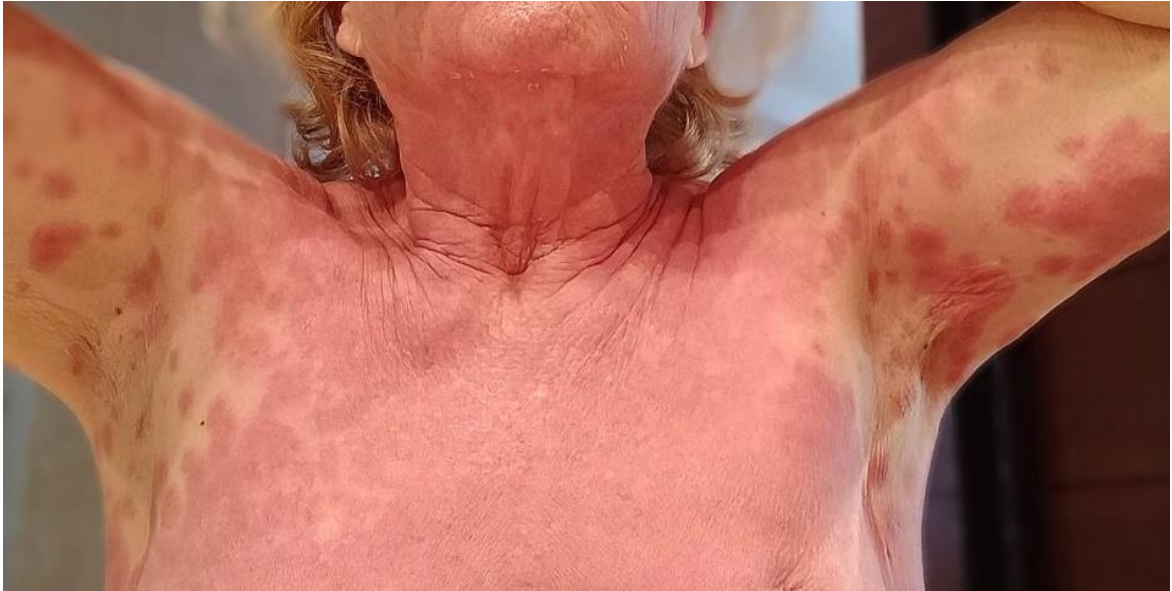

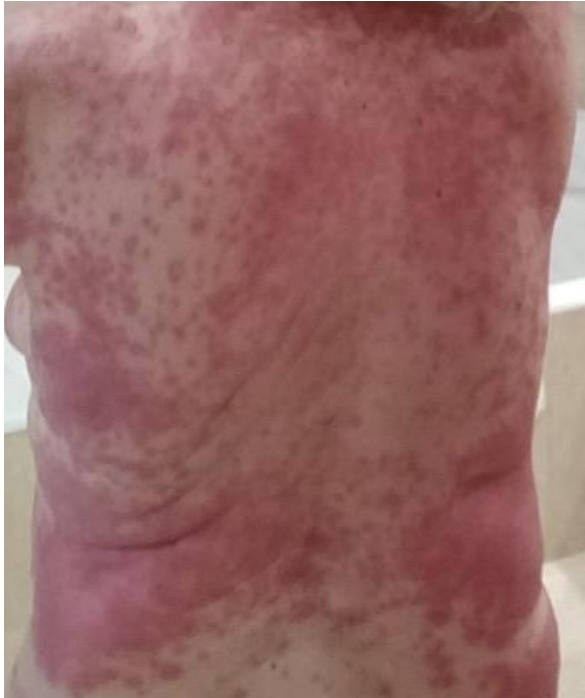

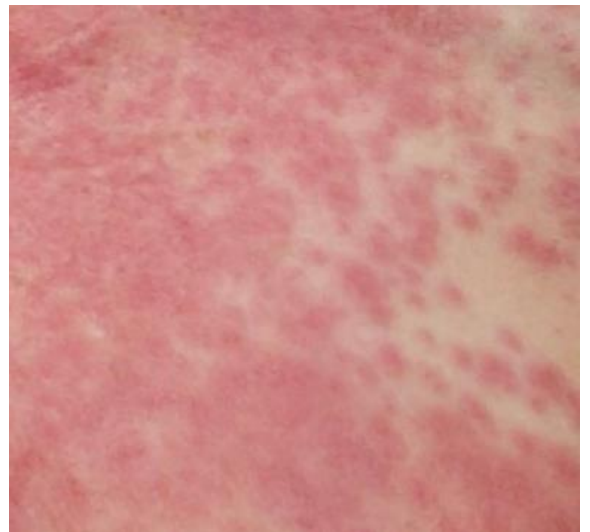

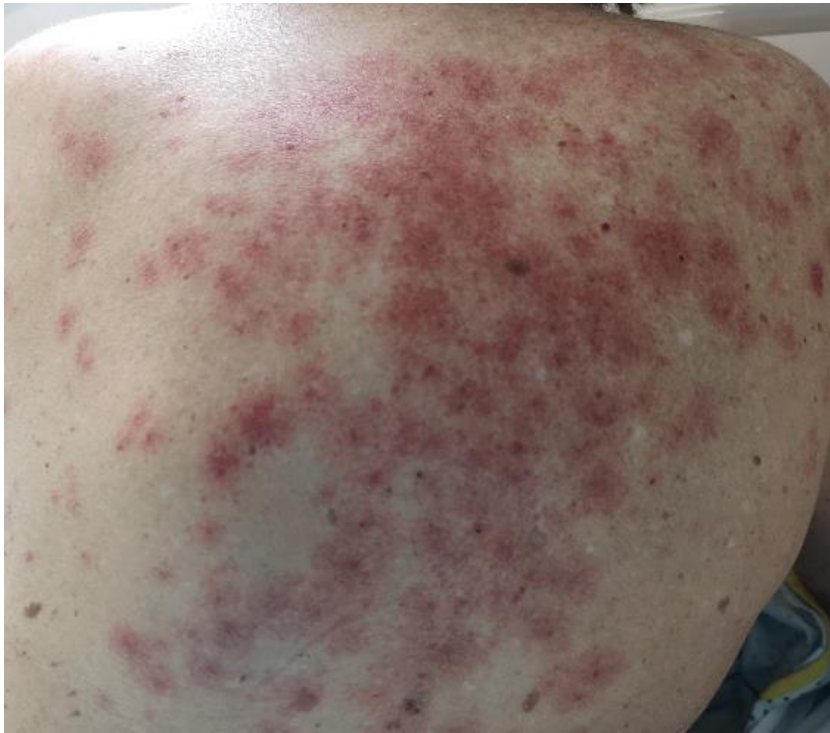

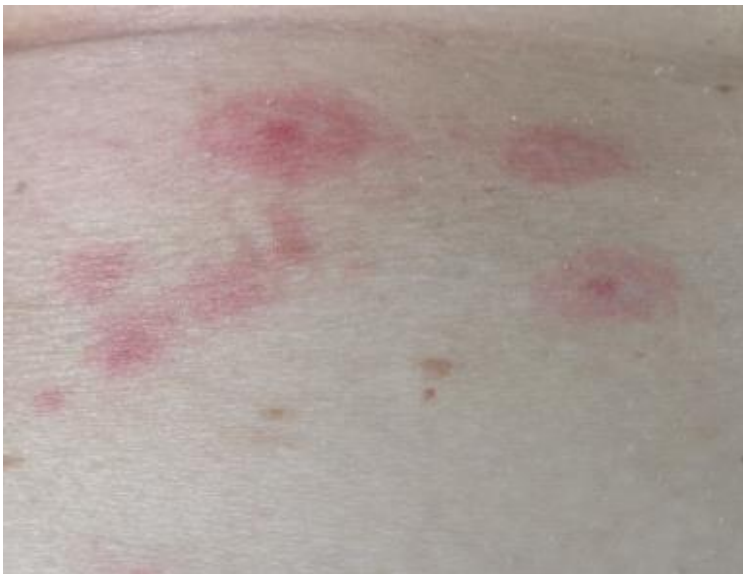

Pseudovesicular or resembling erythema elevatum diutinum



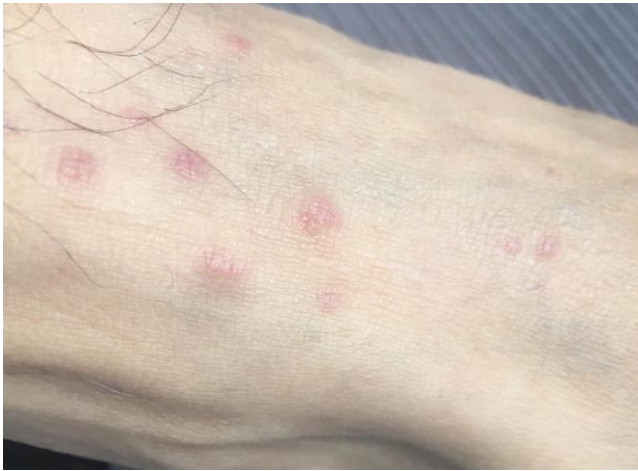

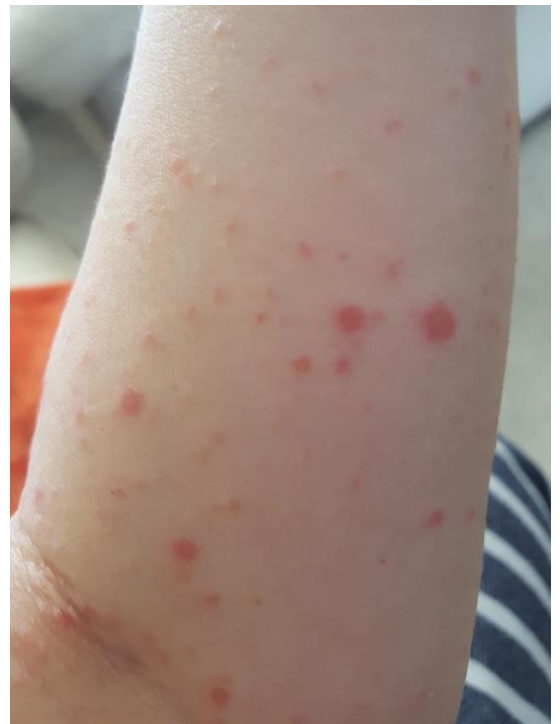

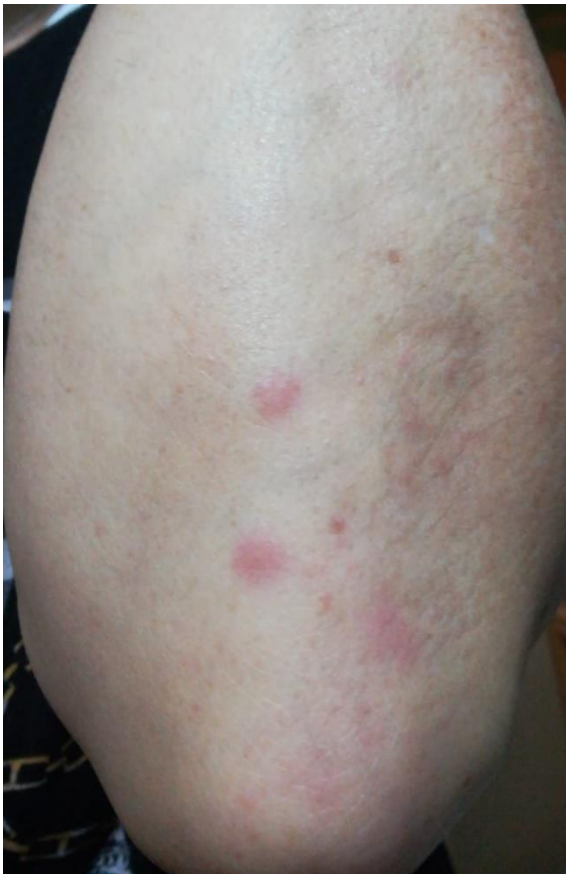

Purpuric eruptions



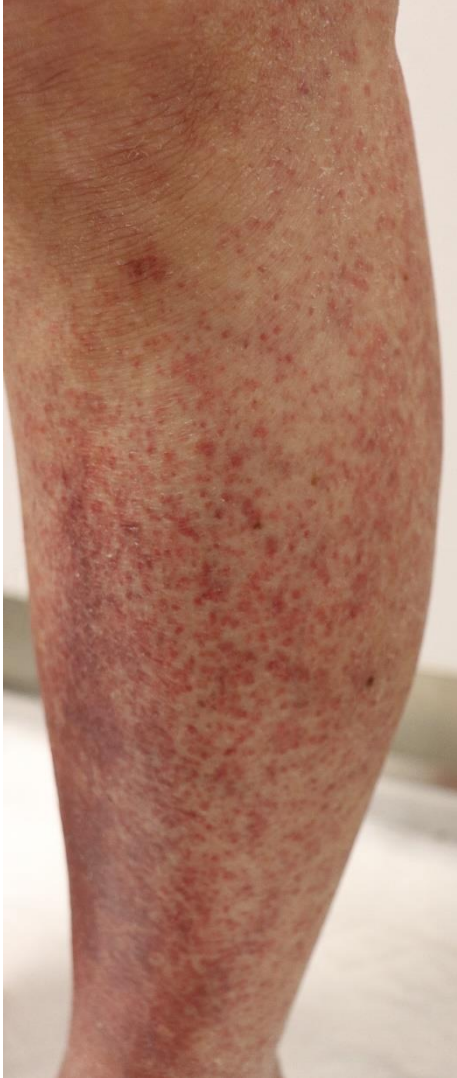

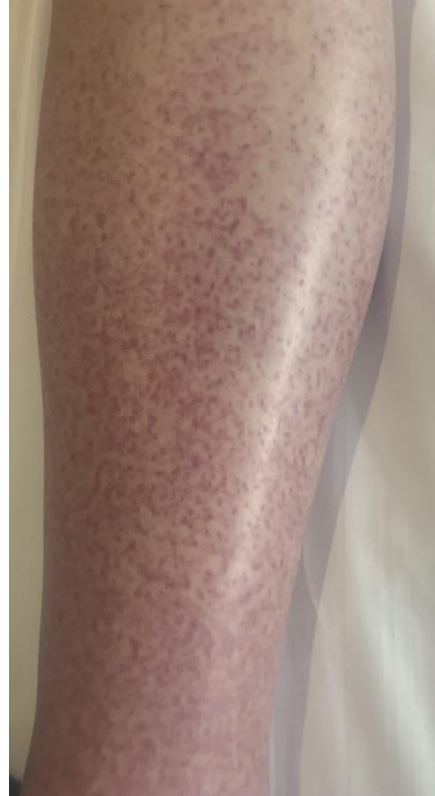

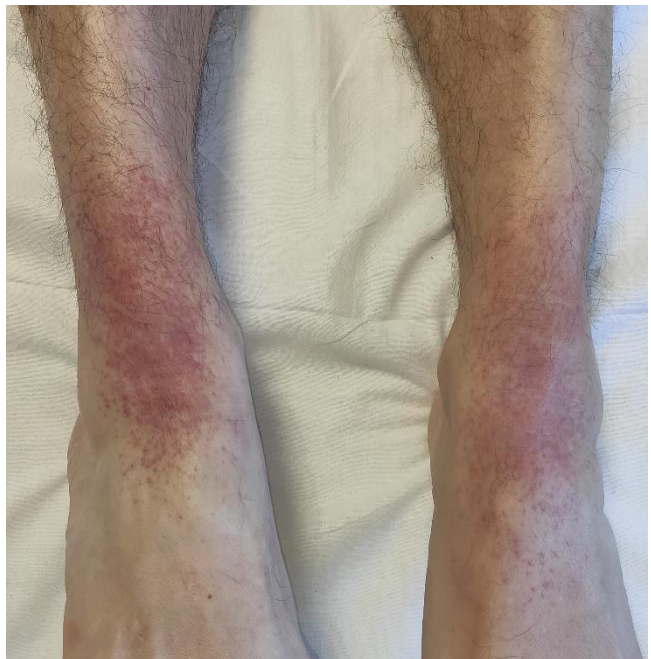

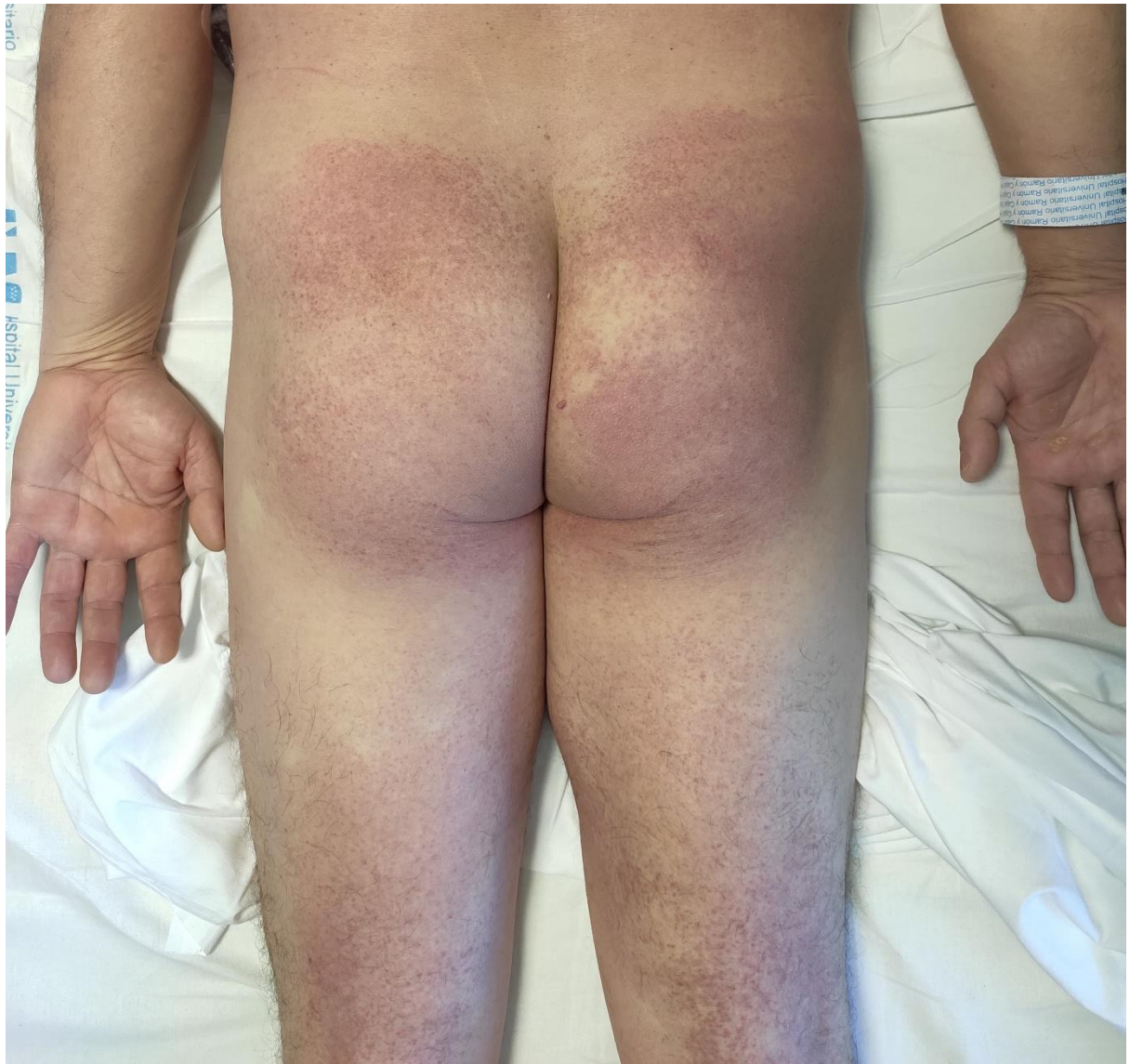

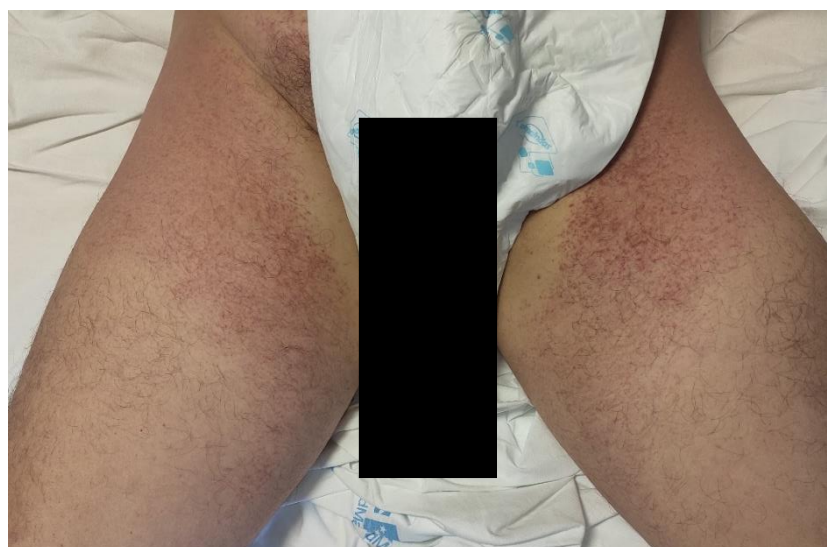

Bilateral axillary purpuric eruption





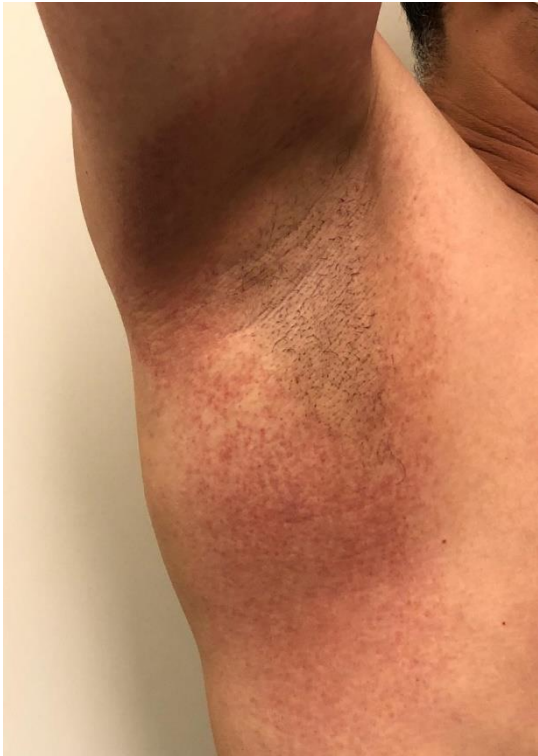

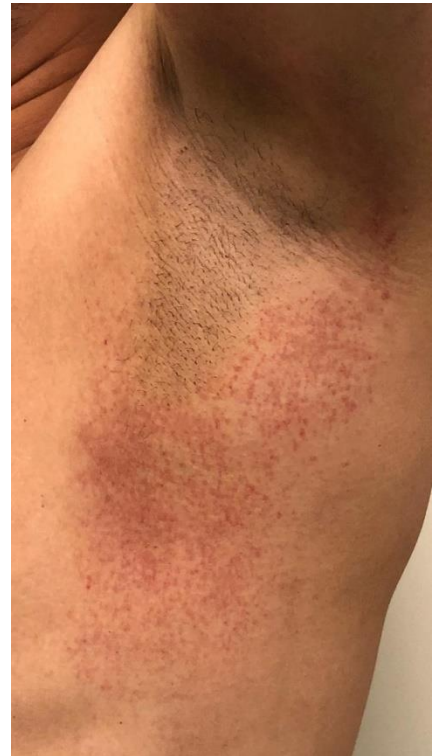

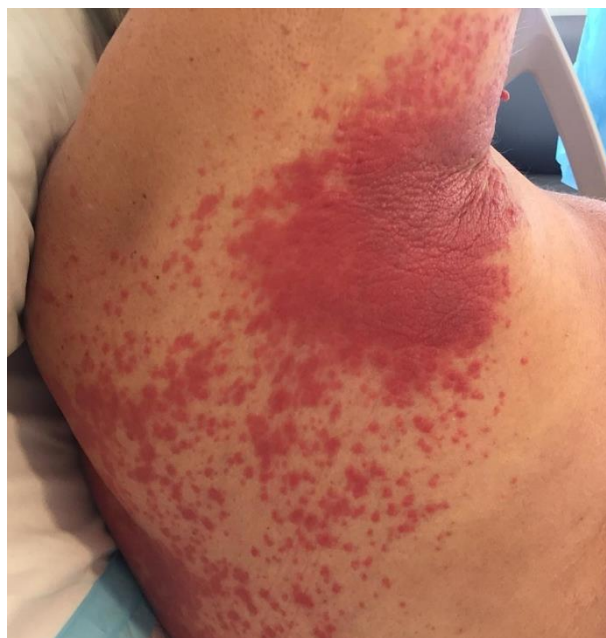

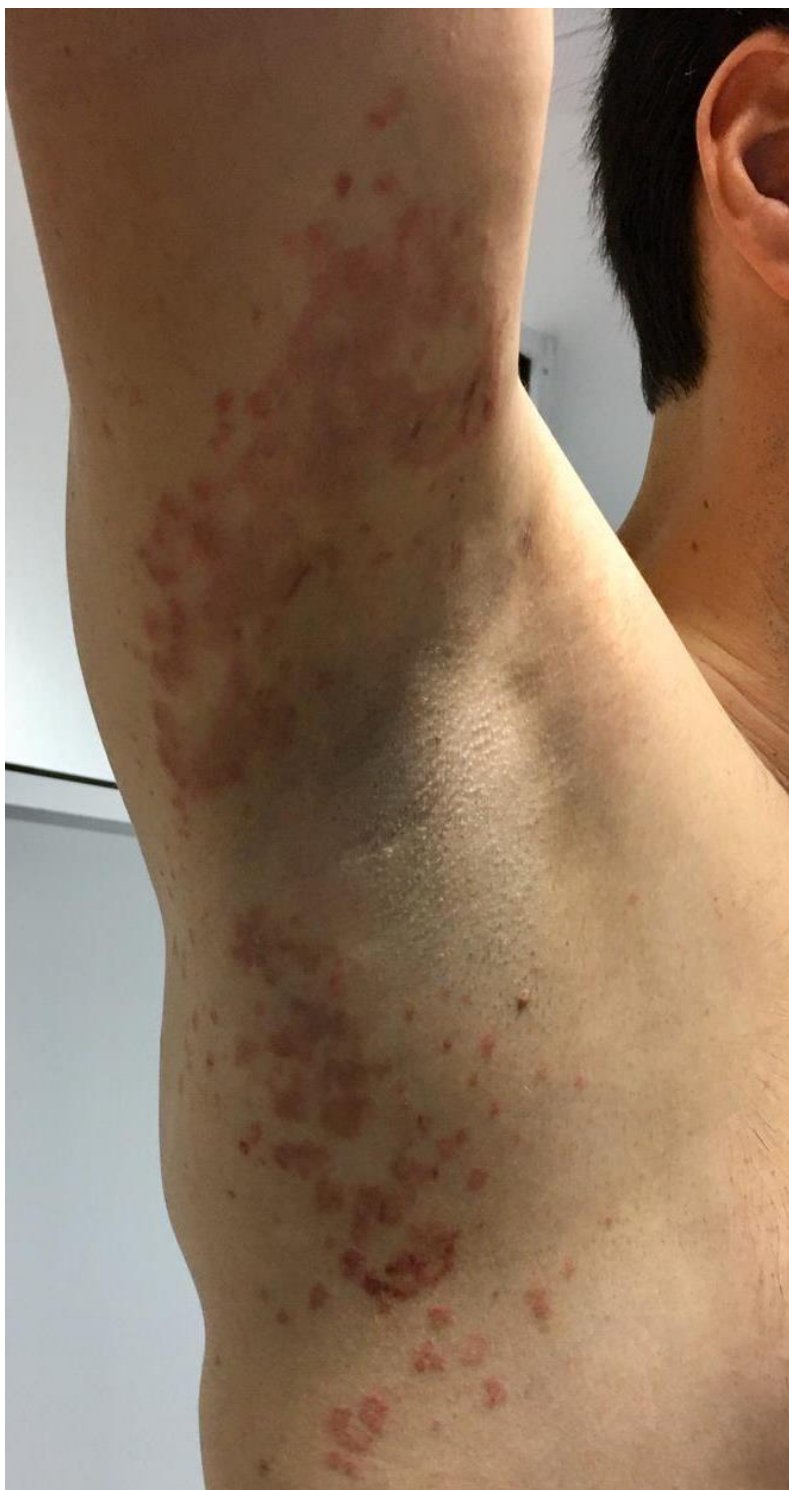

Morbilliform eruptions





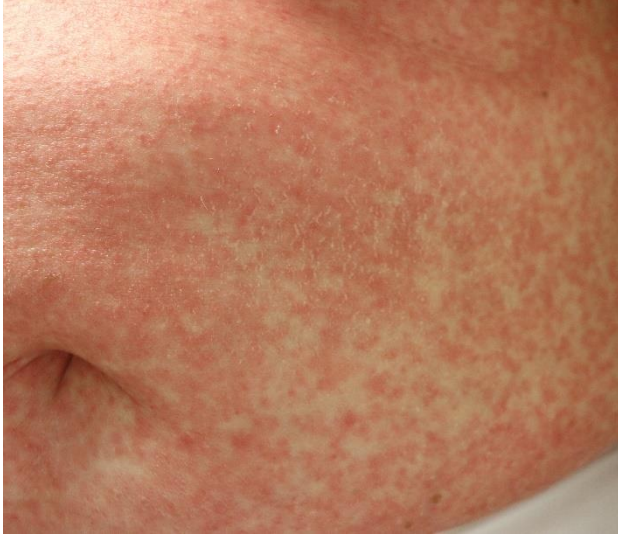

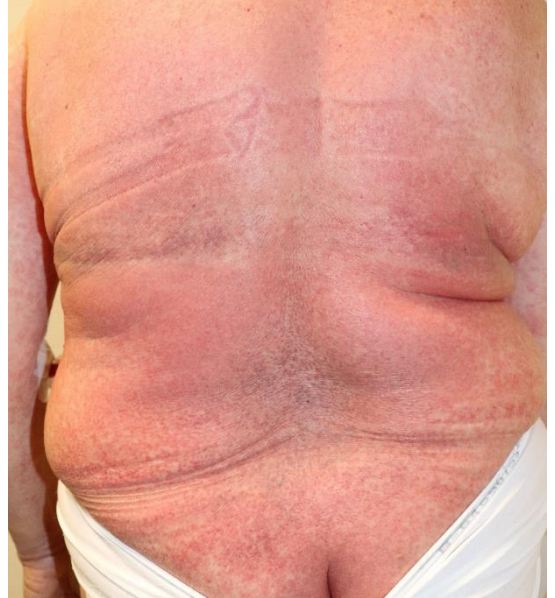

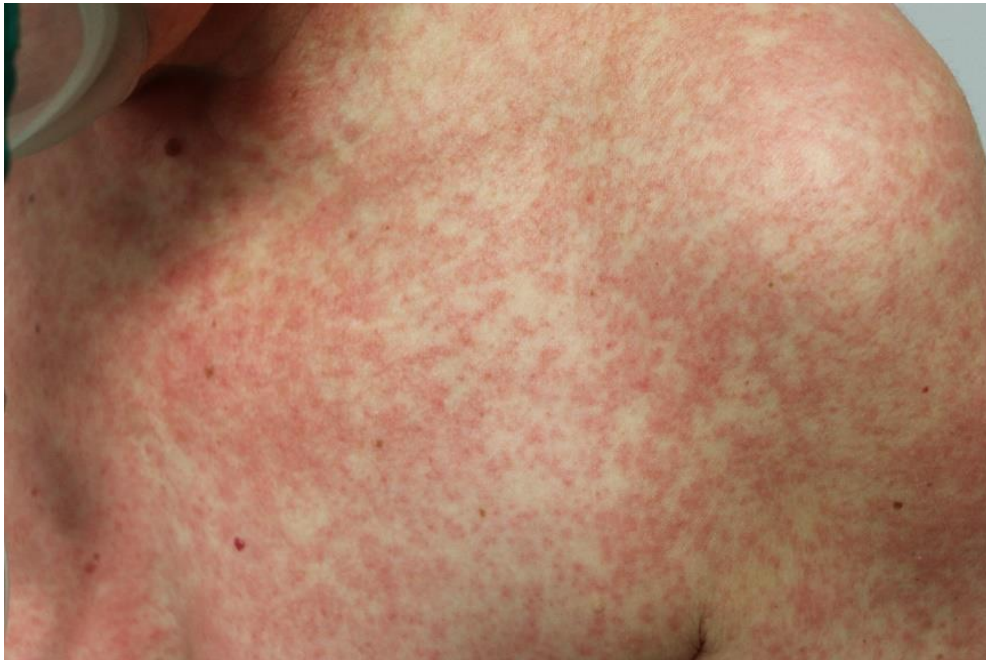

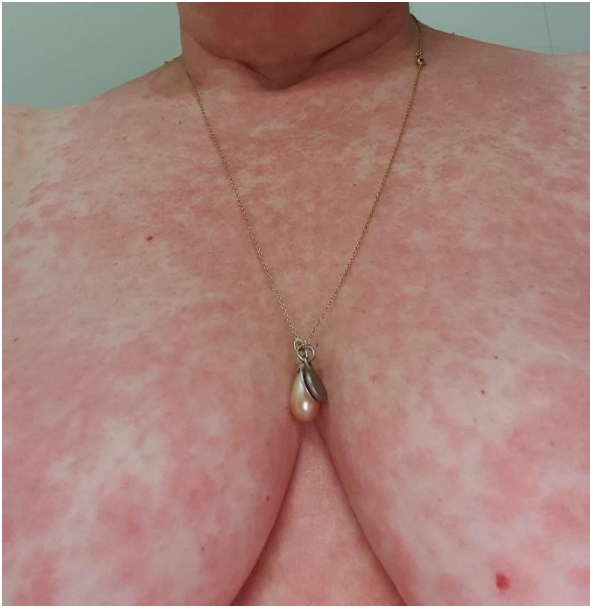

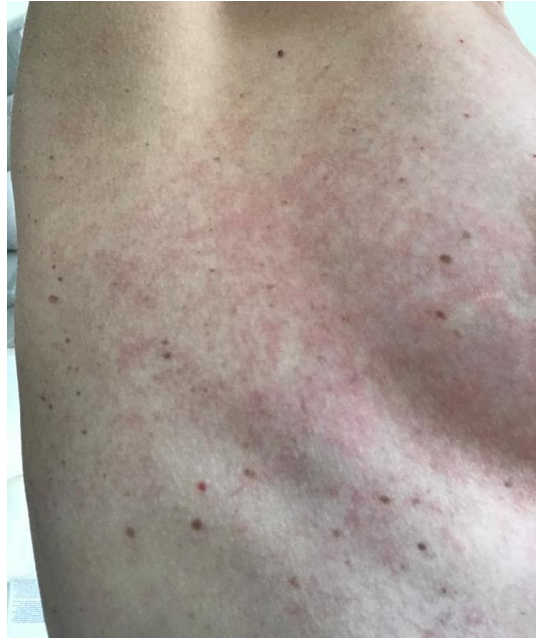

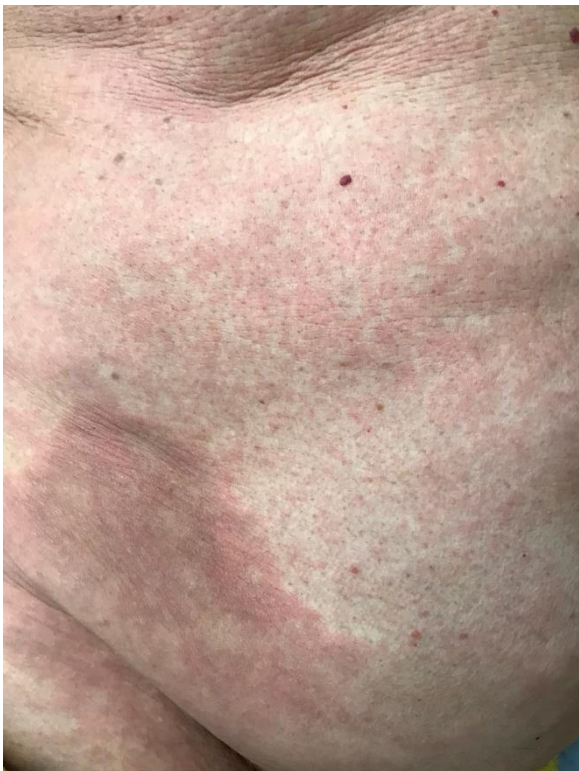

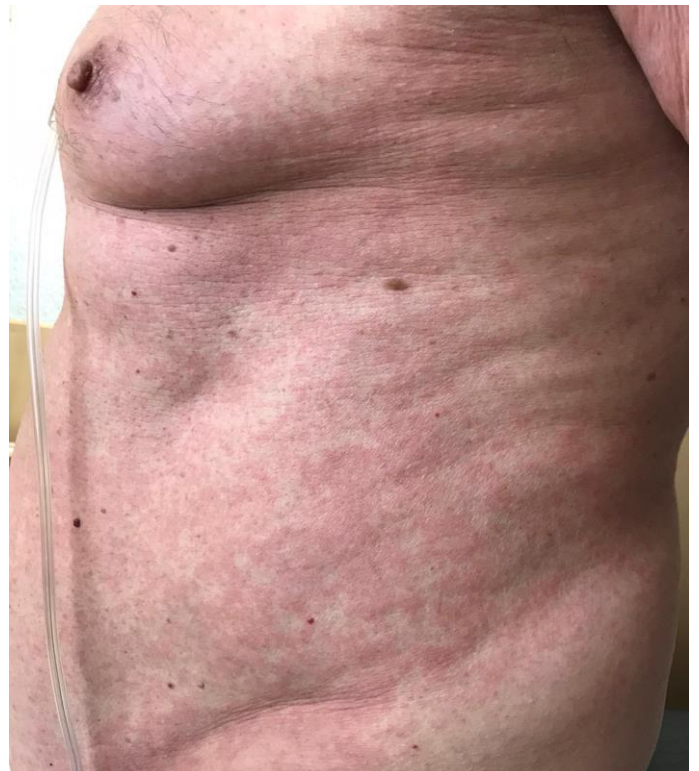

Palmar erythema



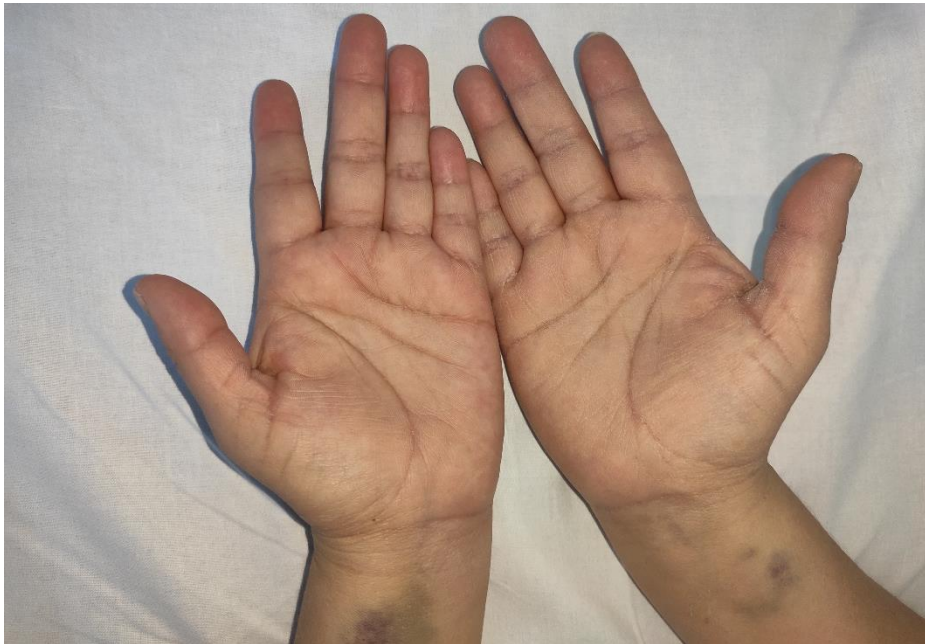

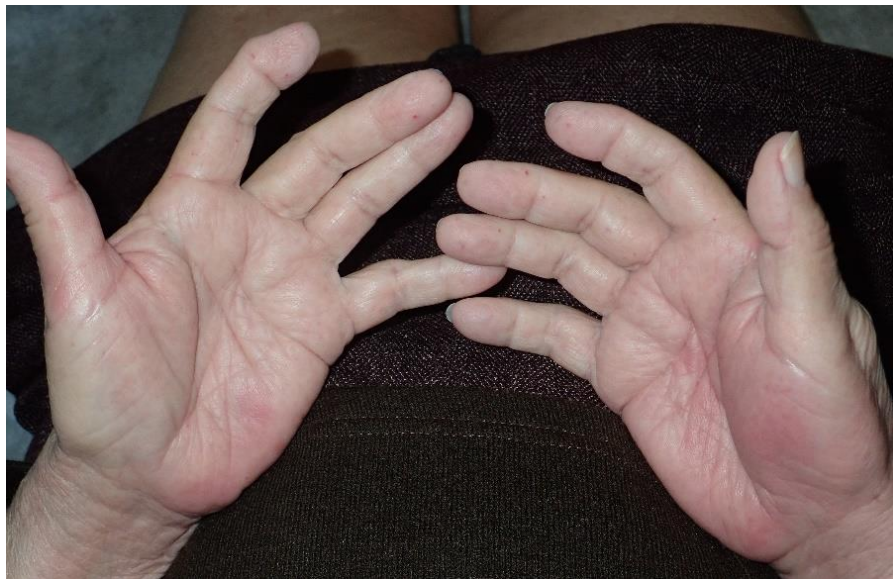

Enanthem



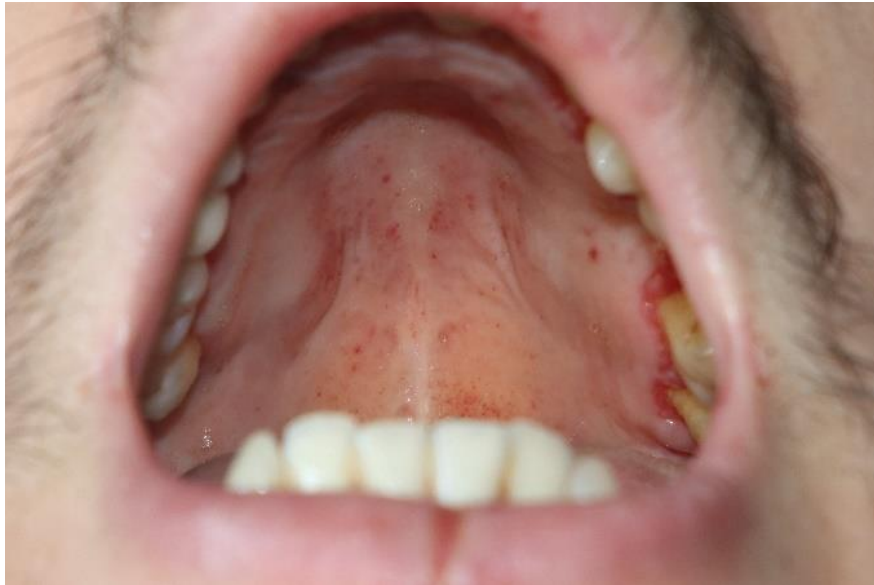

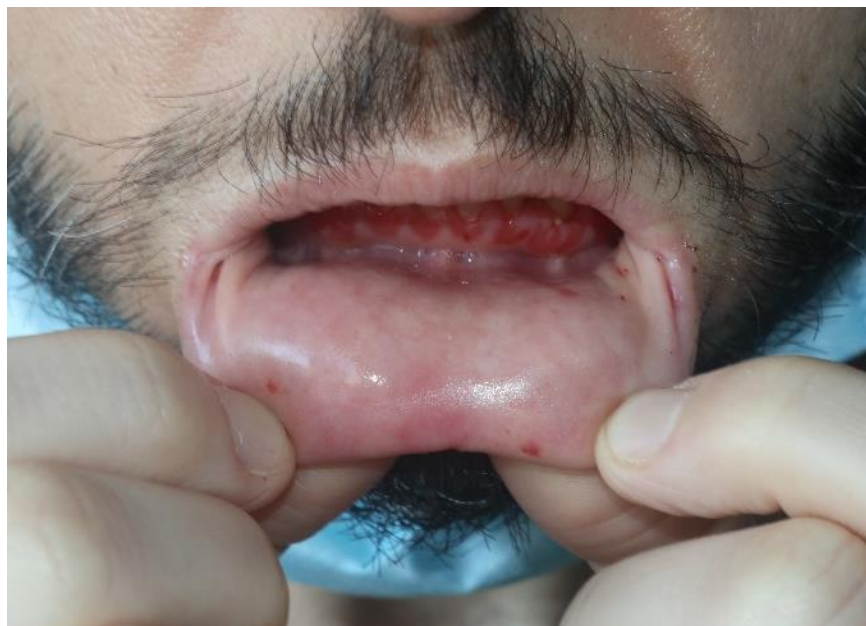

Maculopapular eruption – Suspected cases

Pytirisias rosea-like









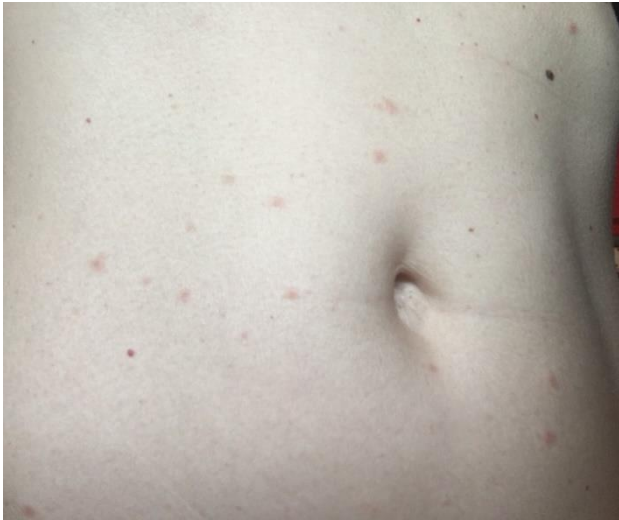

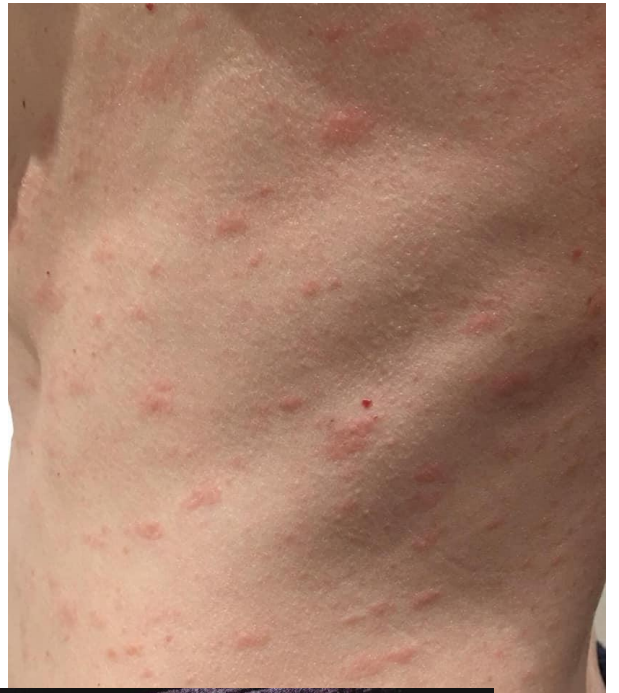

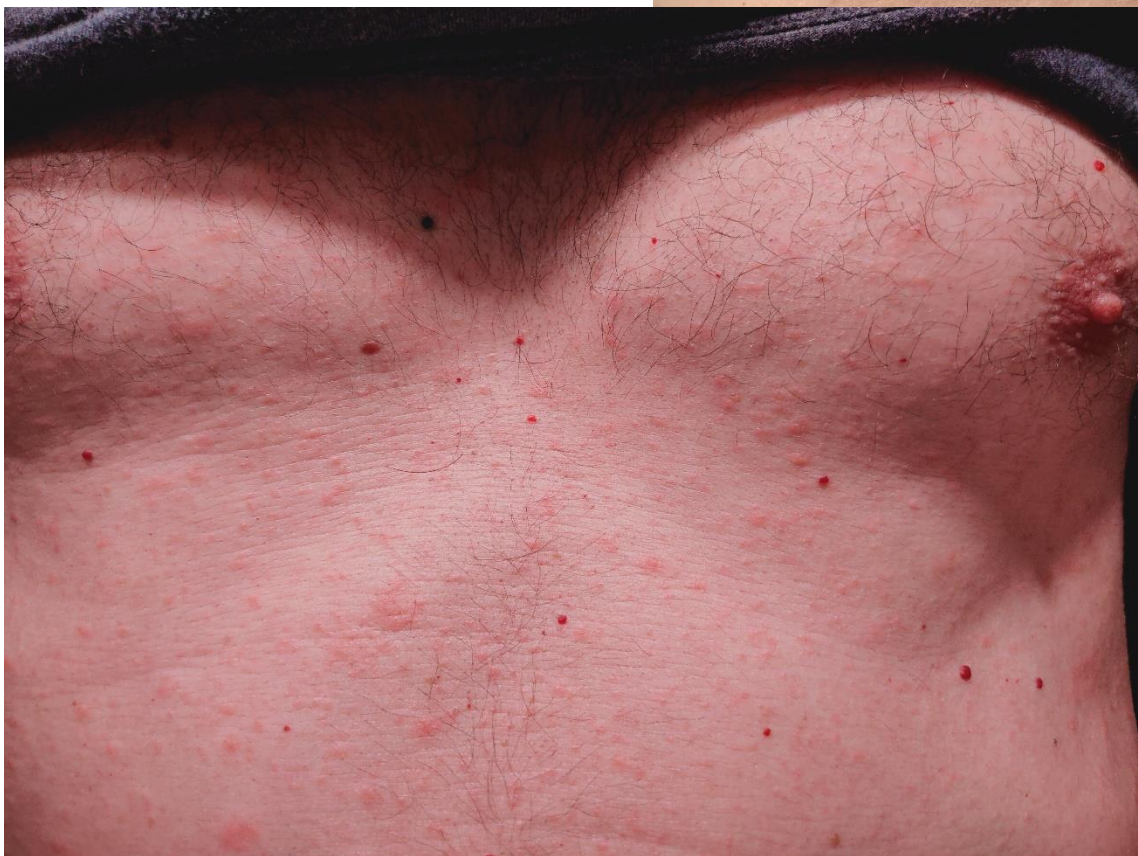

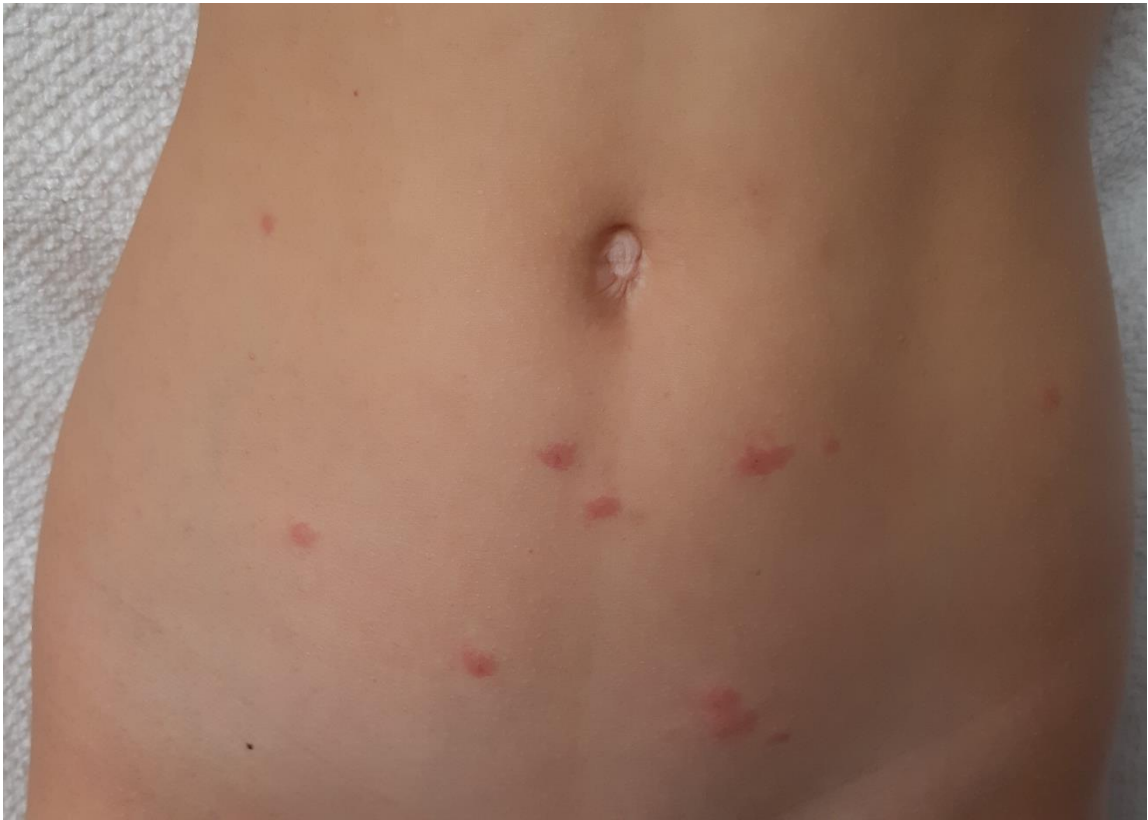

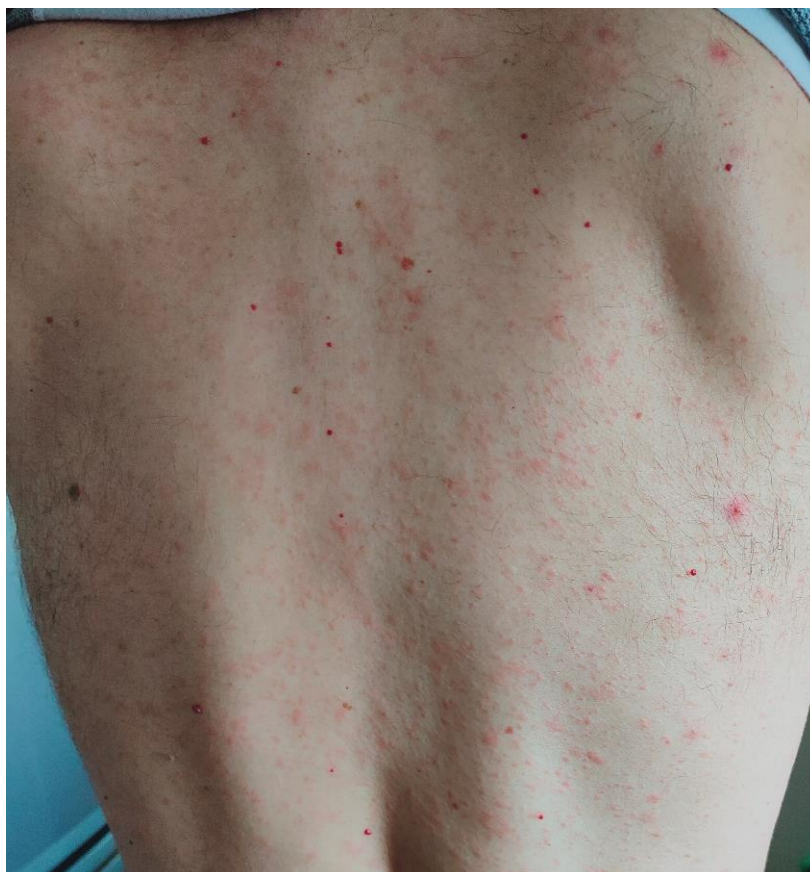

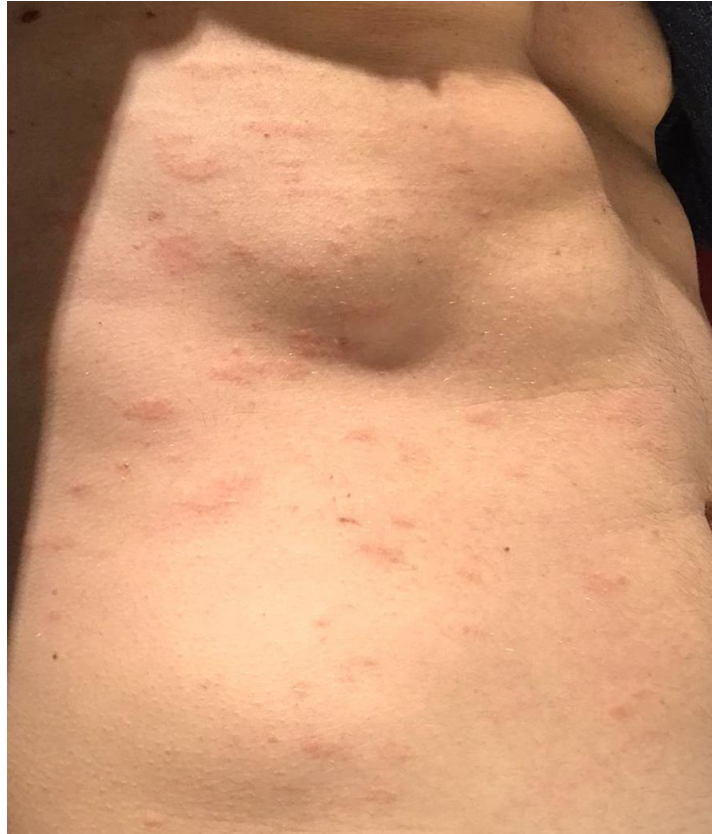

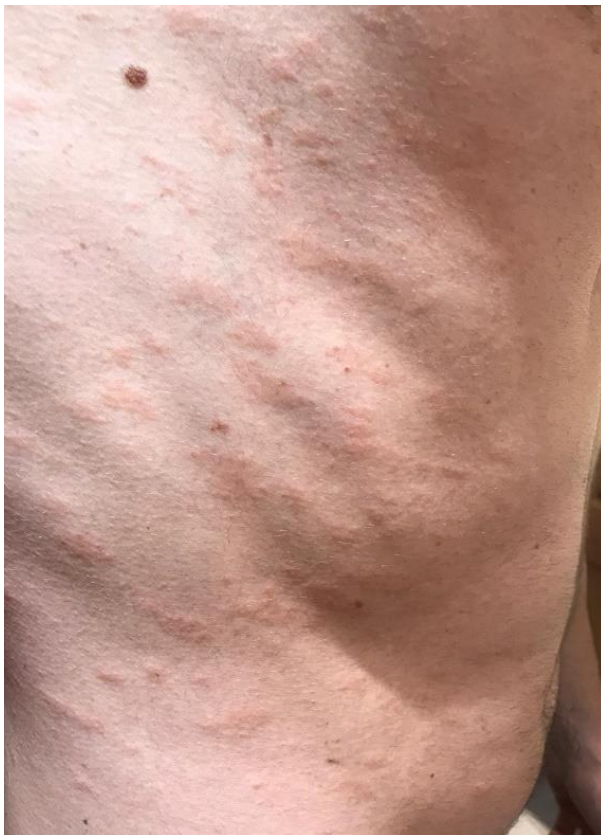

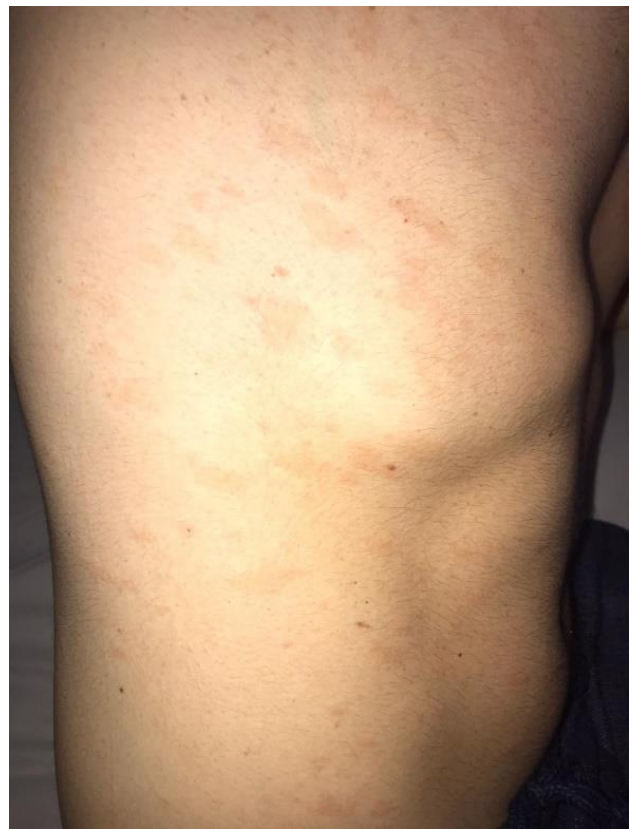

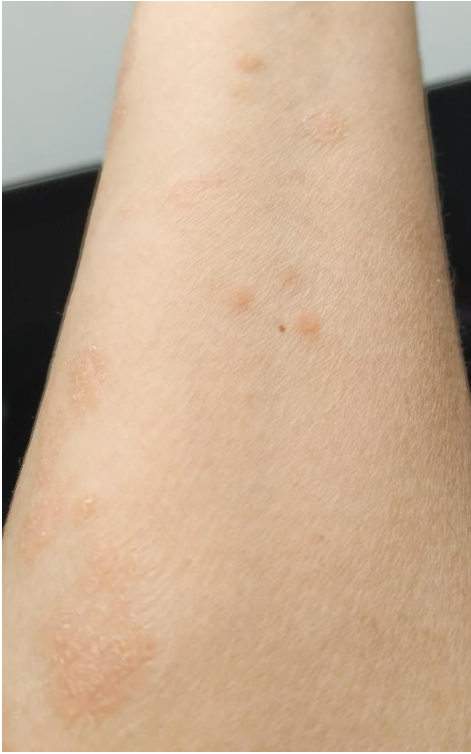

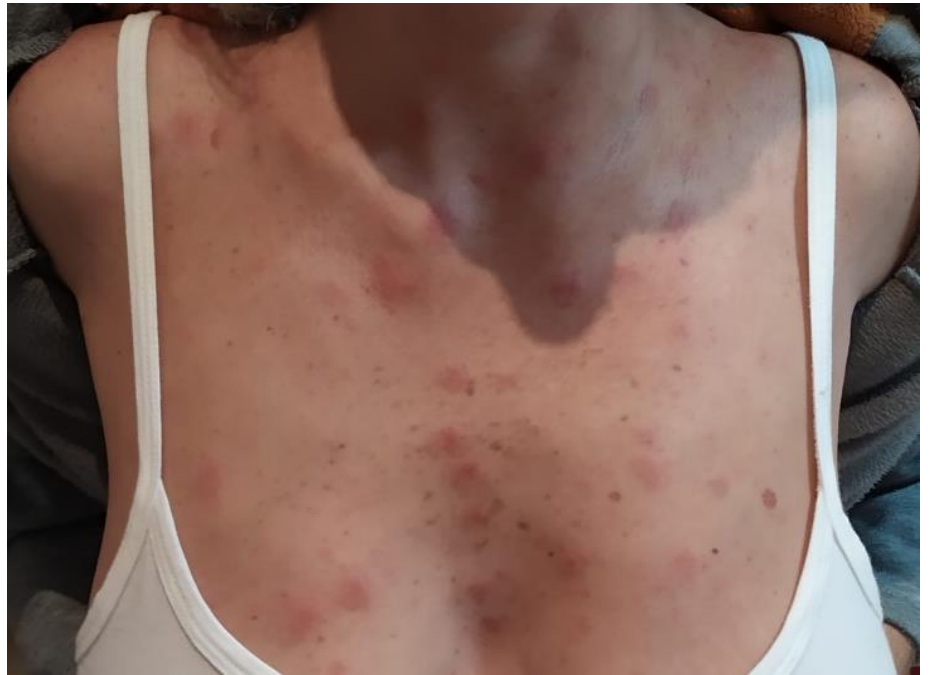

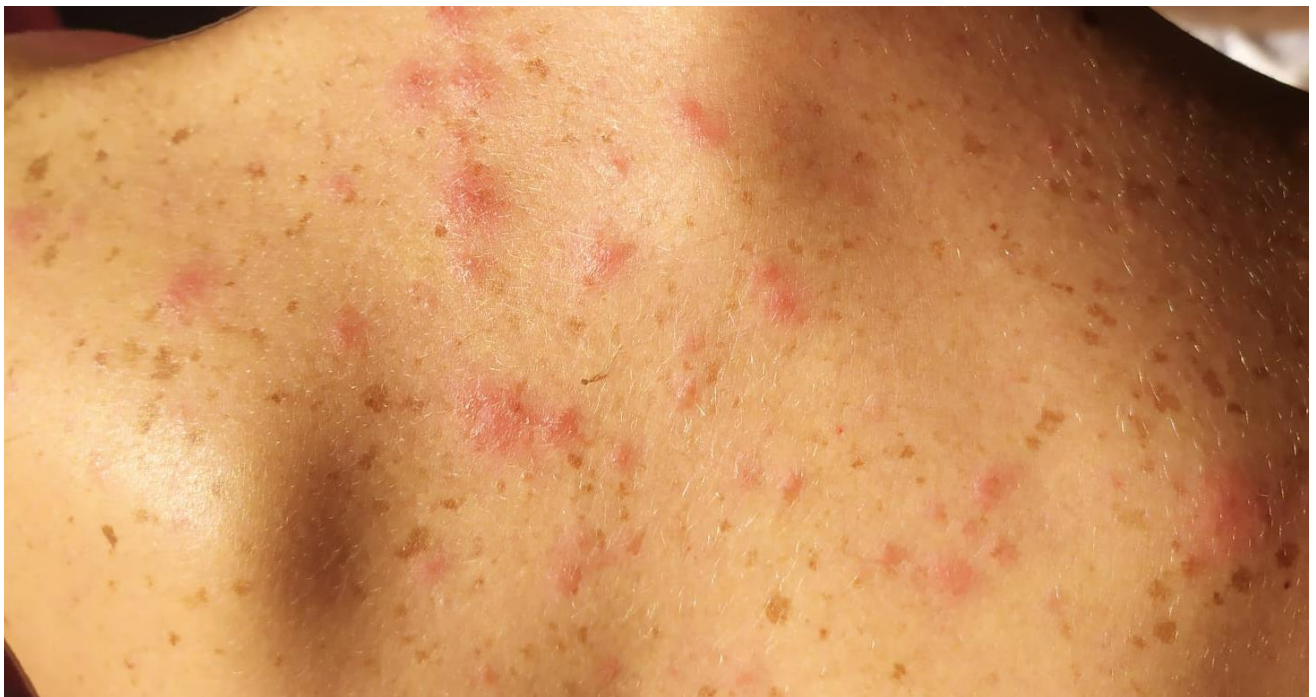

Perifollicular eruption





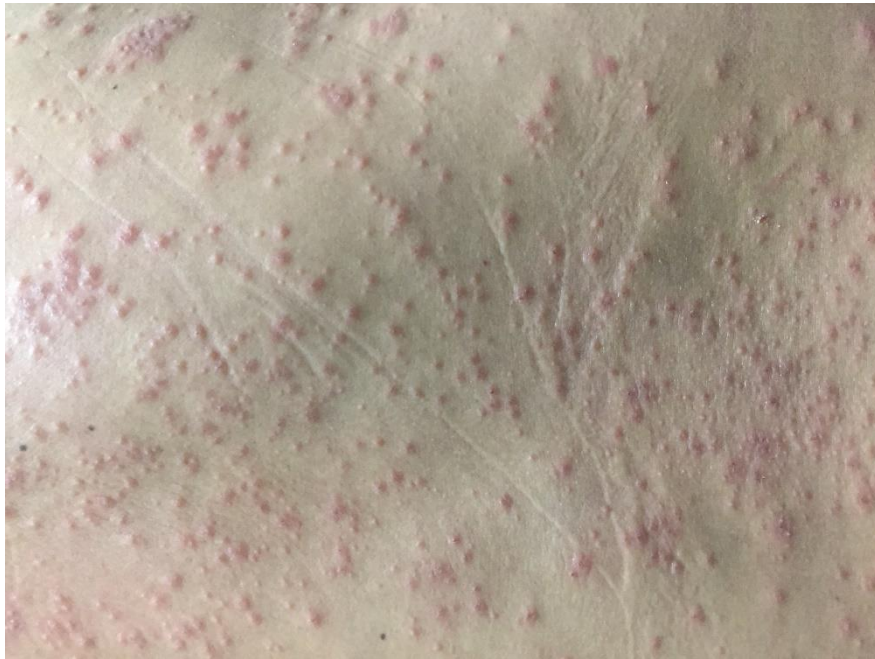

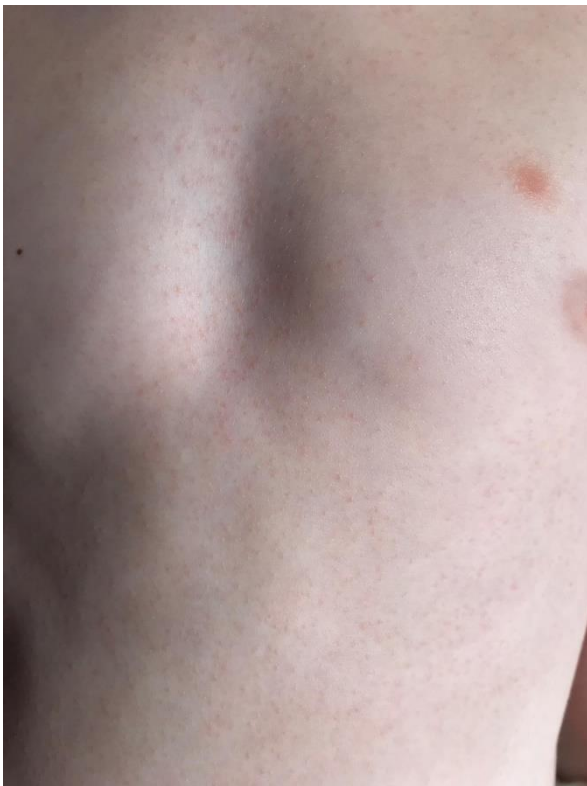

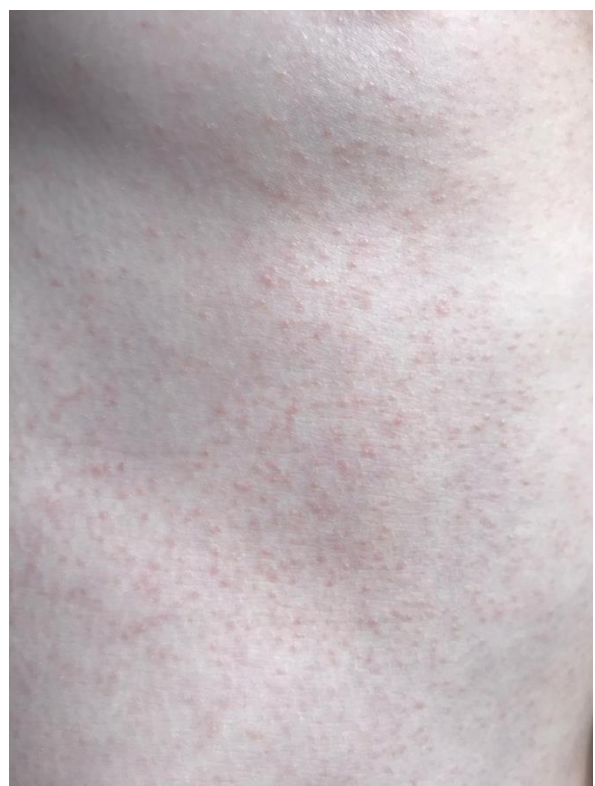

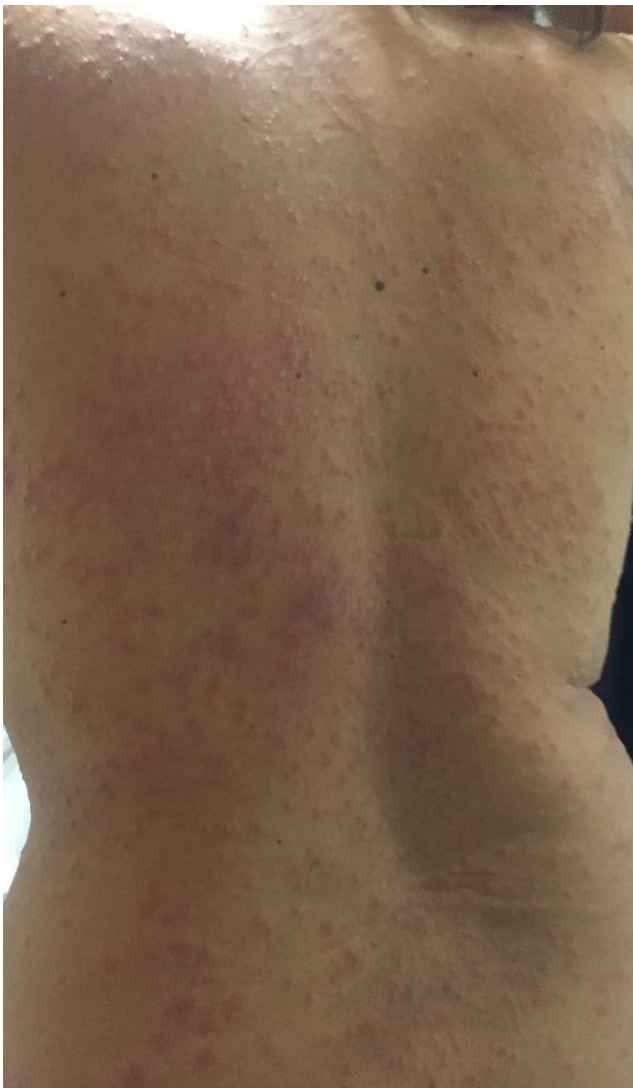

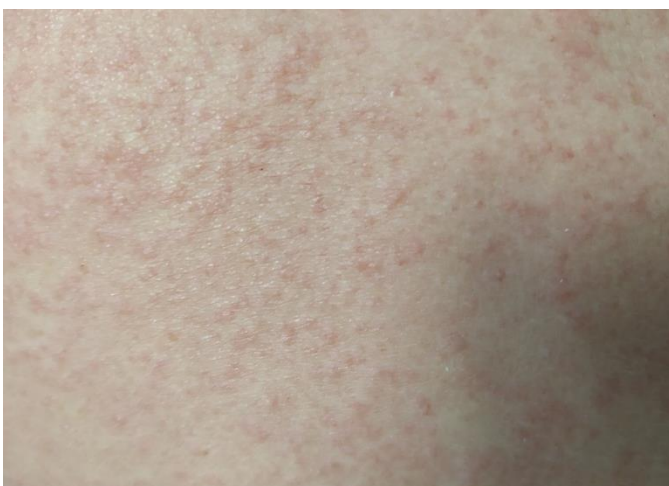

Erythema multiforme-like







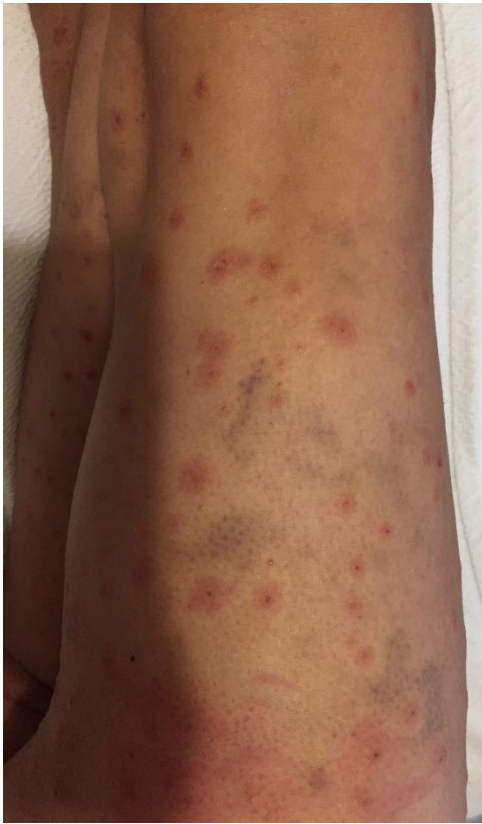

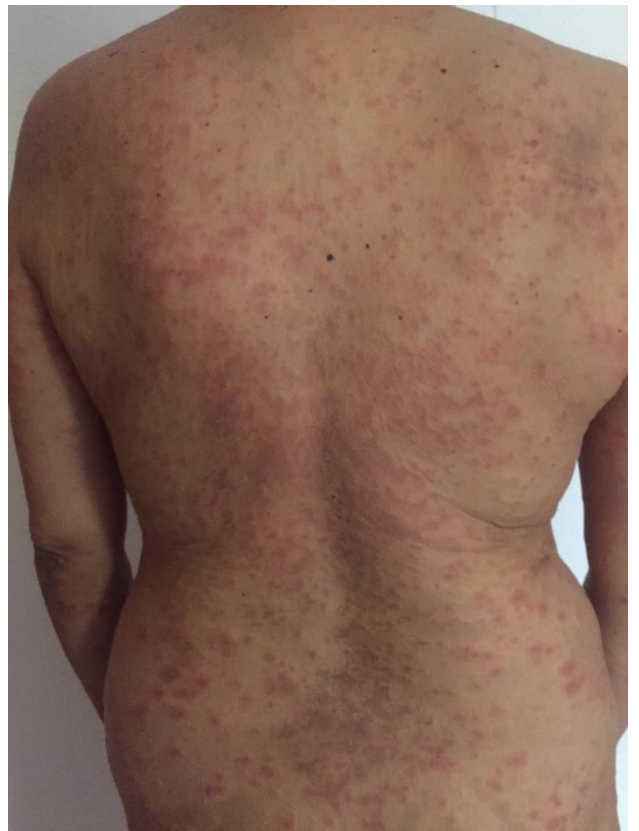

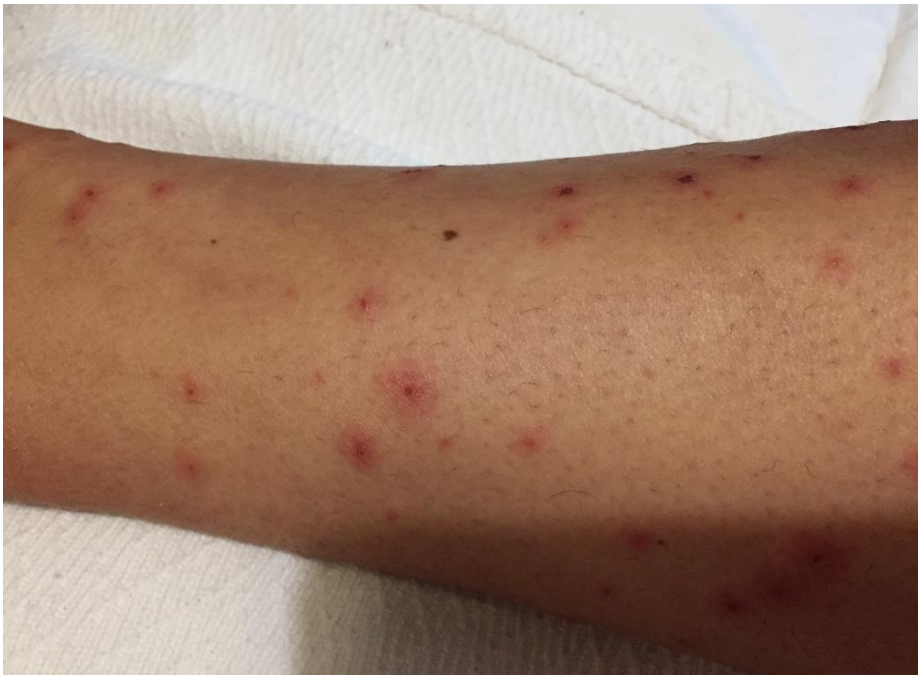

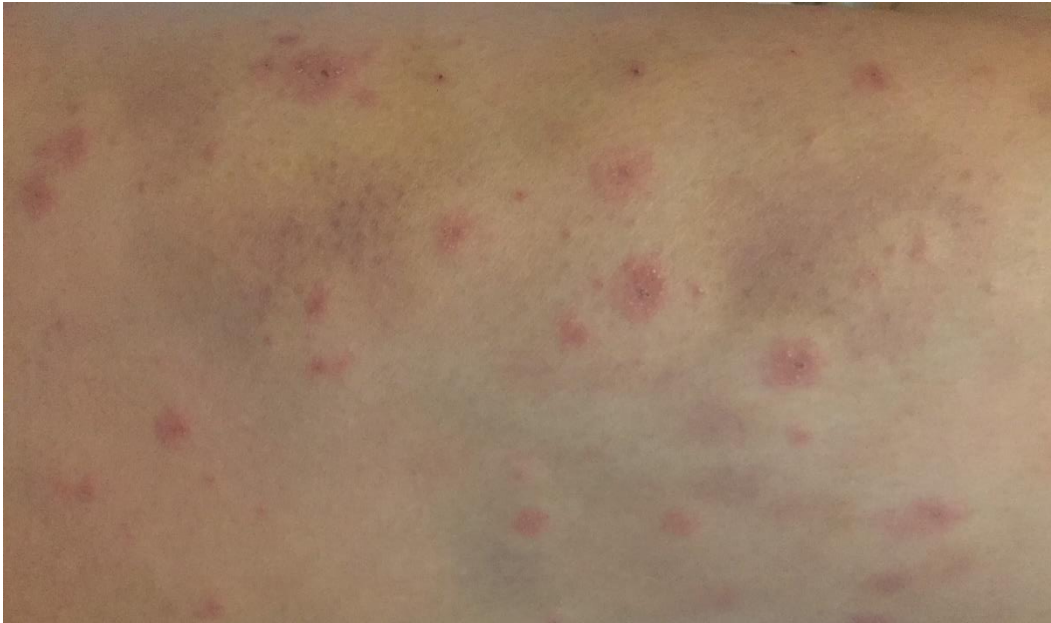

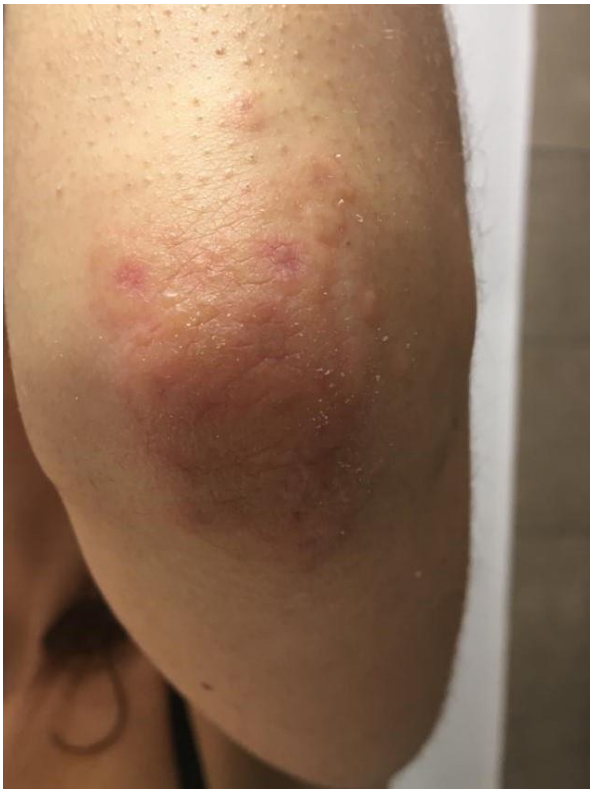

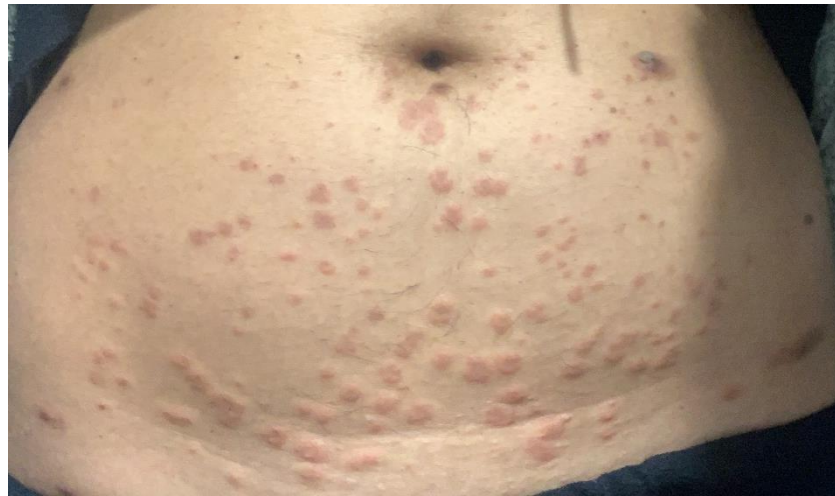

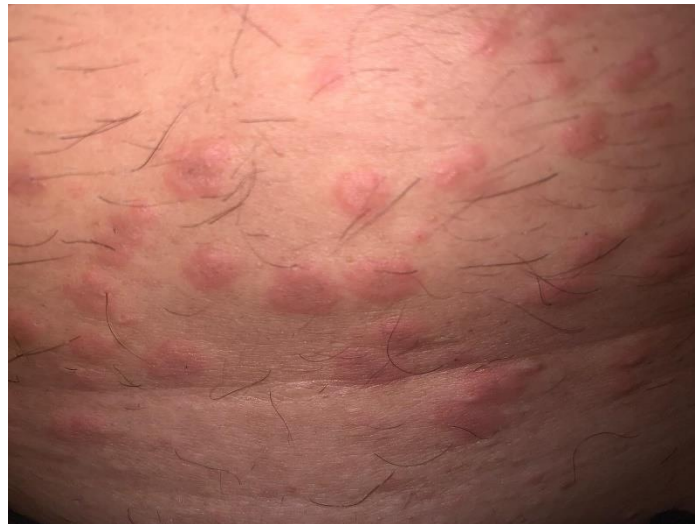

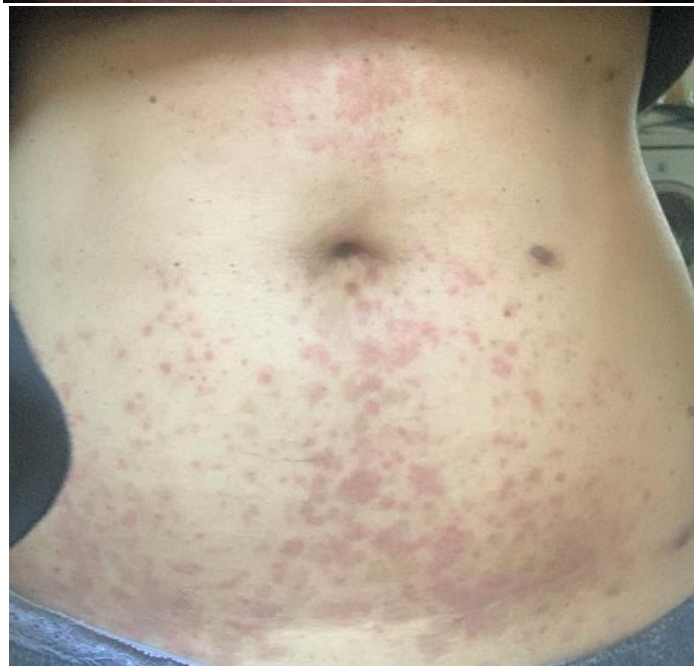

Pseudovesicular or resembling erythema elevatum diutinum







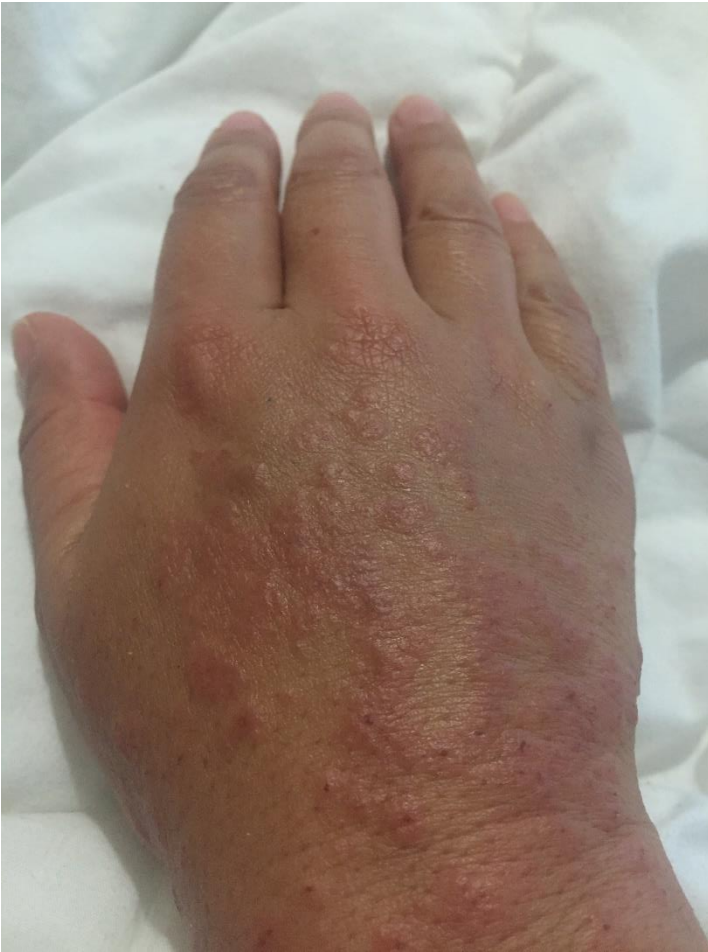

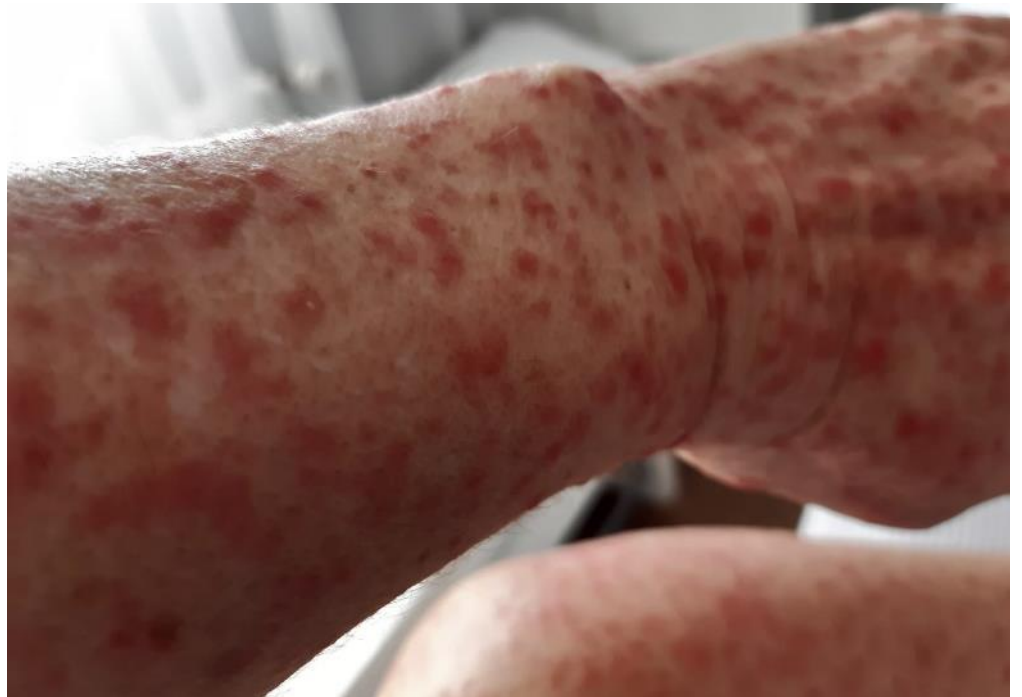

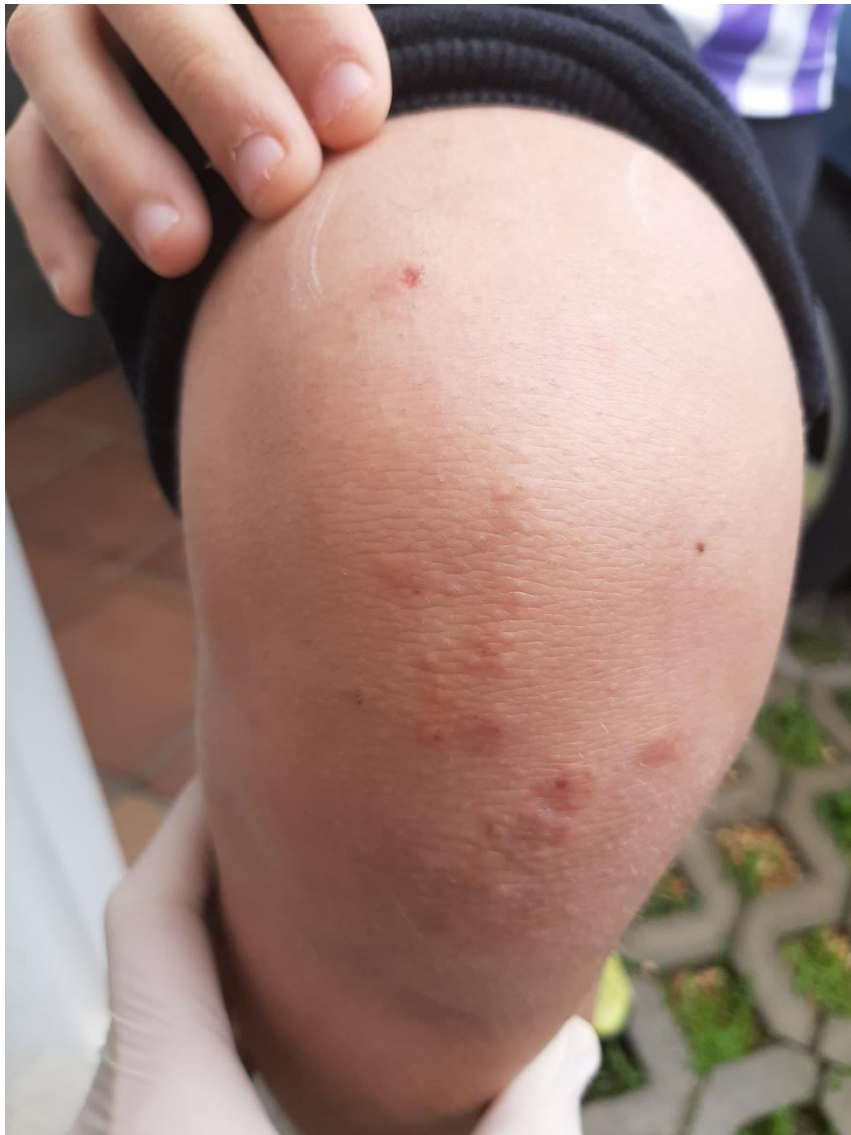

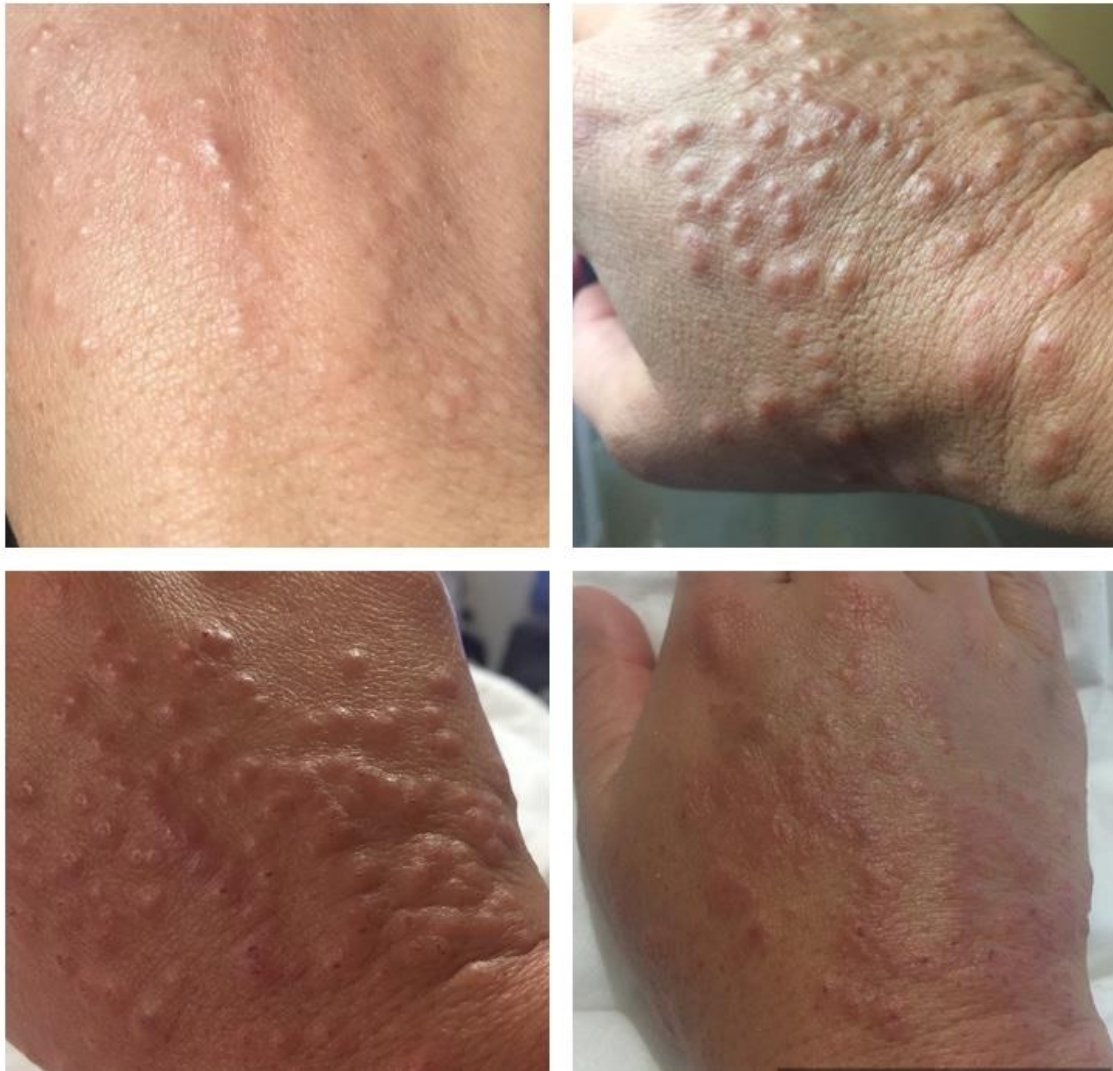

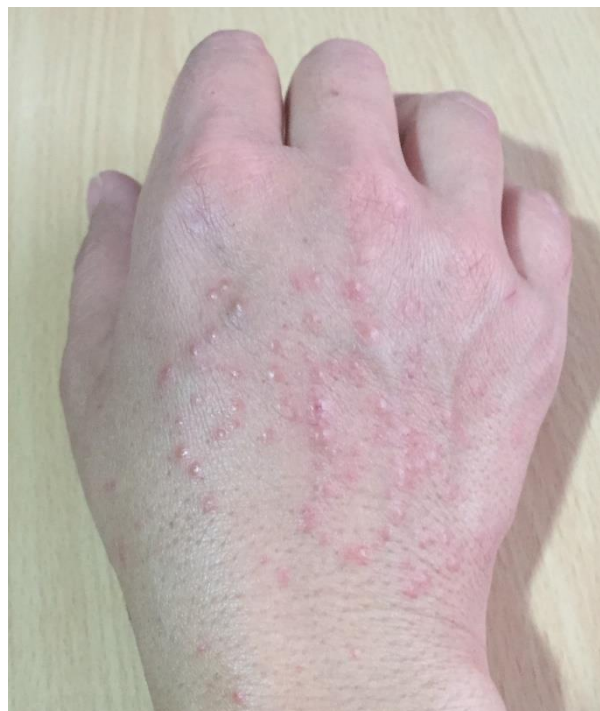

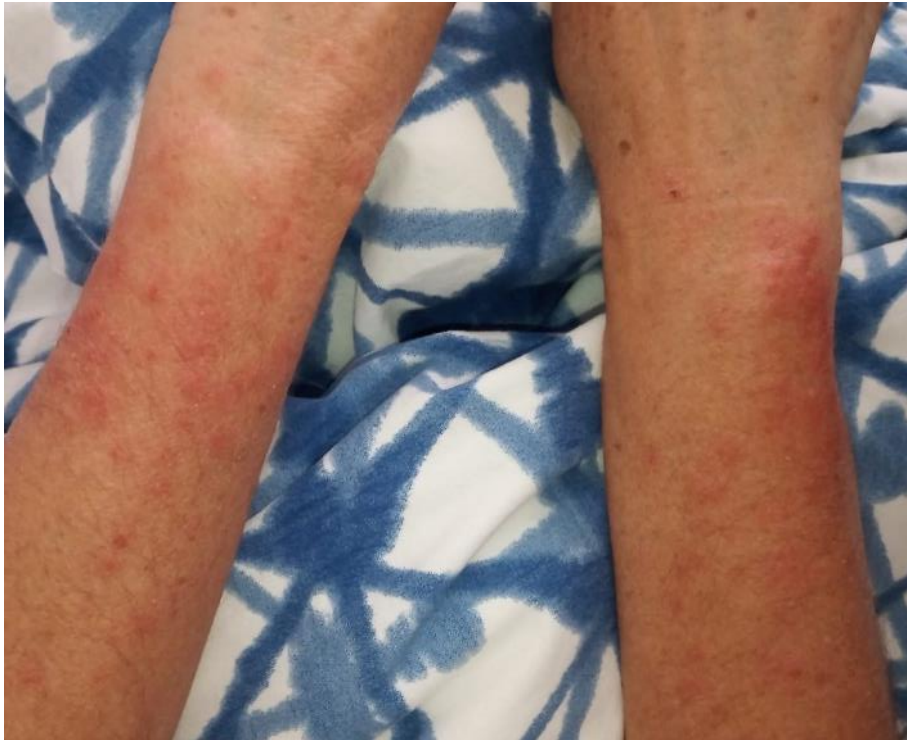

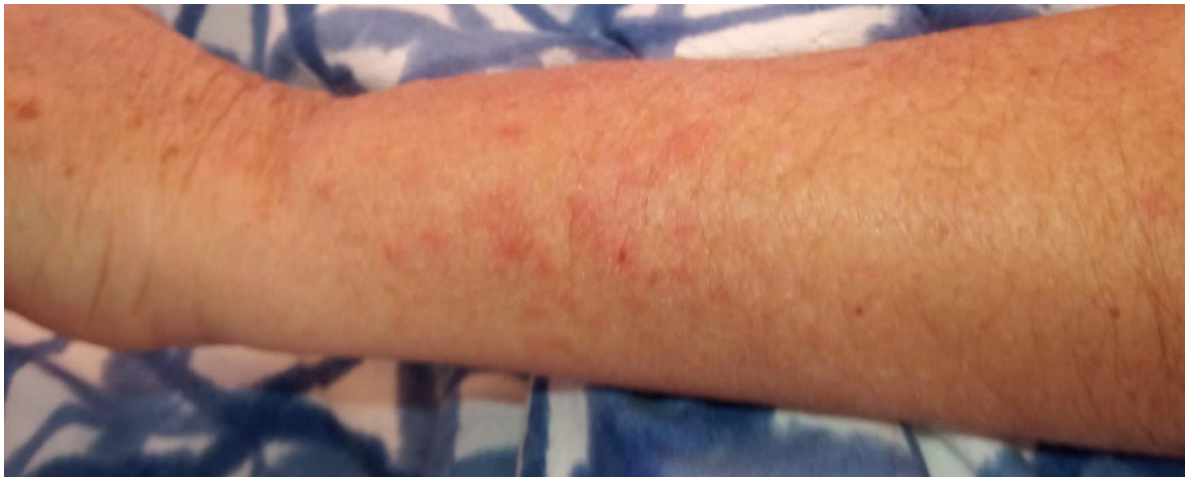

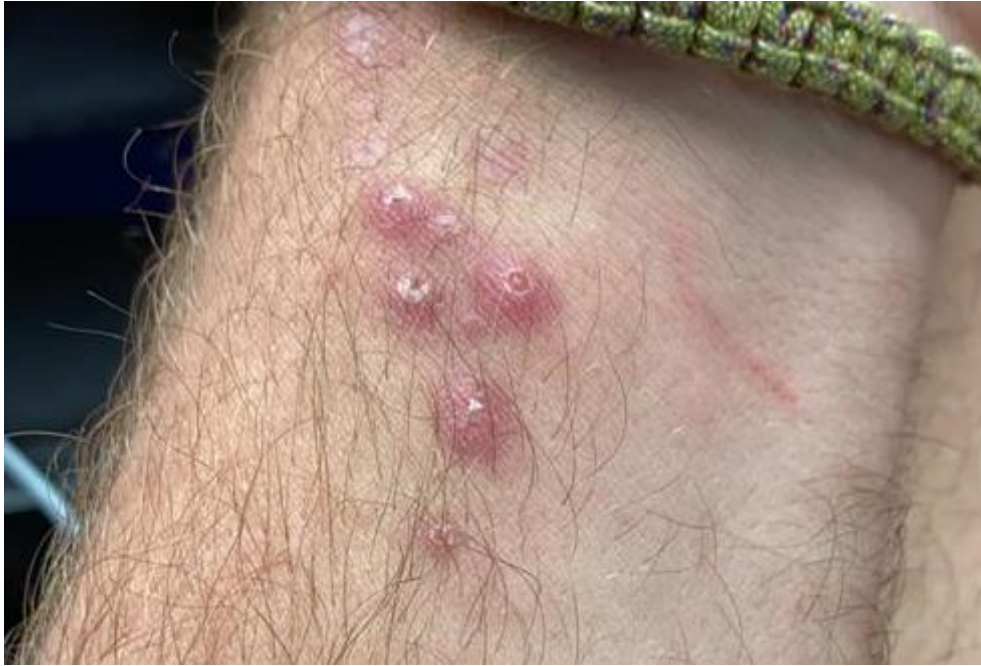

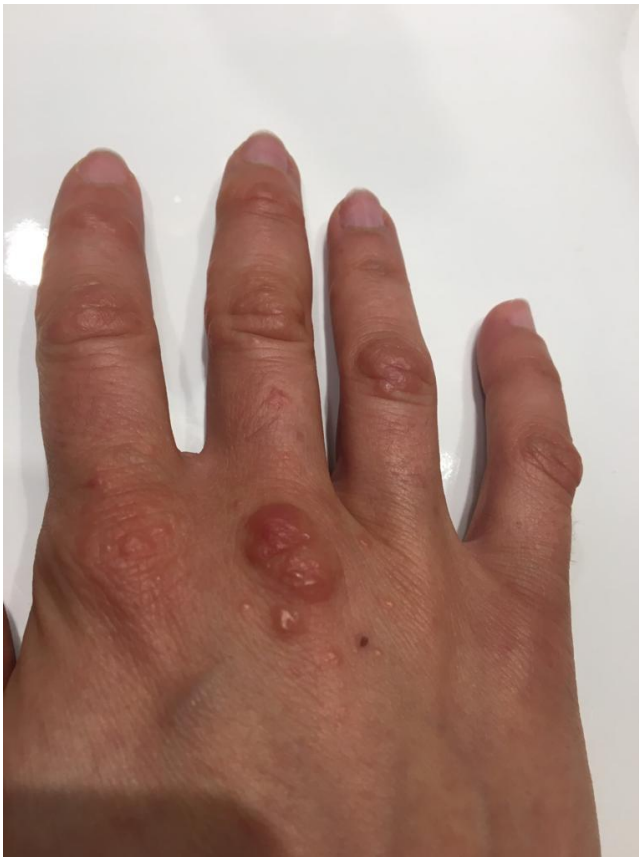

Purpuric eruption



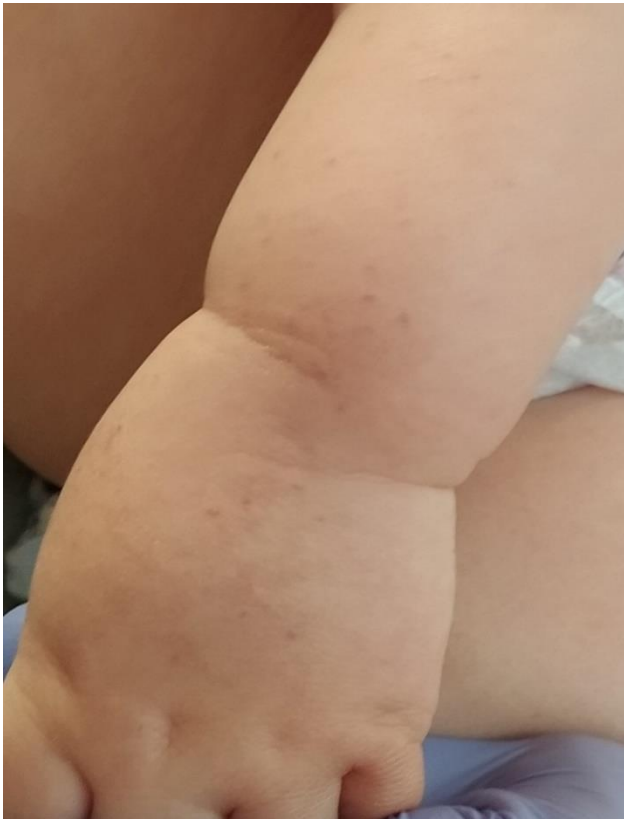

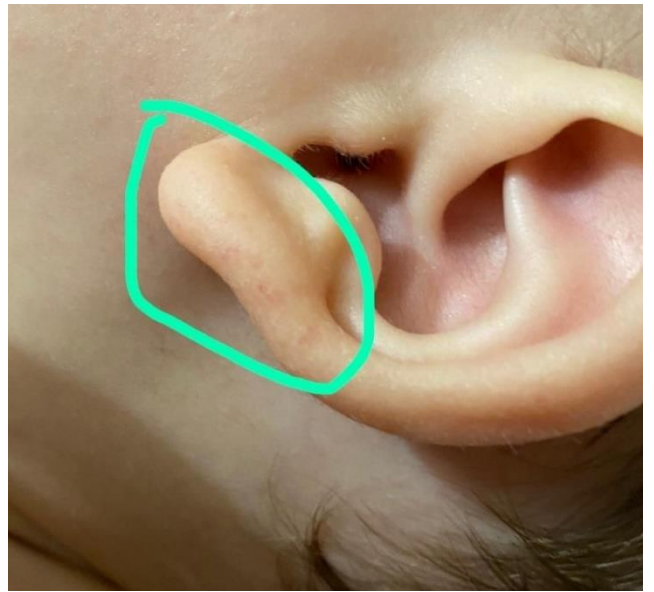

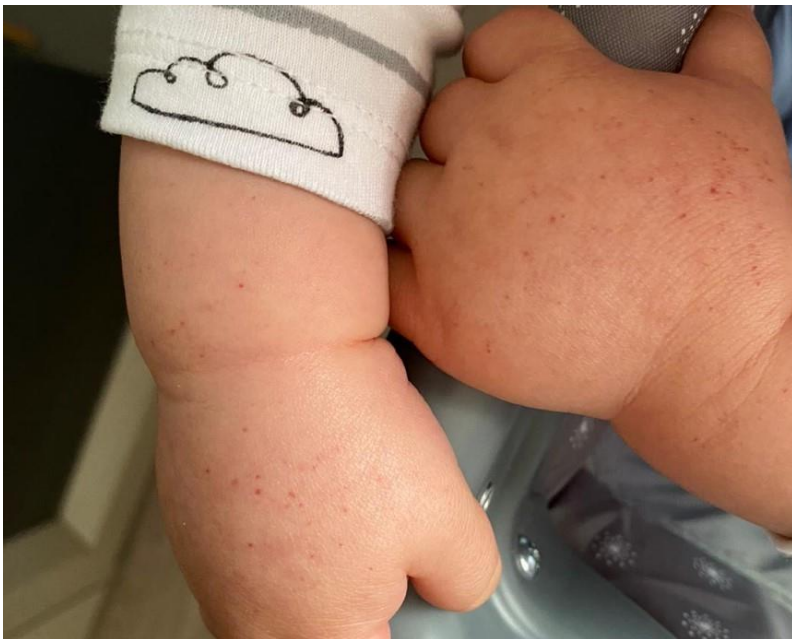

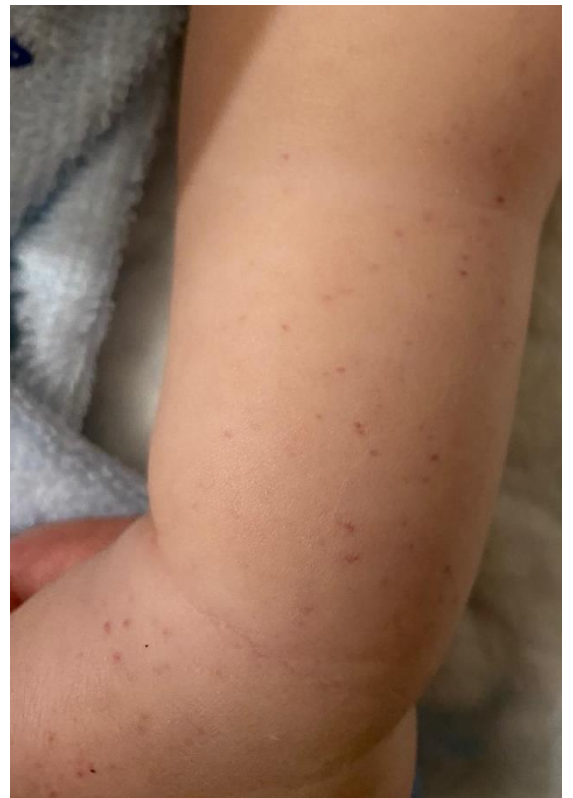

Bilateral axillary purpuric eruption



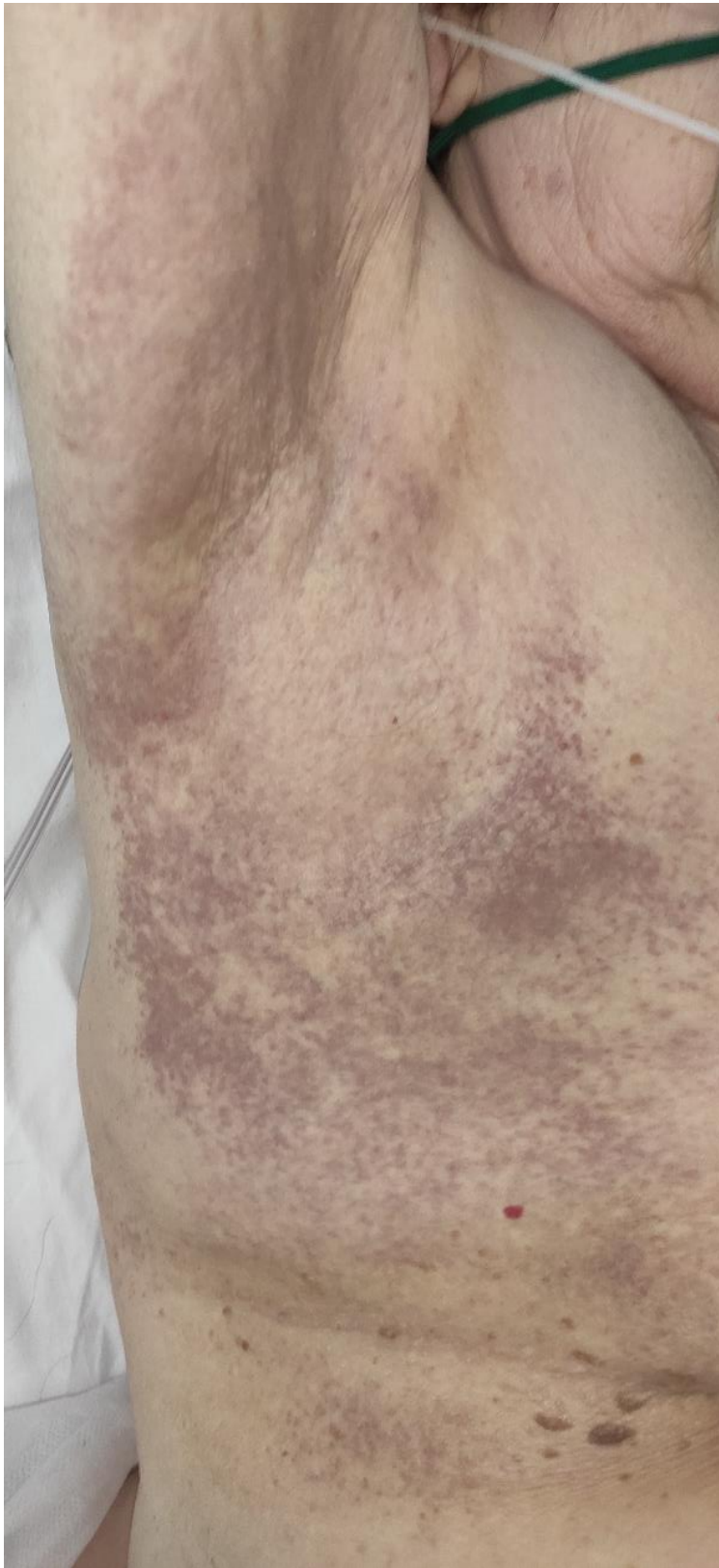

Morbilliform eruptions





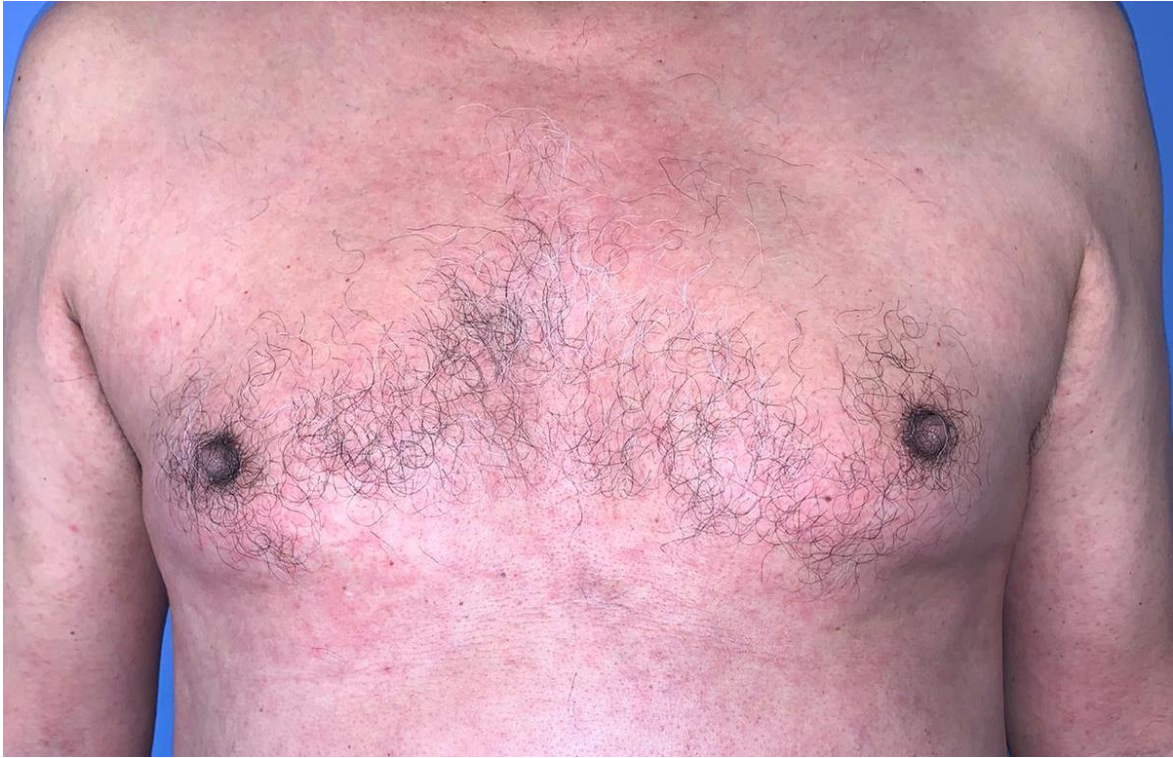

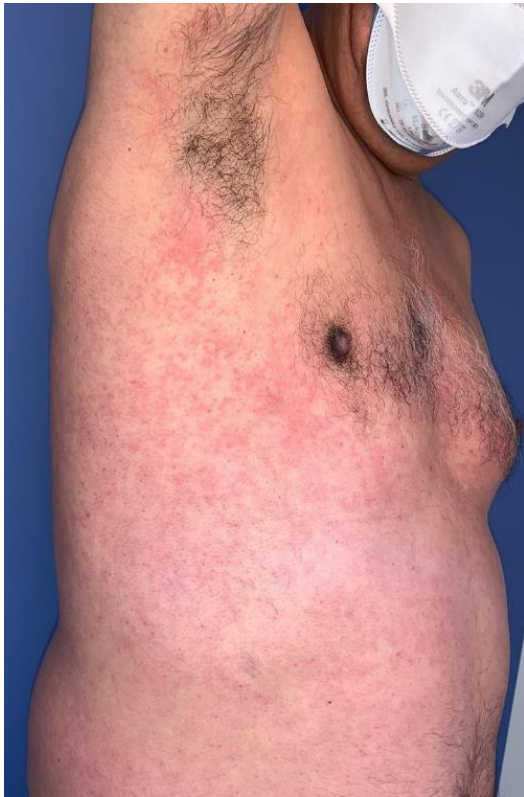

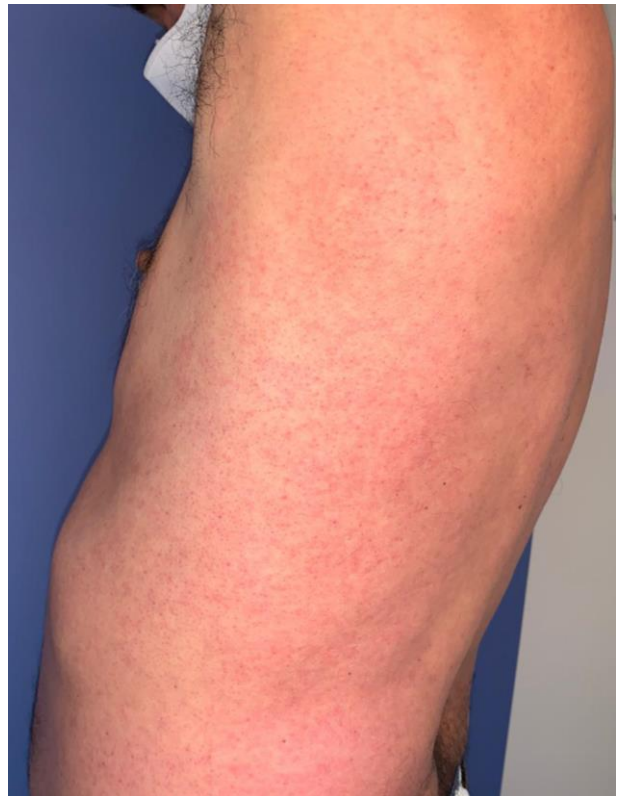

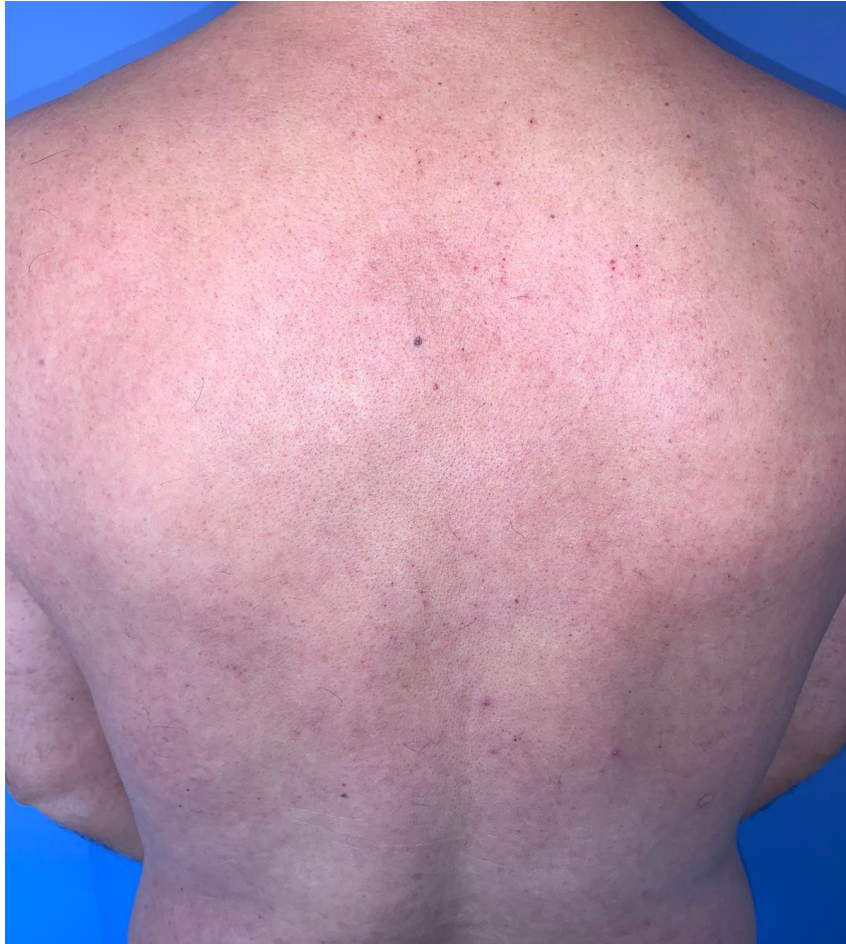

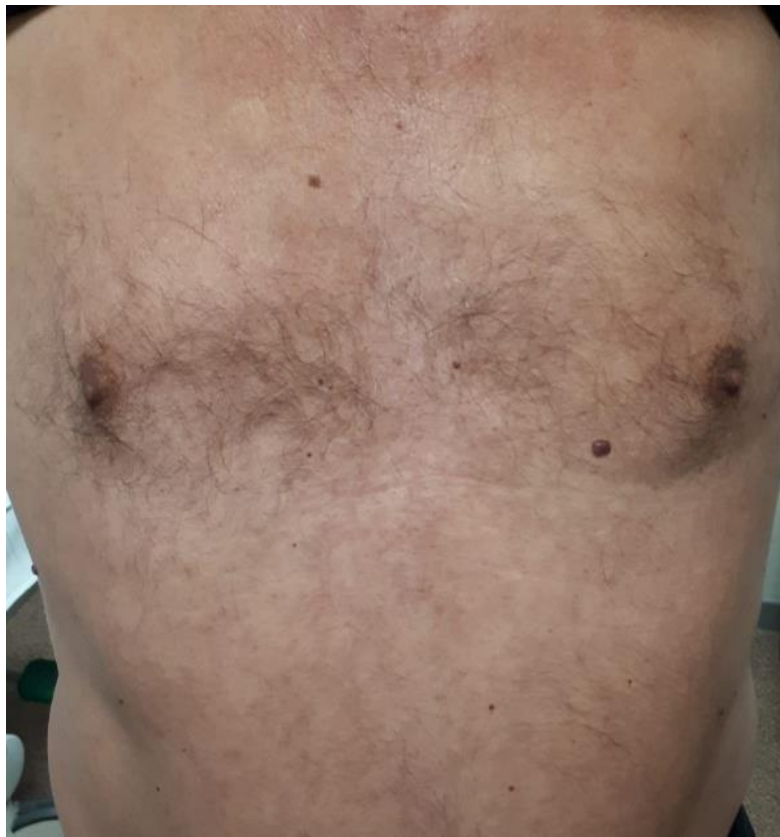

Palmar erythema



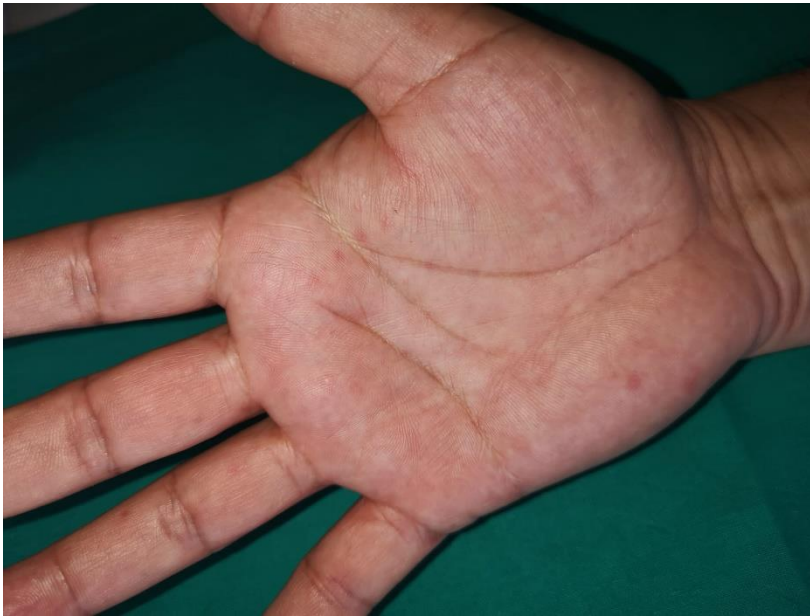

Enanthem

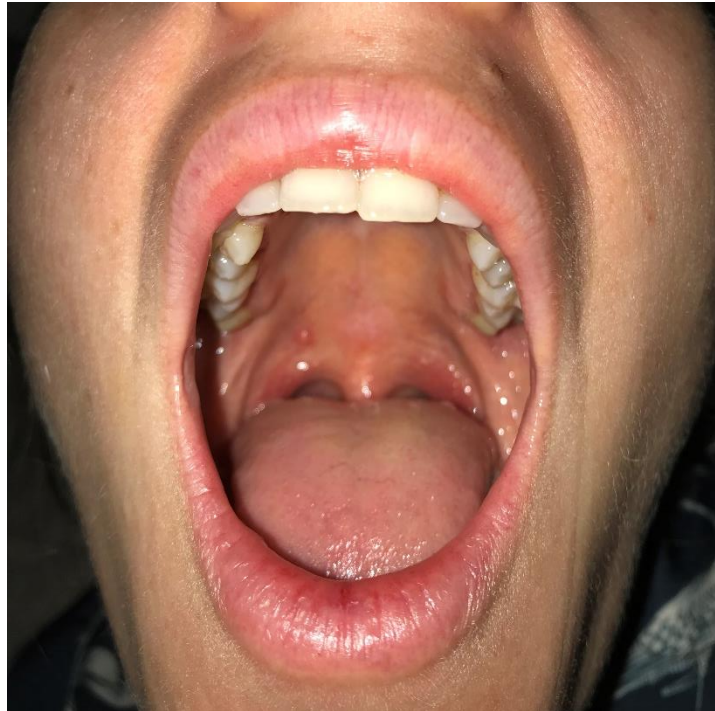

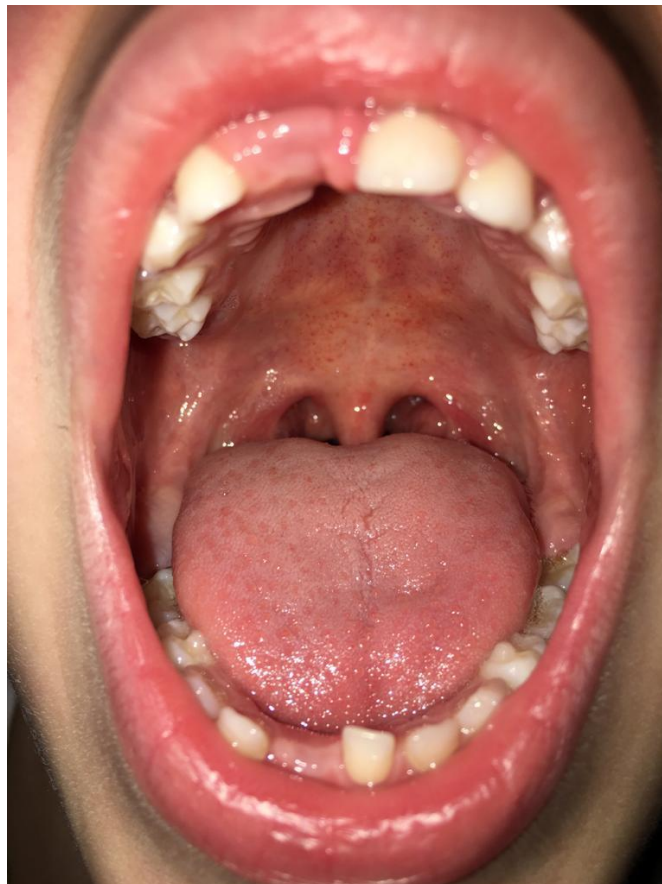

Livedoid or necrotic lesions - Confirmed cases



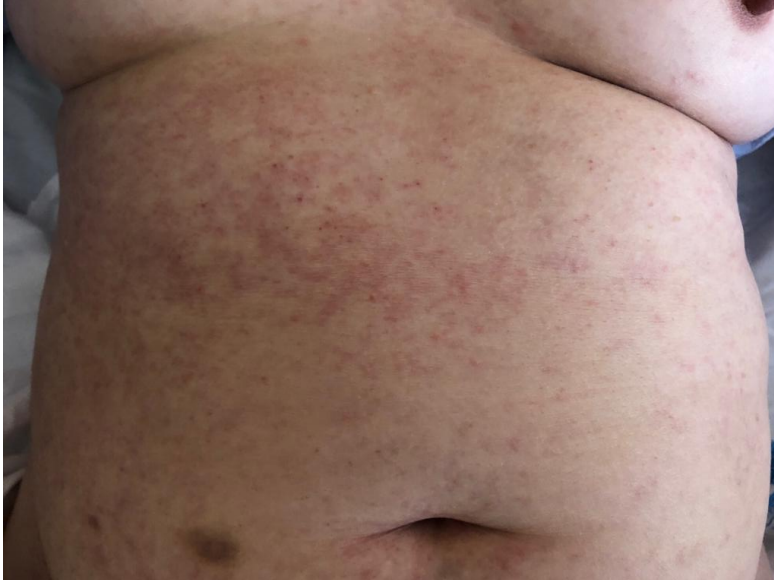

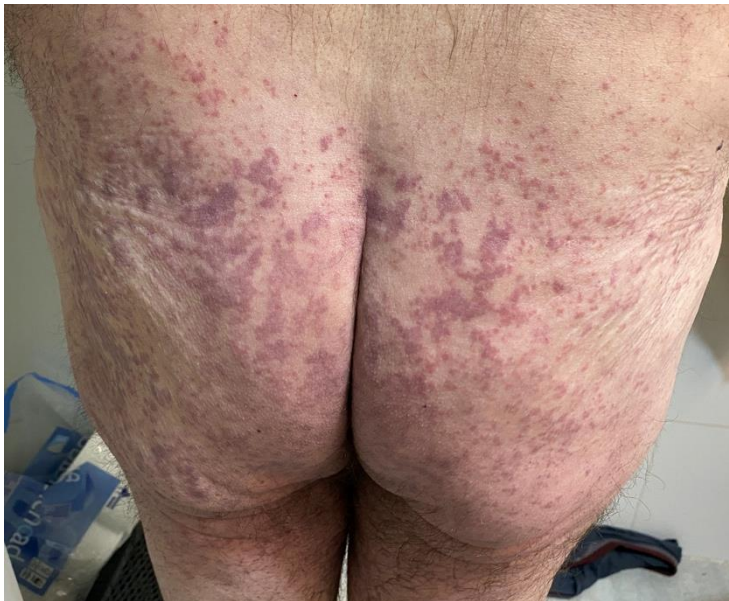

use is forbidden







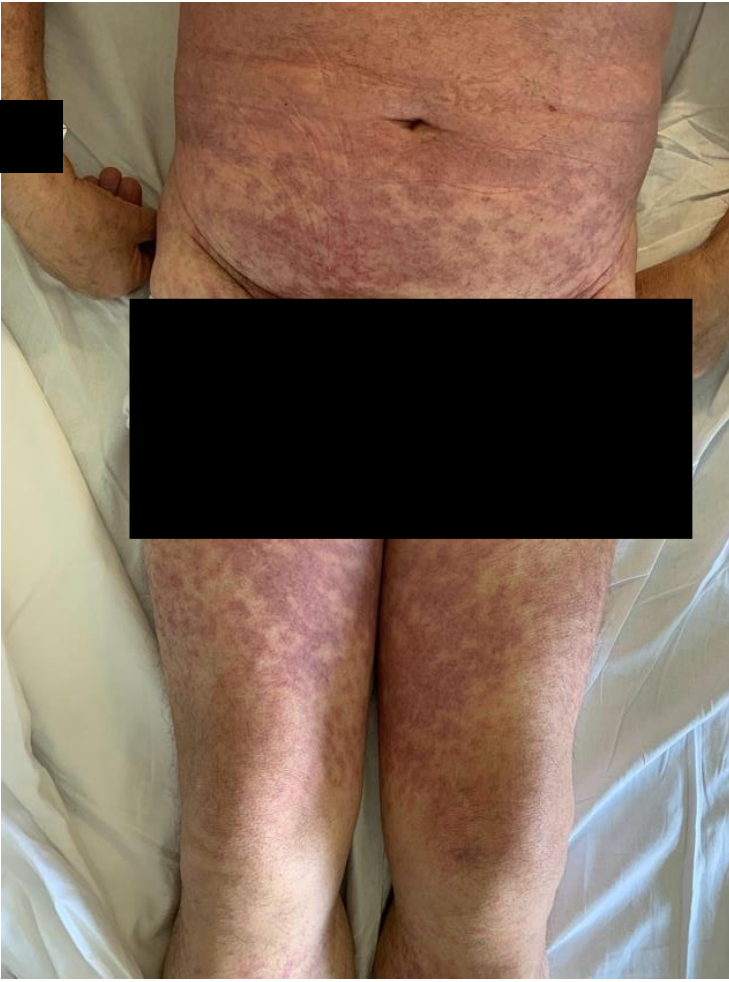

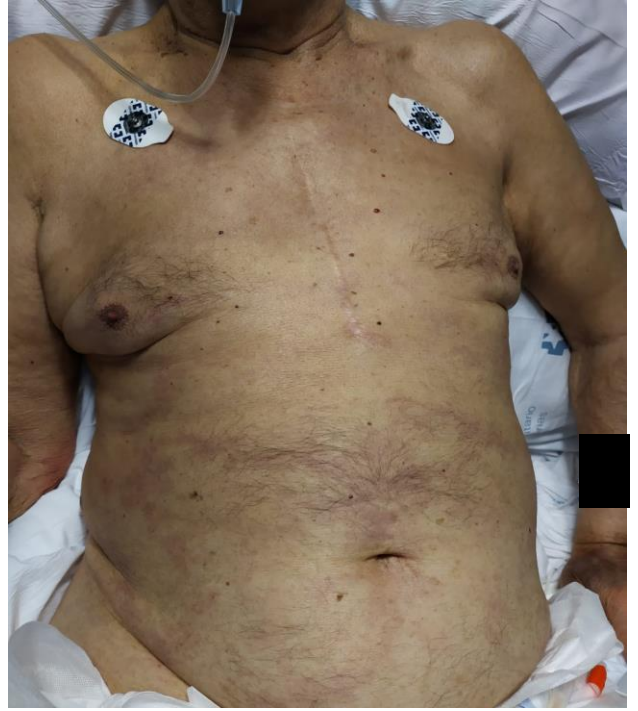

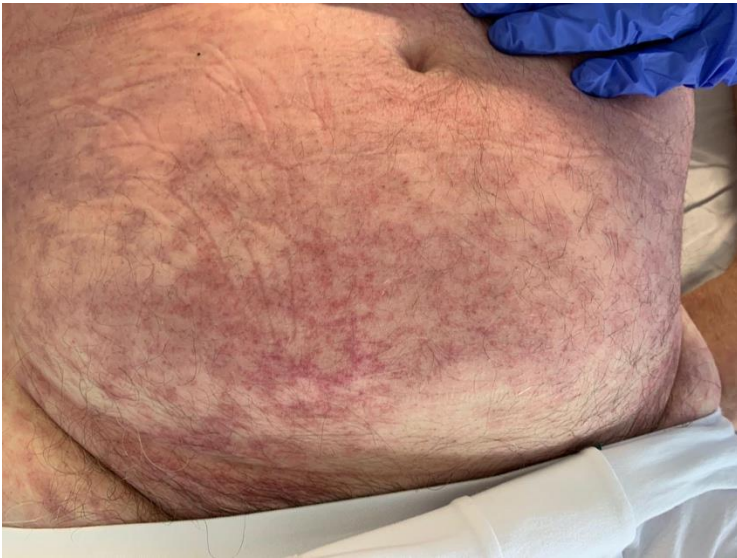

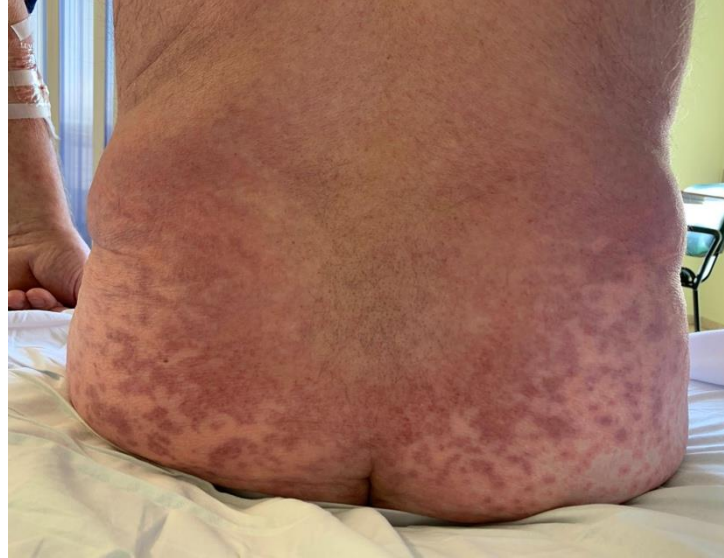

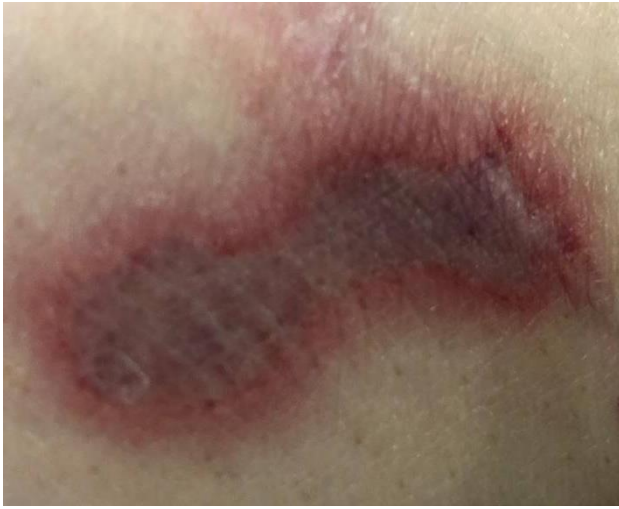

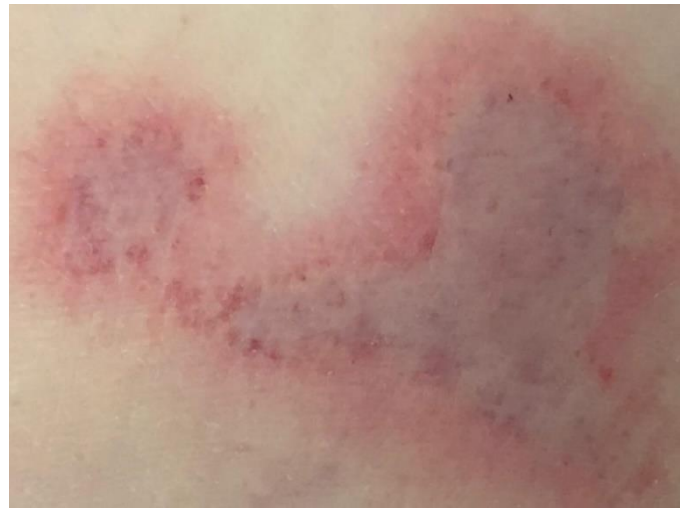

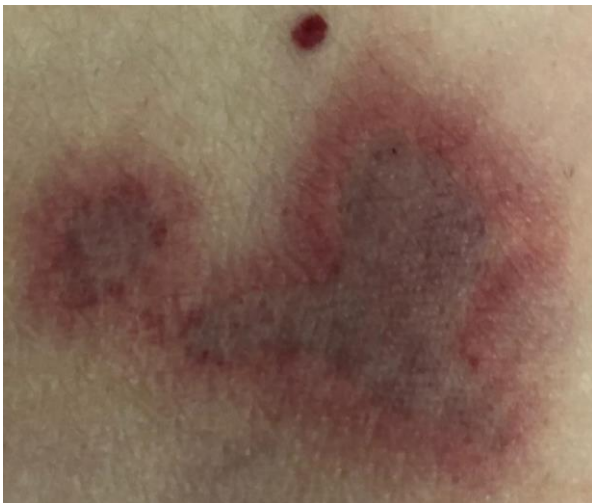

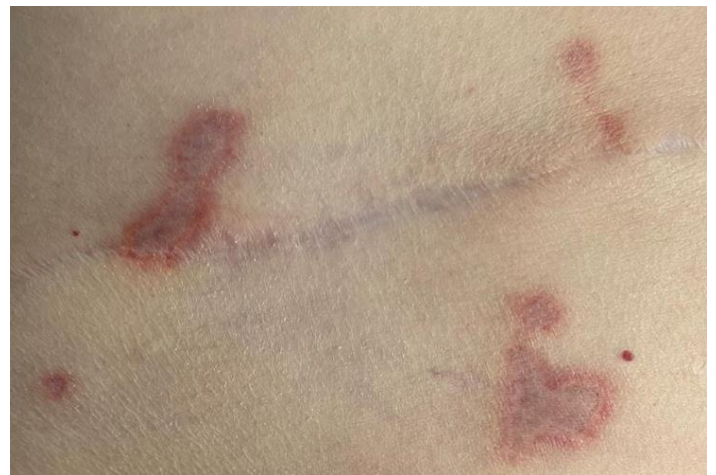

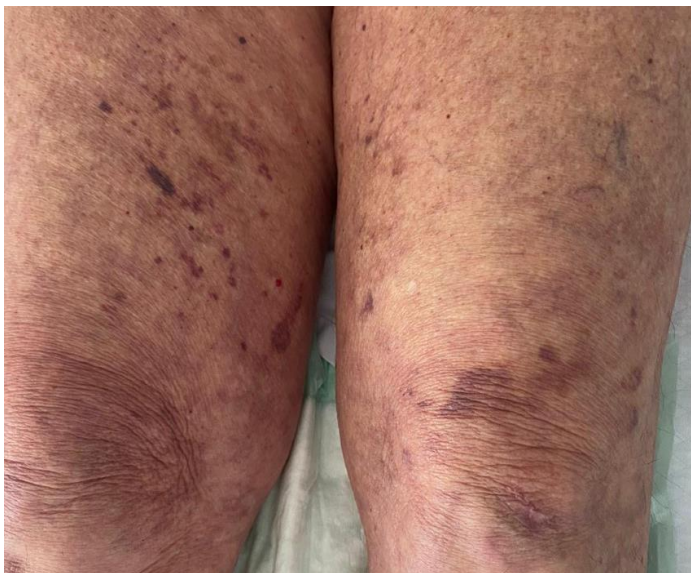

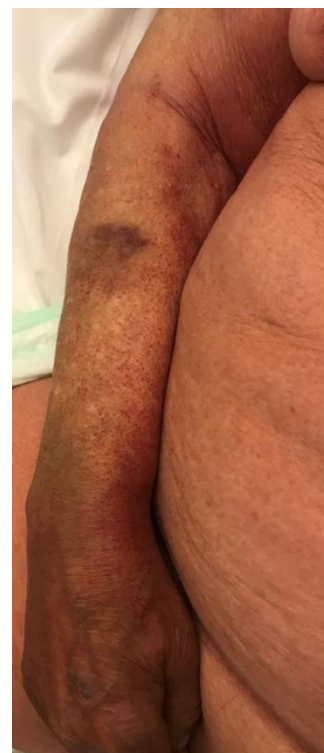

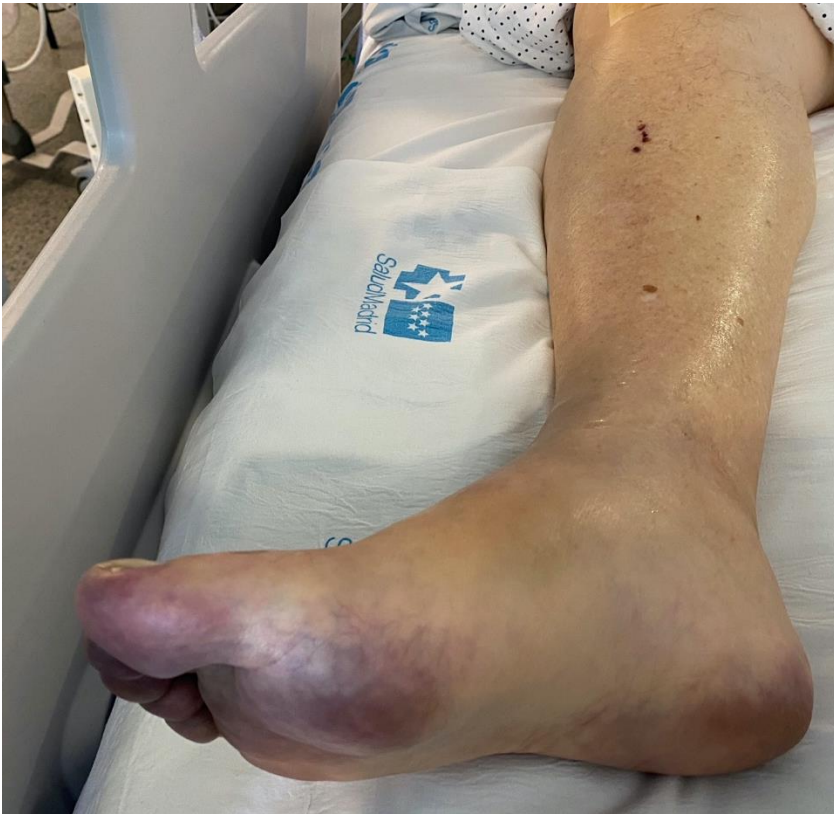

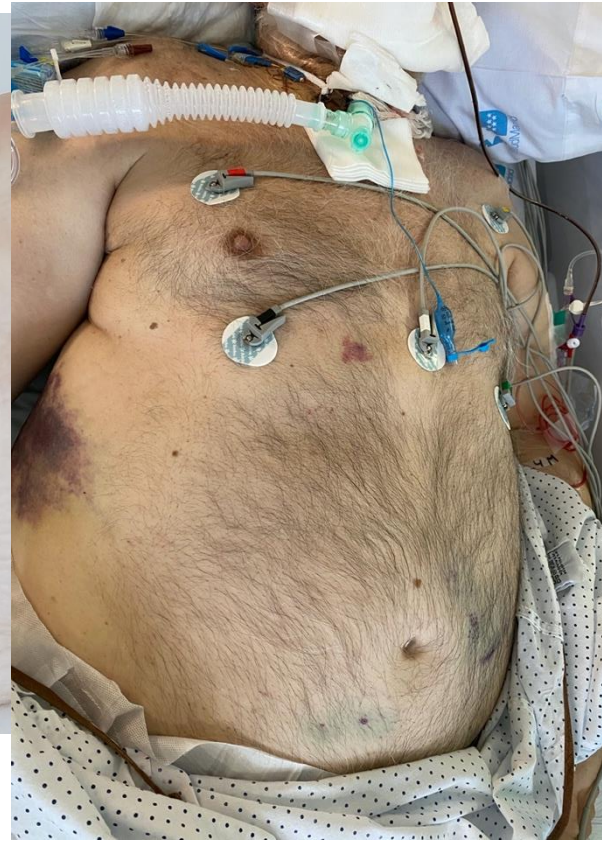

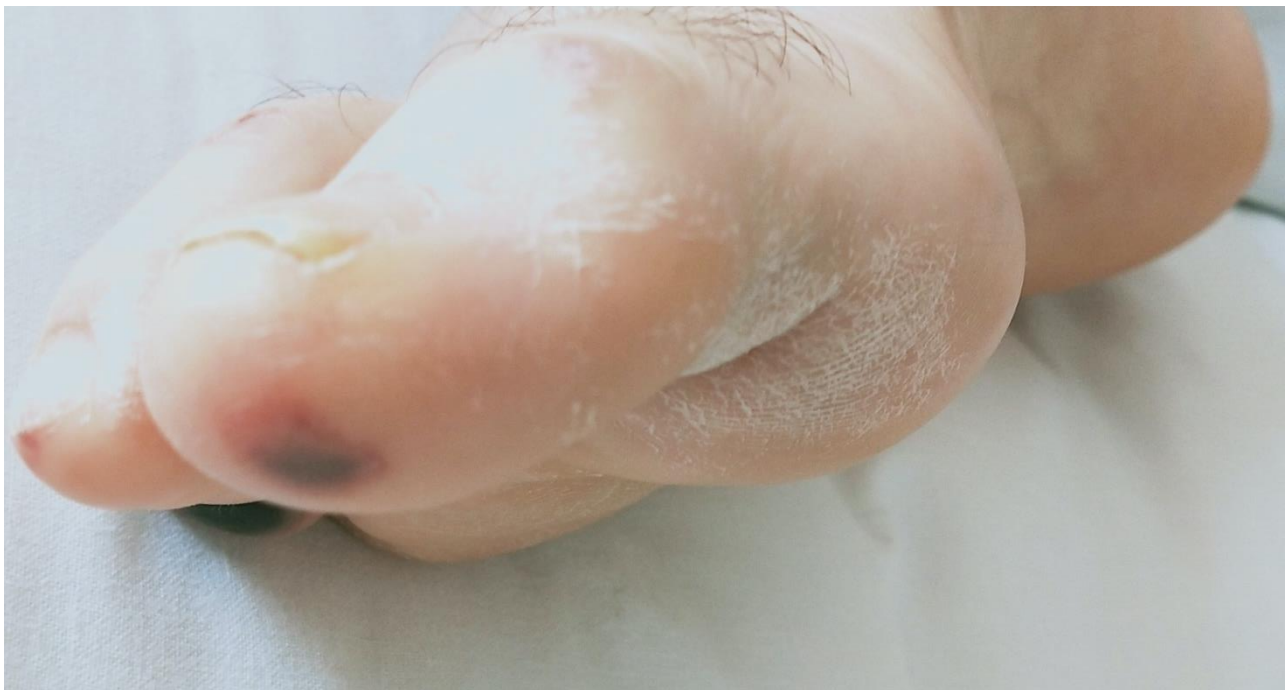

g. Any other use is forbidden.





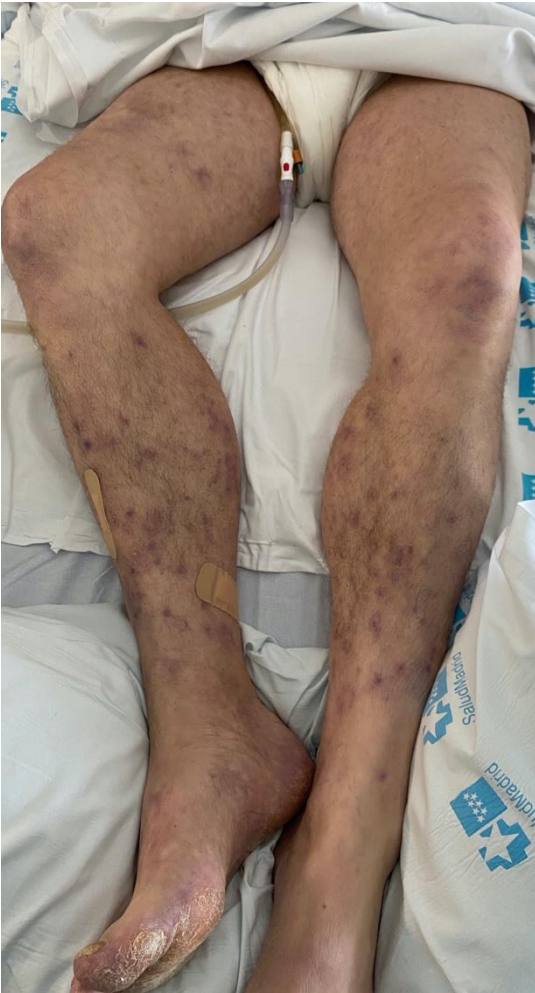

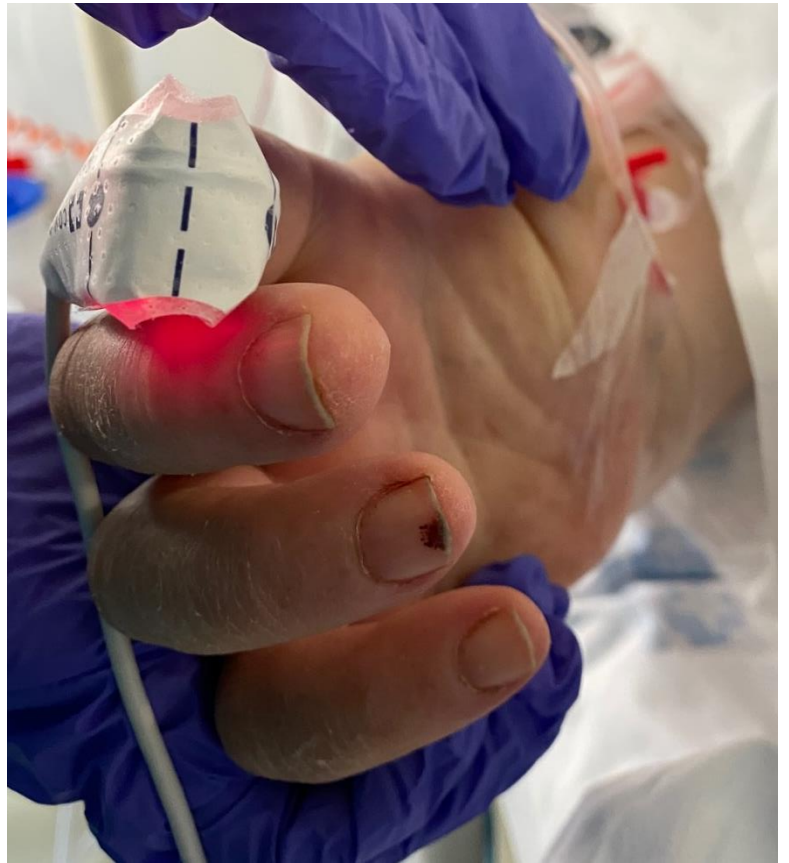

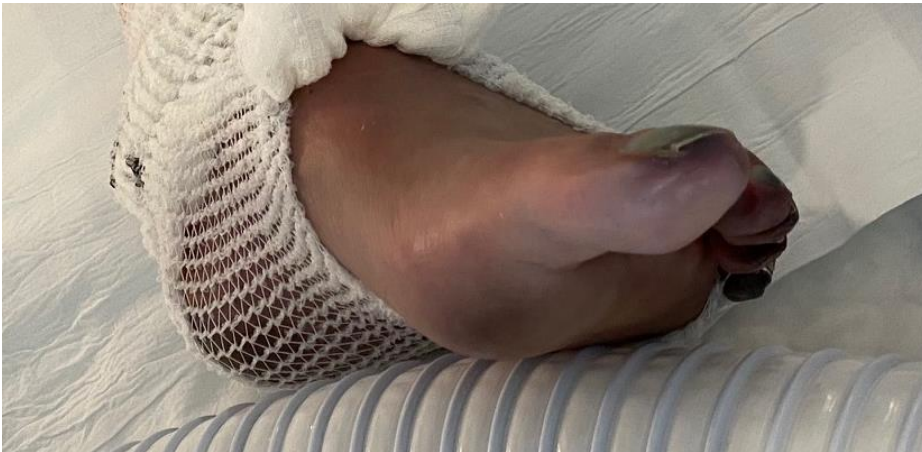

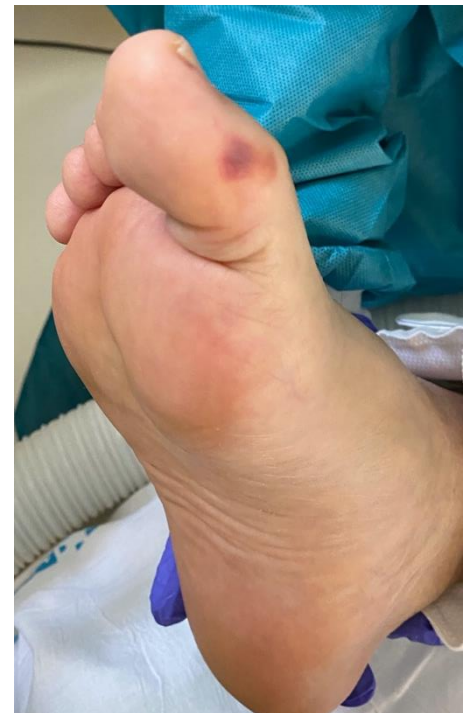

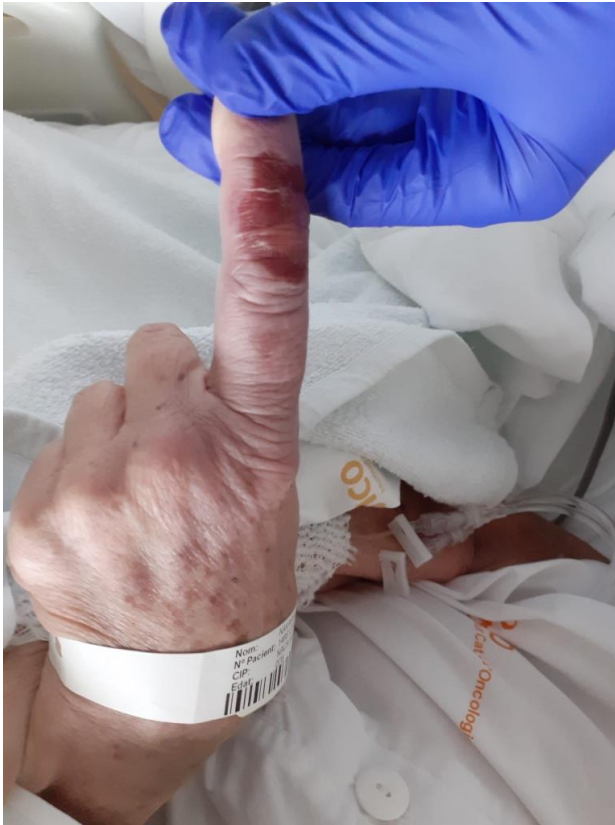

Livedoid or necrotic lesions - Suspected cases

